Supplementary Figure 1

Fetal fallopian tube (21 weeks)



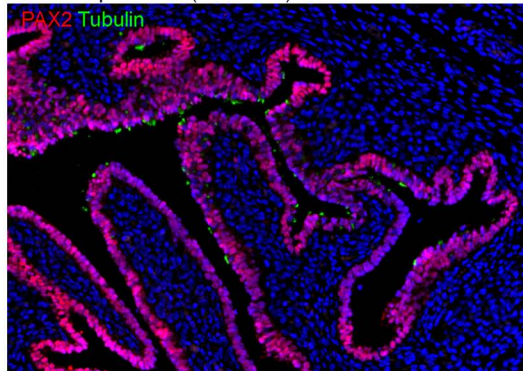

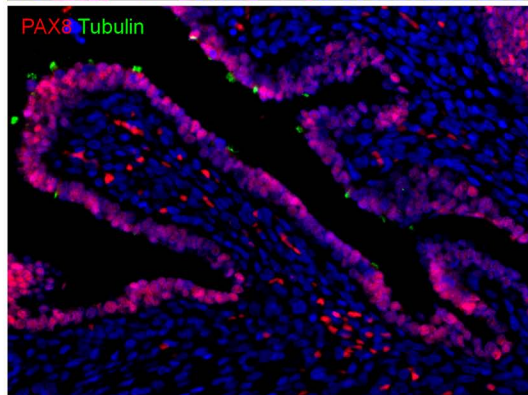

Adult fallopian tube



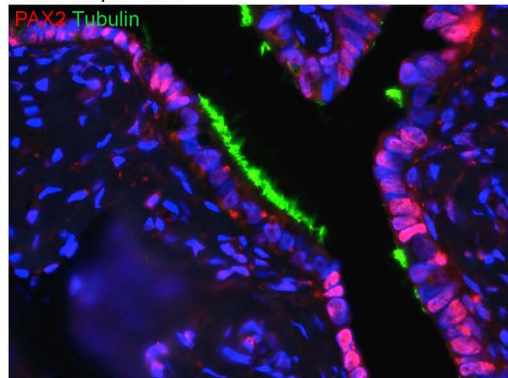

Supplementary Figure 2



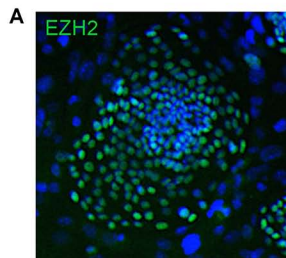

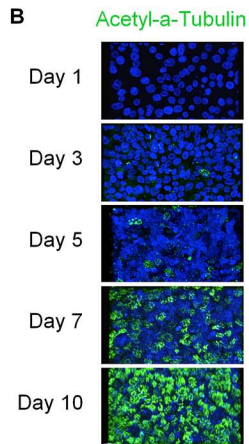

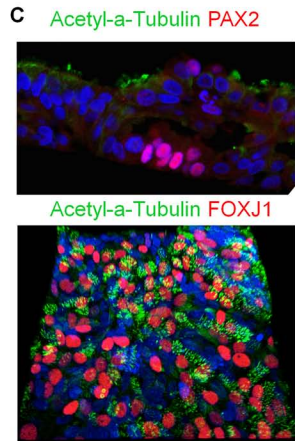

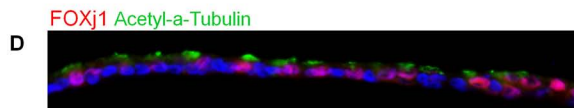

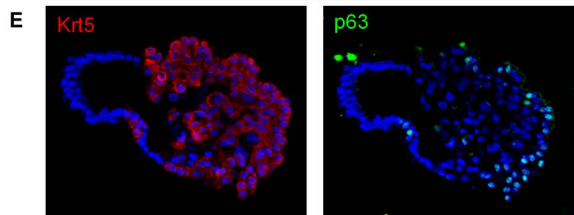

Supplementary Figure 3



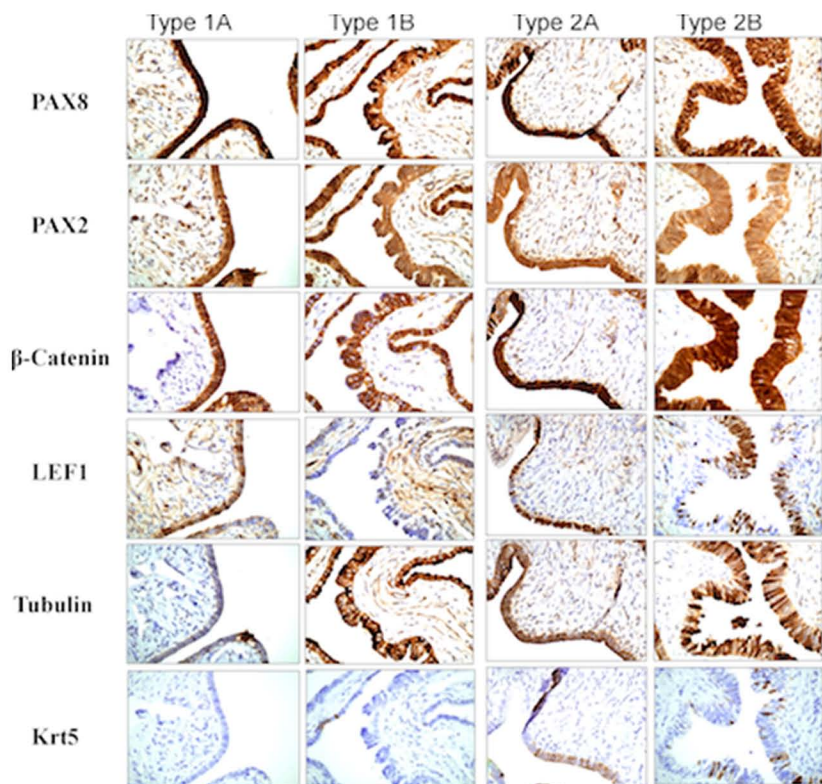

Supplementary figure 4



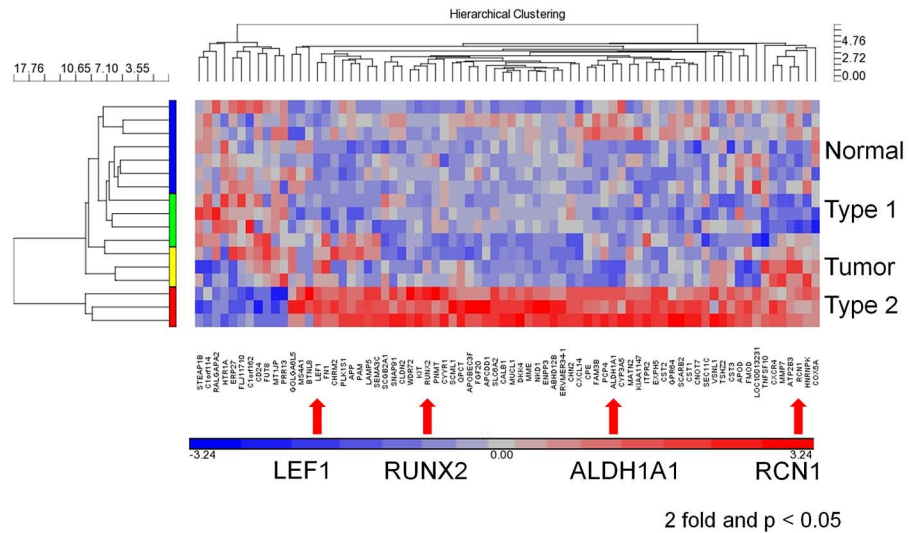

Supplementary Figure 5



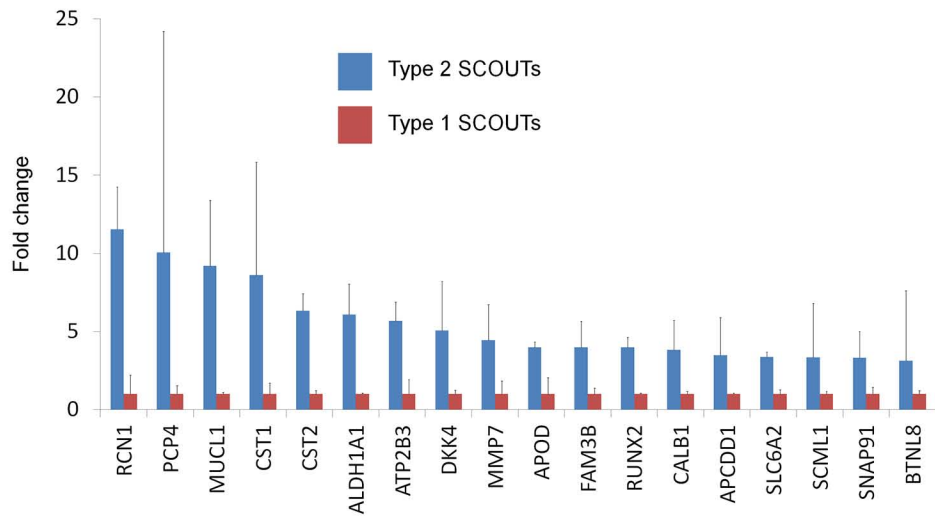

Supplementary figure 6

