ESM Fig. 2



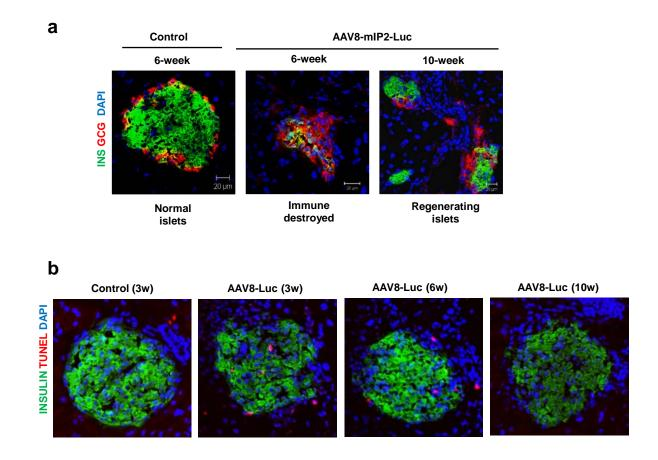

ESM Fig 2. Islet regeneration after immunological disruption.

a. Immunohistochemistry of pancreatic islet from control (left panel), immune destroyed (middle panel), and regenerating islets (right panel) **b.** TUNEL-staining for control islet and inflamed islets at 3-weeks, 6-weeks, & 10-weeks post AAV8-mIP2-Luc vector delivery.