Supplementary figure 2 Immunohistochemical staining pattern of low-mannose in colorectal cancer



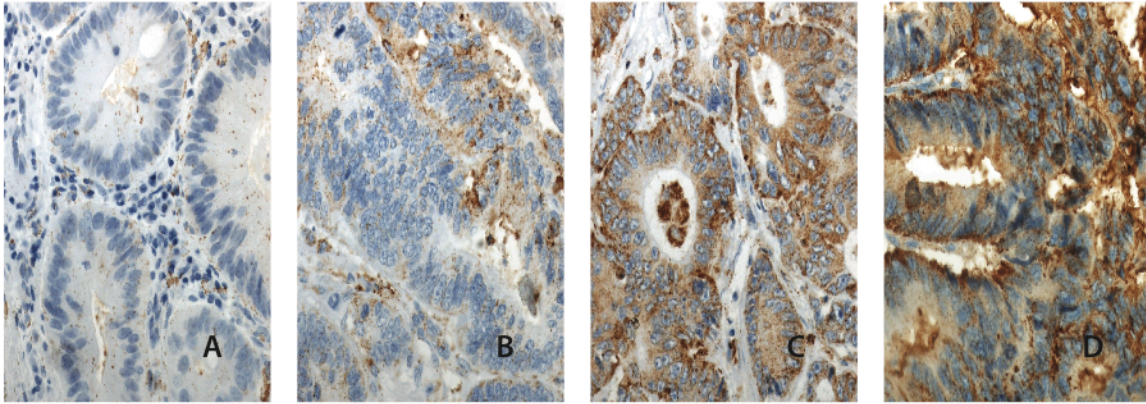

Representative images of lowmannose expression in colorectal cancer. (A) low-mannose negative, (B) weak cytoplasmic positivity, (C) moderate cytoplasmic positivity, and (D) strong cytoplasmic positivity. Original magnification x 40.

**Supplementary Figure 2**