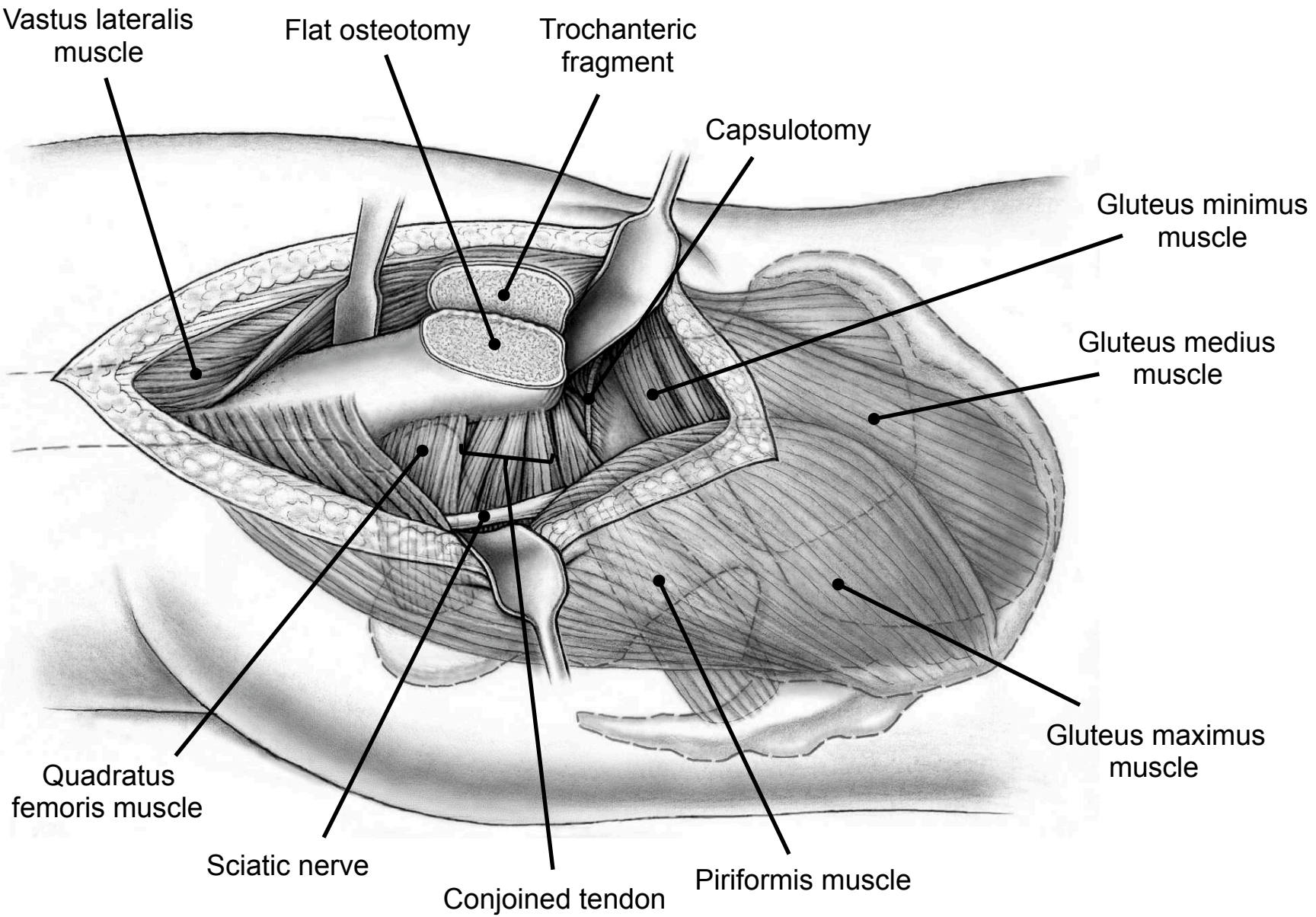
Vastus lateralis muscle
Flat osteotomy
Trochanteric fragment
Capsulotomy
Gluteus minimus muscle
Gluteus medius muscle
Gluteus maximus muscle
Quadratus femoris muscle
Sciatic nerve
Conjoined tendon
Piriformis muscle