a.1



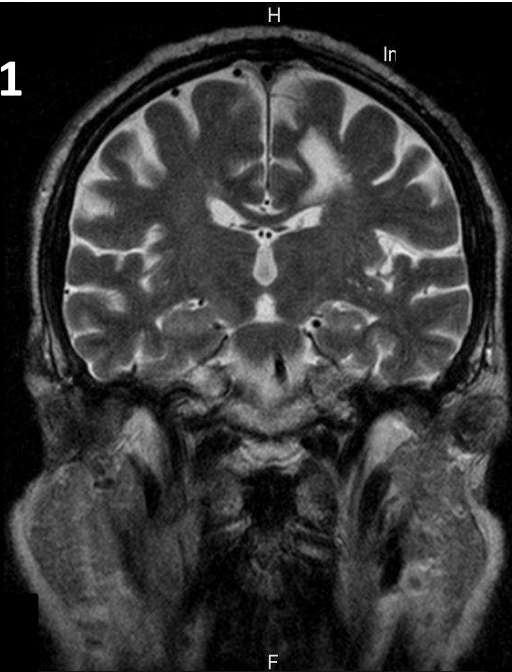

a.2



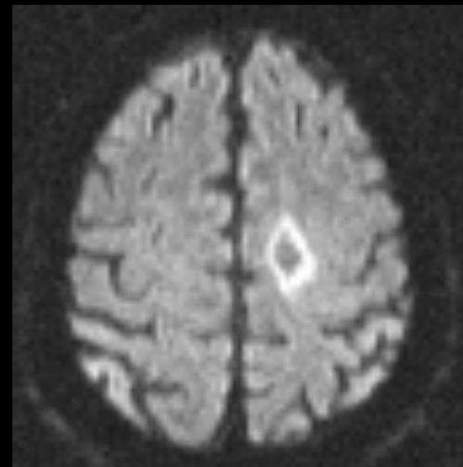

a.3



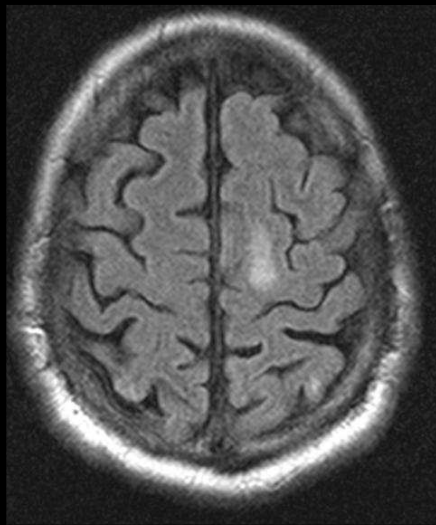

a.4



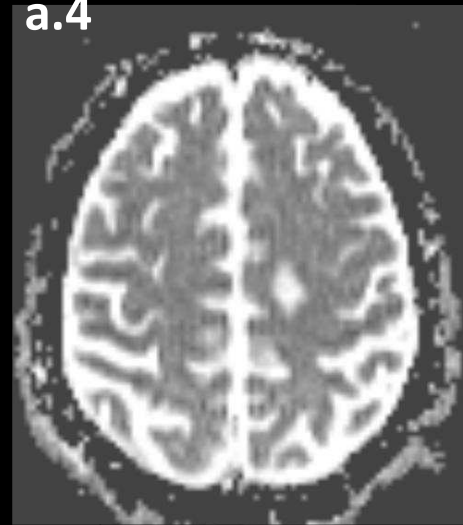

Figure e-1: MRI scan of the brain (July/2013).

Figure e-1 a.1: T2 coronar MRI.

Figure e-1 a.2: B1000 MRI scan.

Figure e-1 a.3: FLAIR MRI scan.

Figure e-1 a.4: ADC MRI scan.

b.1



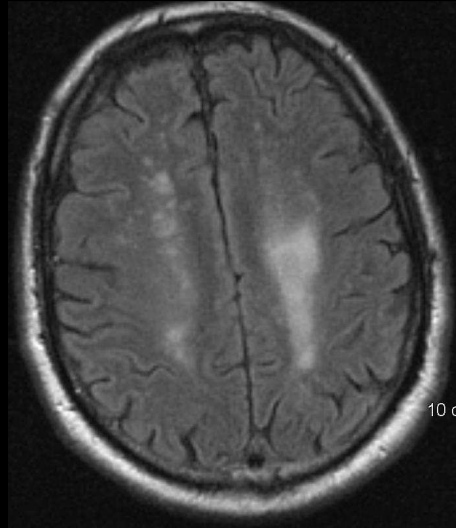

b.2

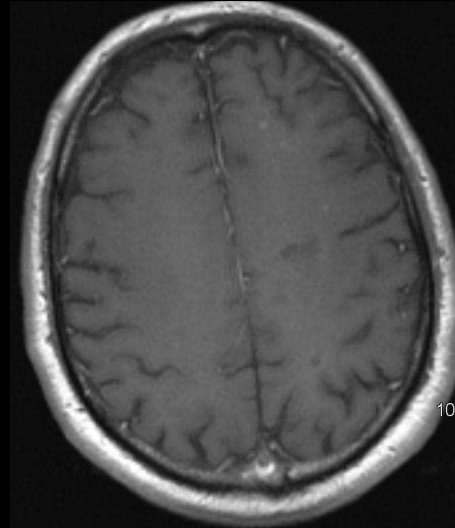

Figure e-1 b: Follow-up MRI scan during IRIS (10/2013).

Figure e-1 b.1: FLAIR.

Figure e-1 b.2: T1 post gadolinium.

c.1

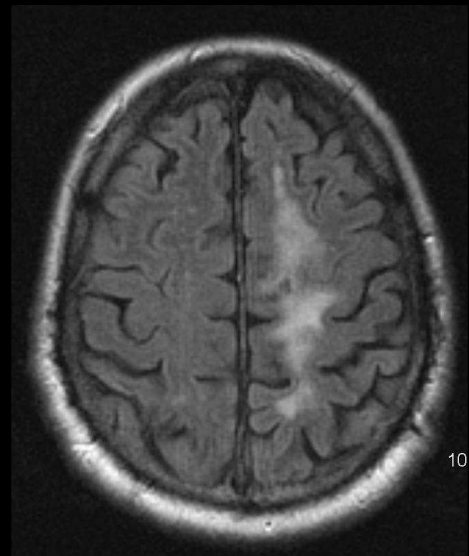

Figure e-1 c: Last follow-up MRI scan (2/2014).
Figure e-1 c.1: FLAIR.