

dorsal A

ventral A

right A

left A

merge



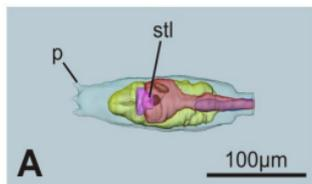

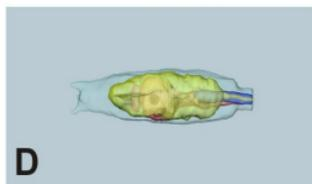

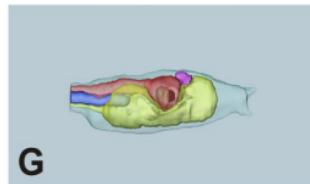

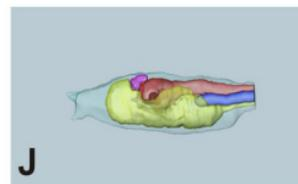

pharynx and
stomodeum



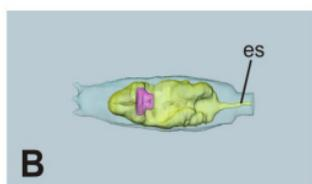

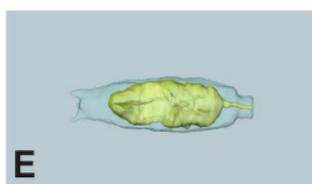

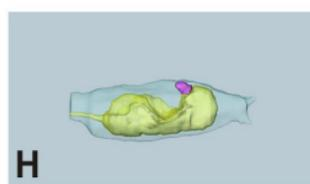

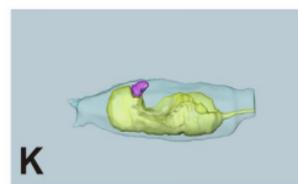

nervous system
and notochord

