Right superior frontal gyrus



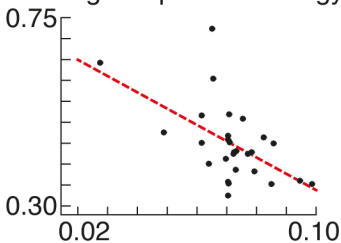

Right cingulate cortex (posterior)



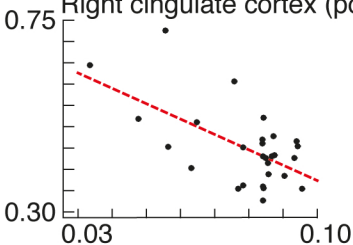

Right cingulate cortex (anterior)



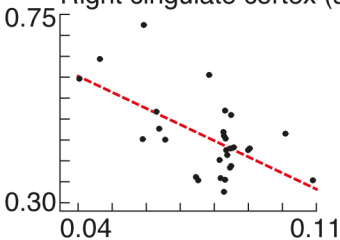

Left peri-callosal region

