Video 1 – INSERT VIDEO GRAPHIC 1. See supplemental digital content 1, which displays the lateral arm flap for reconstruction of a dorsal soft-tissue defect of the hand.

This video is available in the "Related Videos" section of the Full-Text article on

PRSJournal.com or available at INSERT LINK HERE.



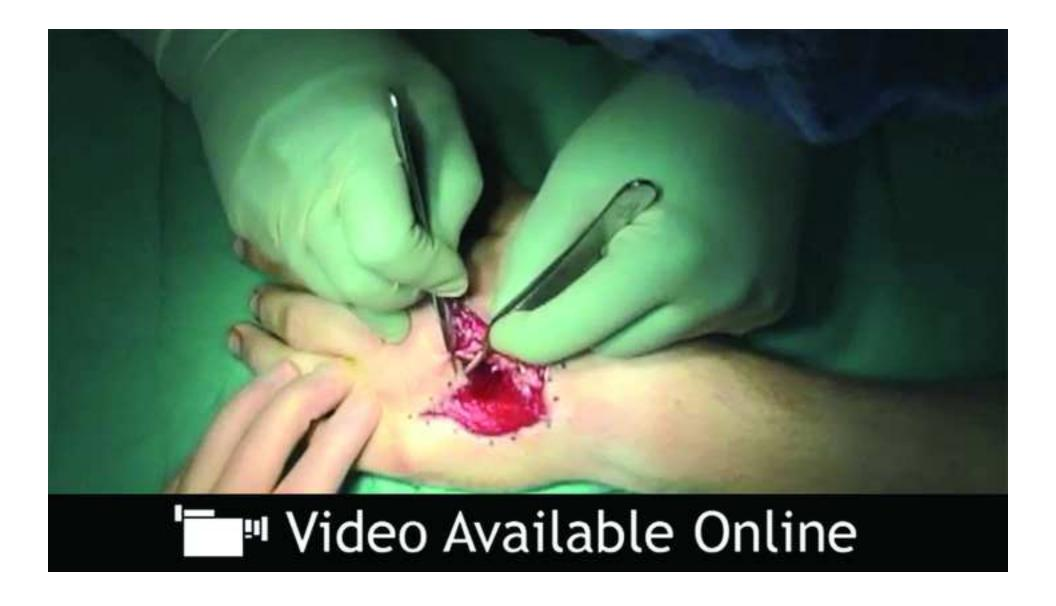

Video

Click here to download Video: Video1.mp4