# Mean Hippocampus



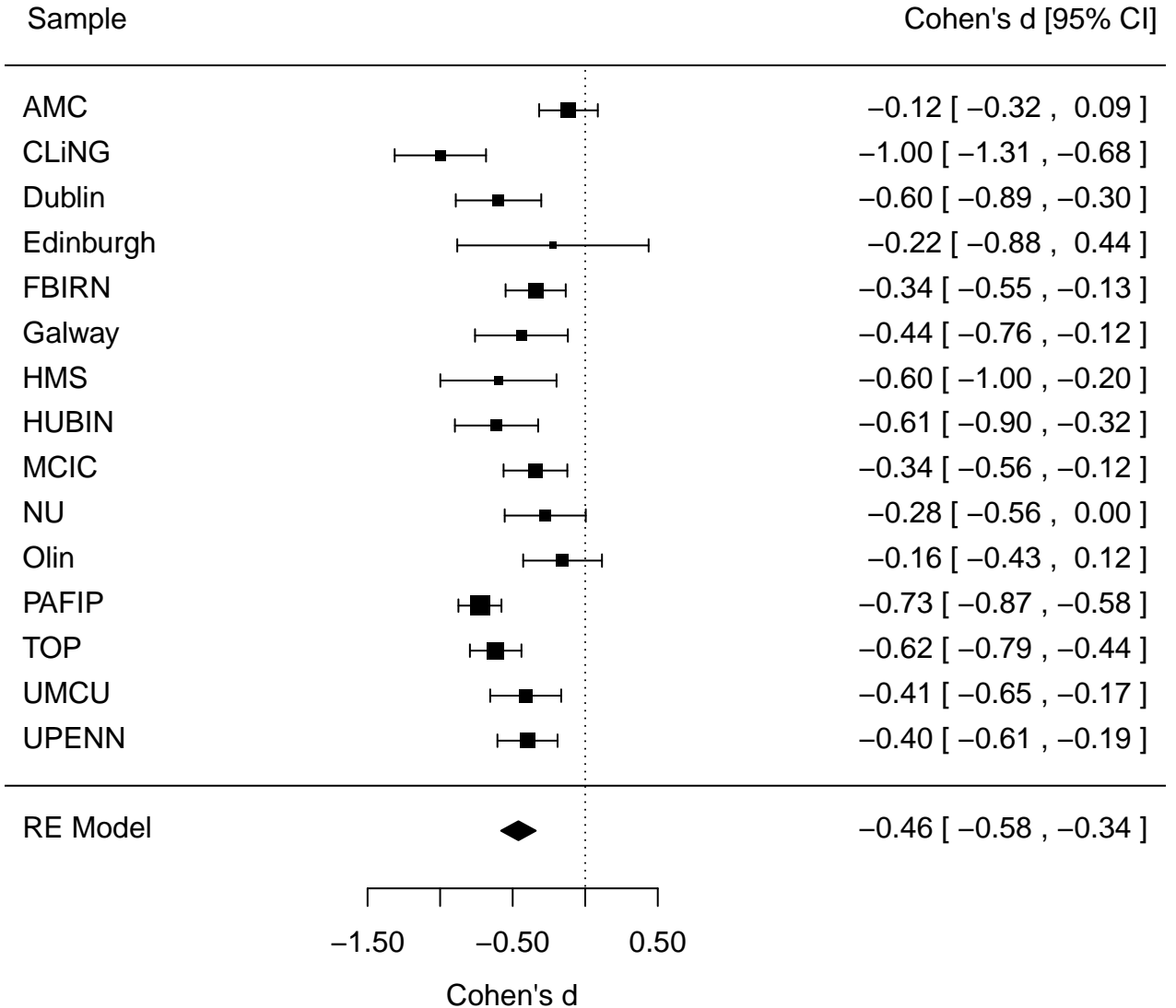

# Left Hippocampus



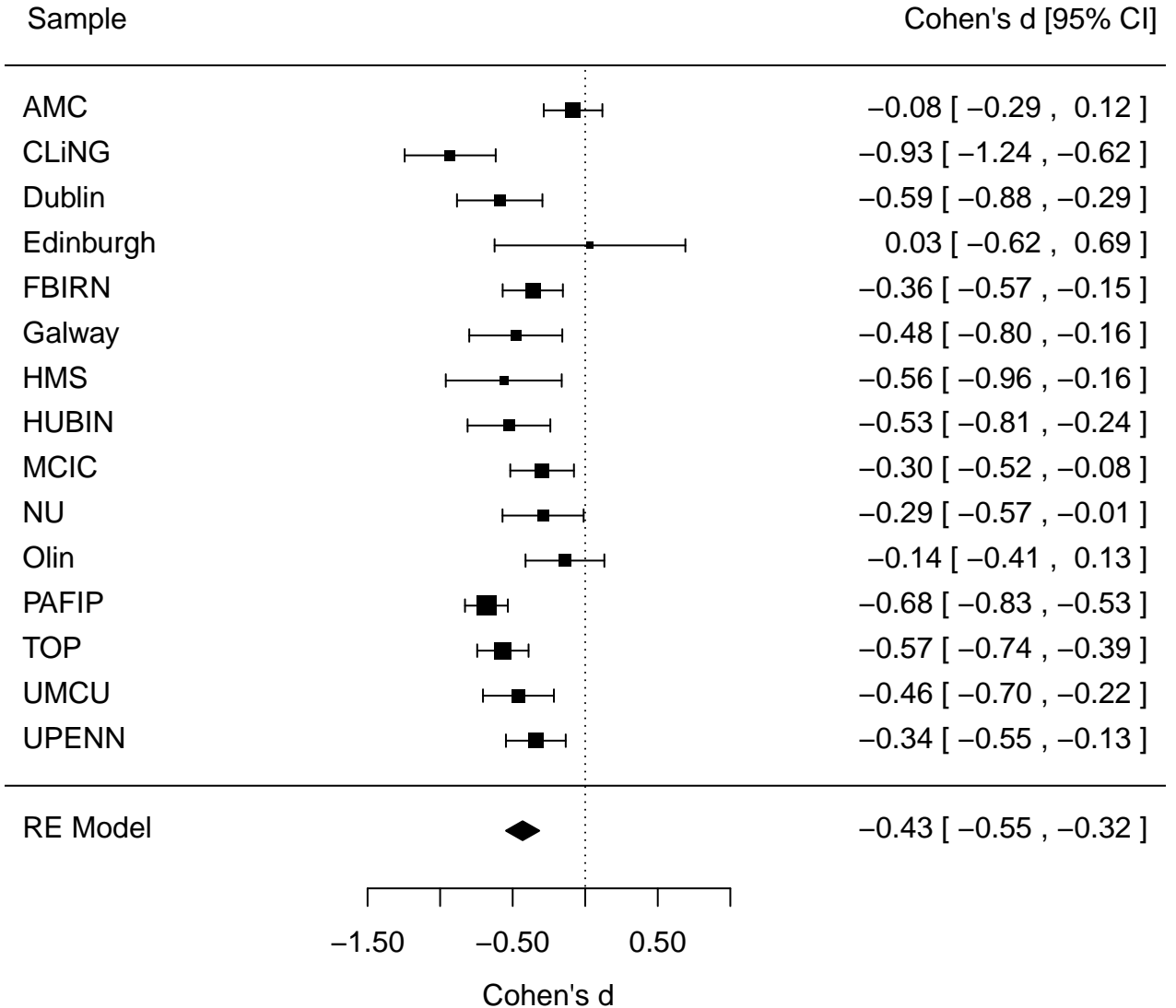

# Right Hippocampus



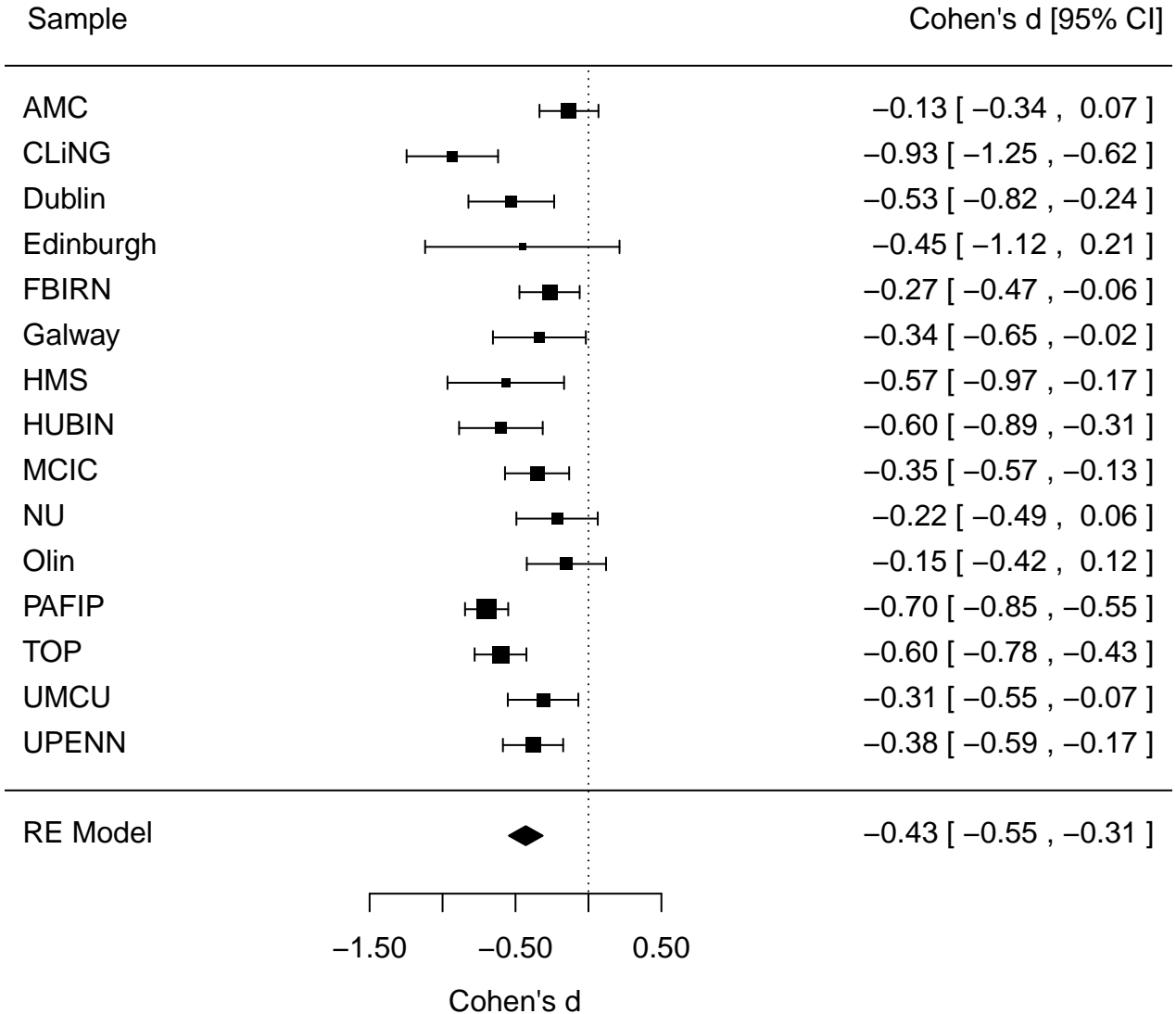

# Mean Amygdala



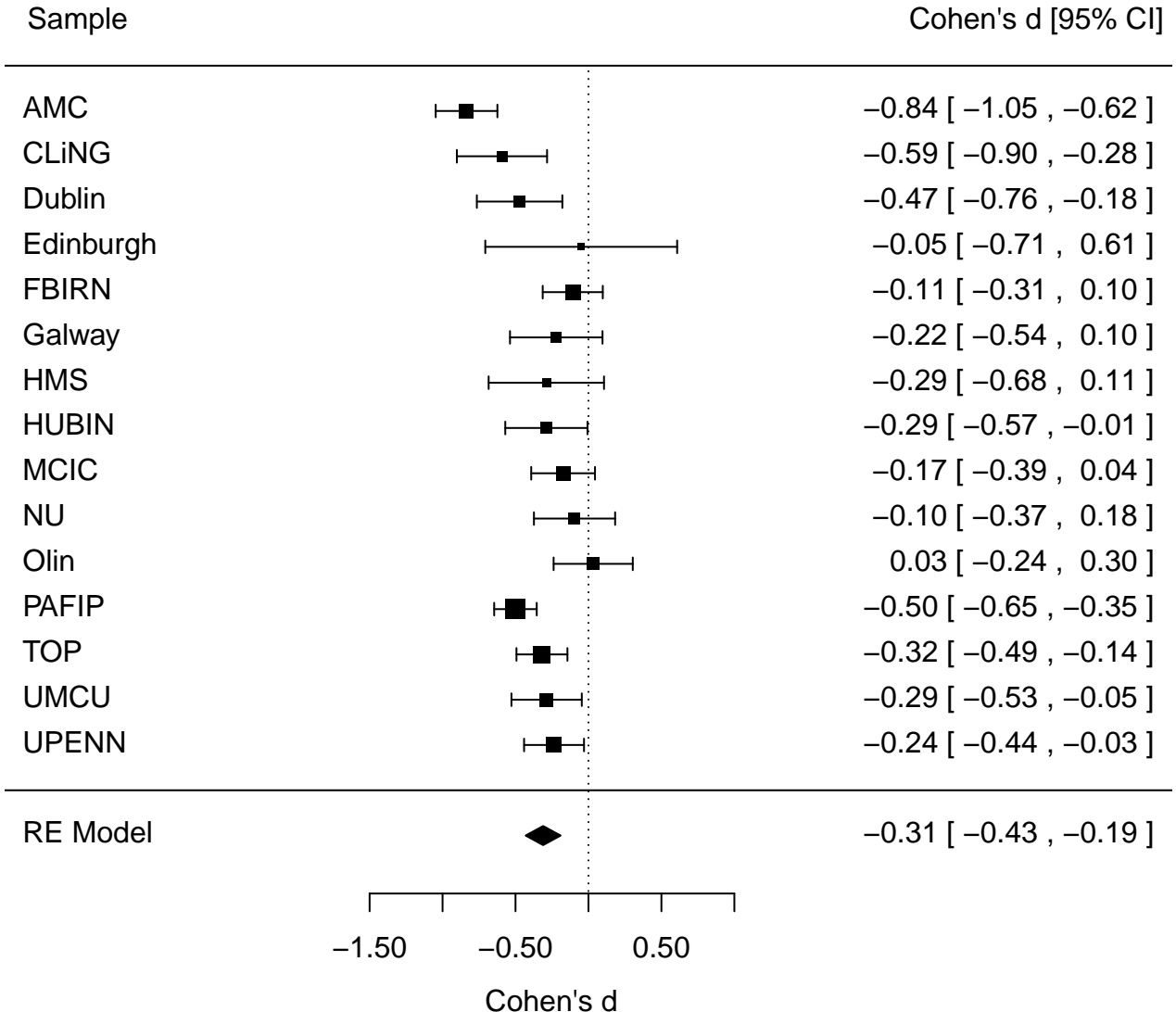

# Left Amygdala



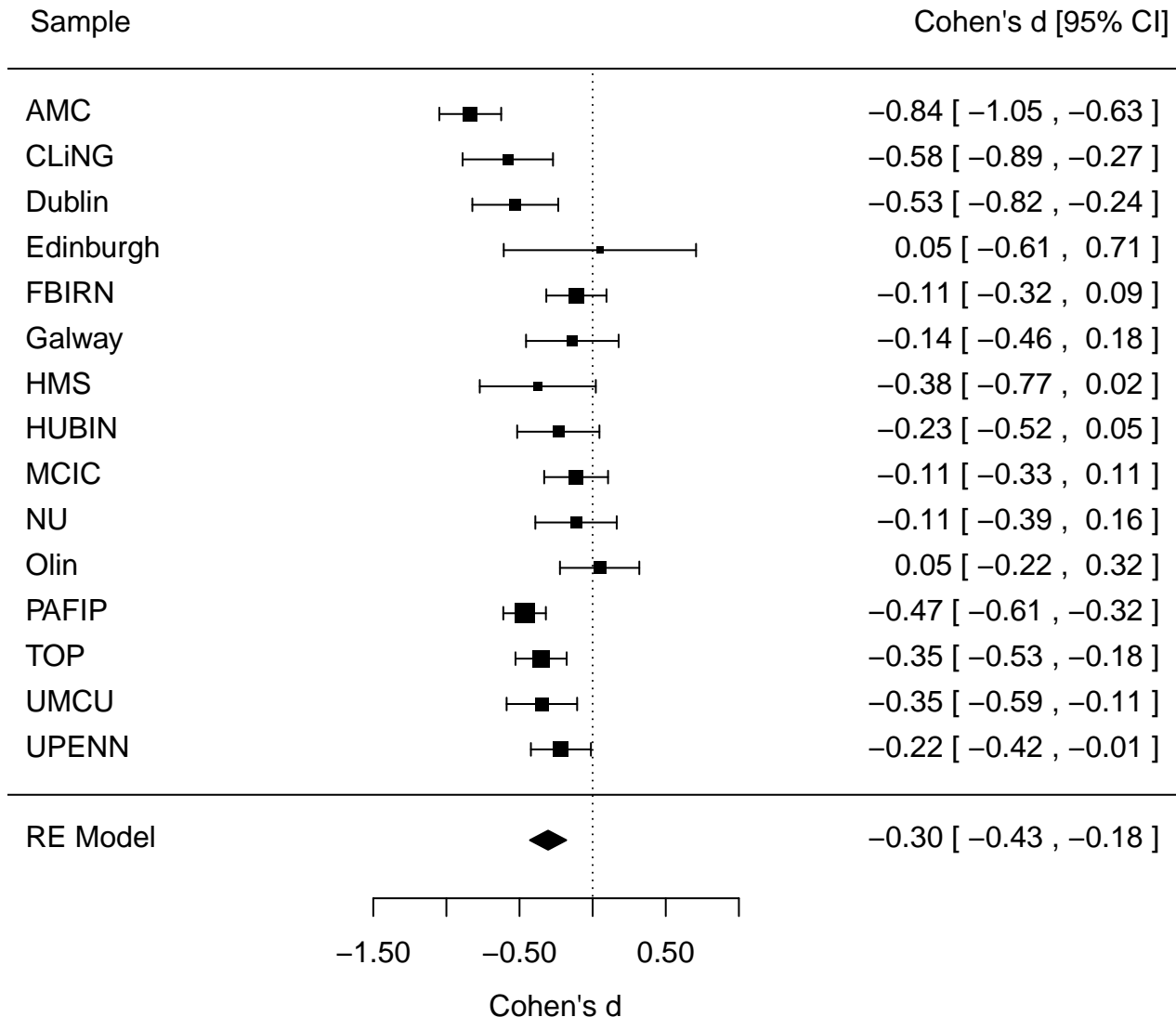

# Right Amygdala



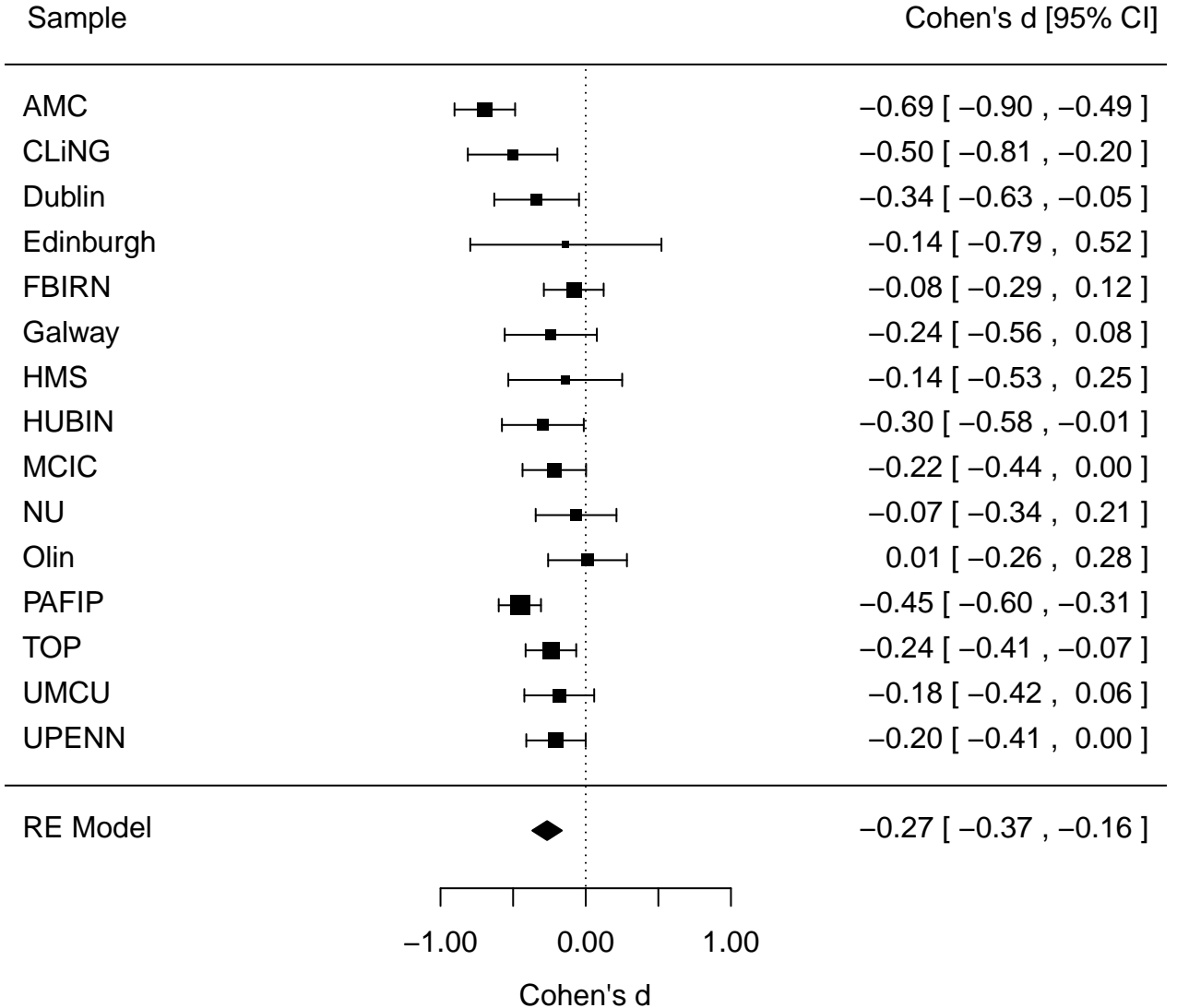

# Mean Thalamus

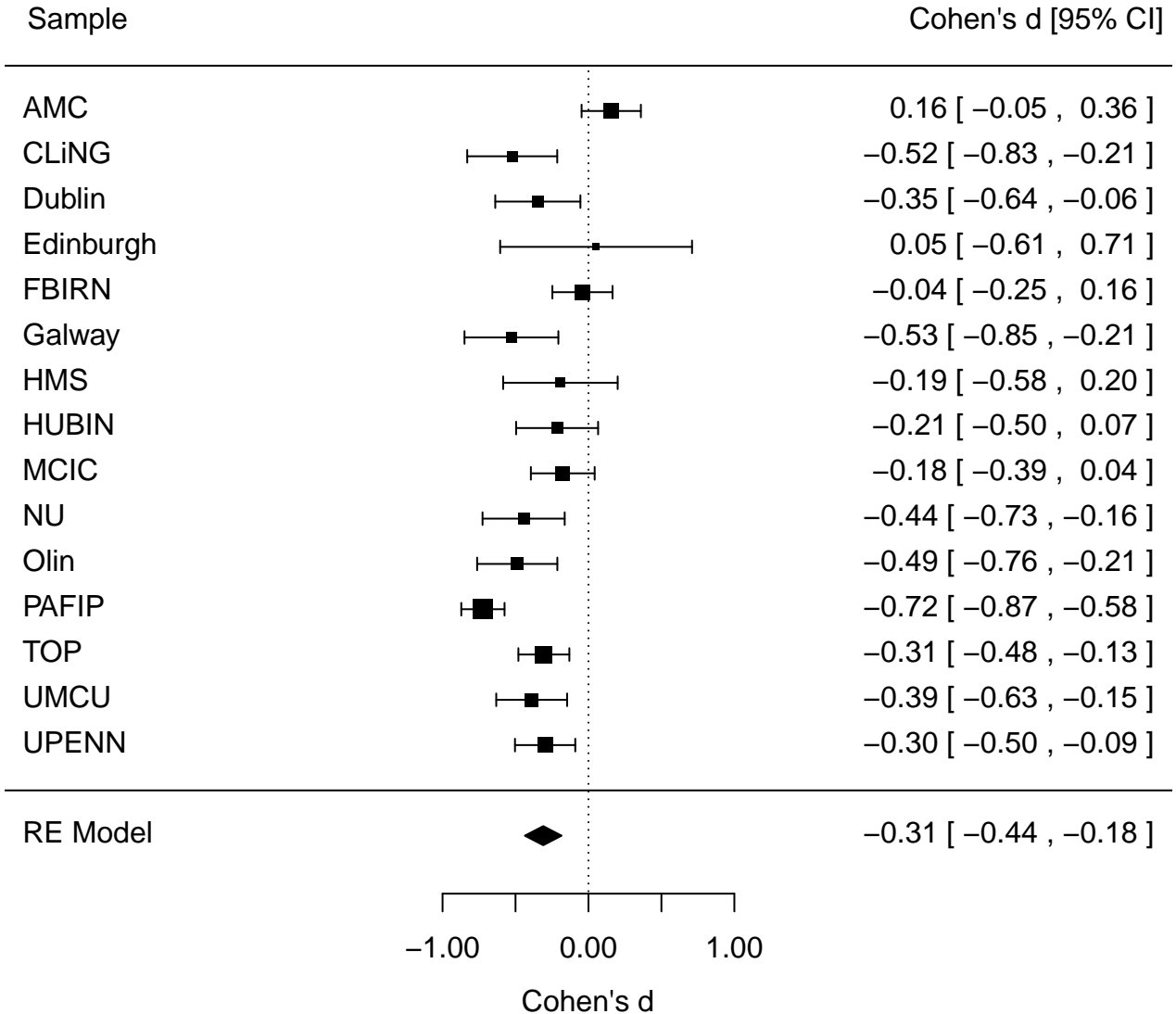

# Left Thalamus

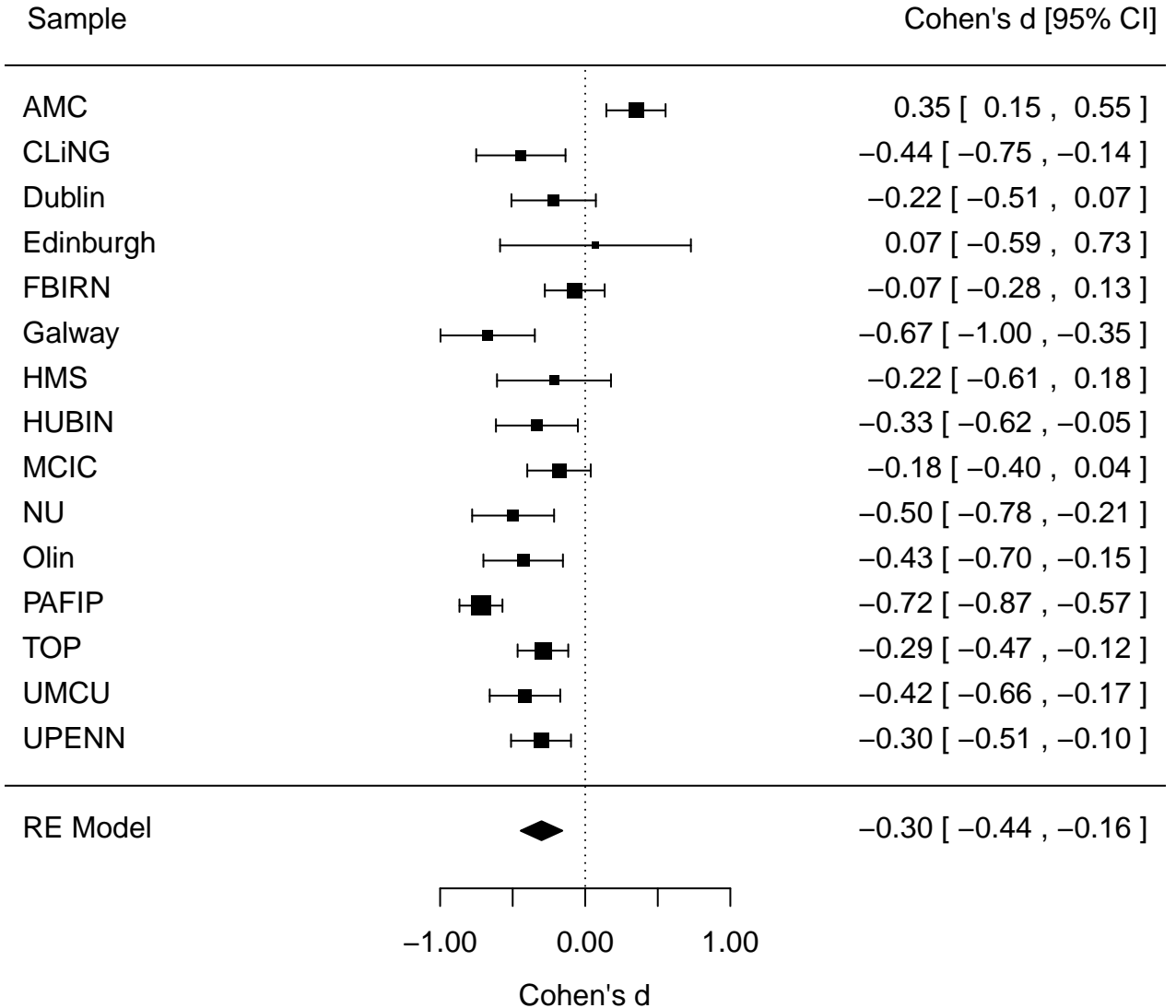

# Right Thalamus



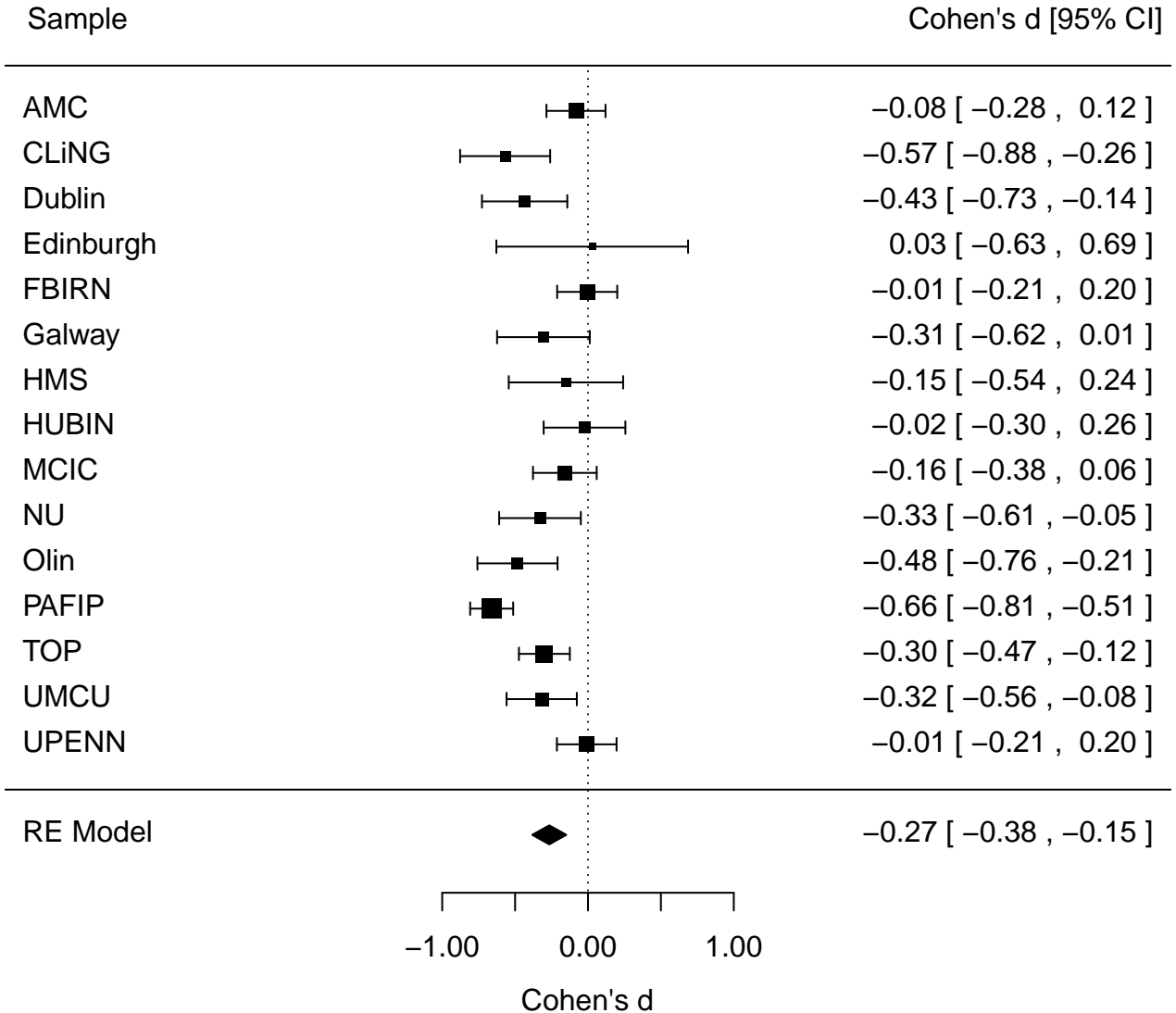

# Mean Accumbens



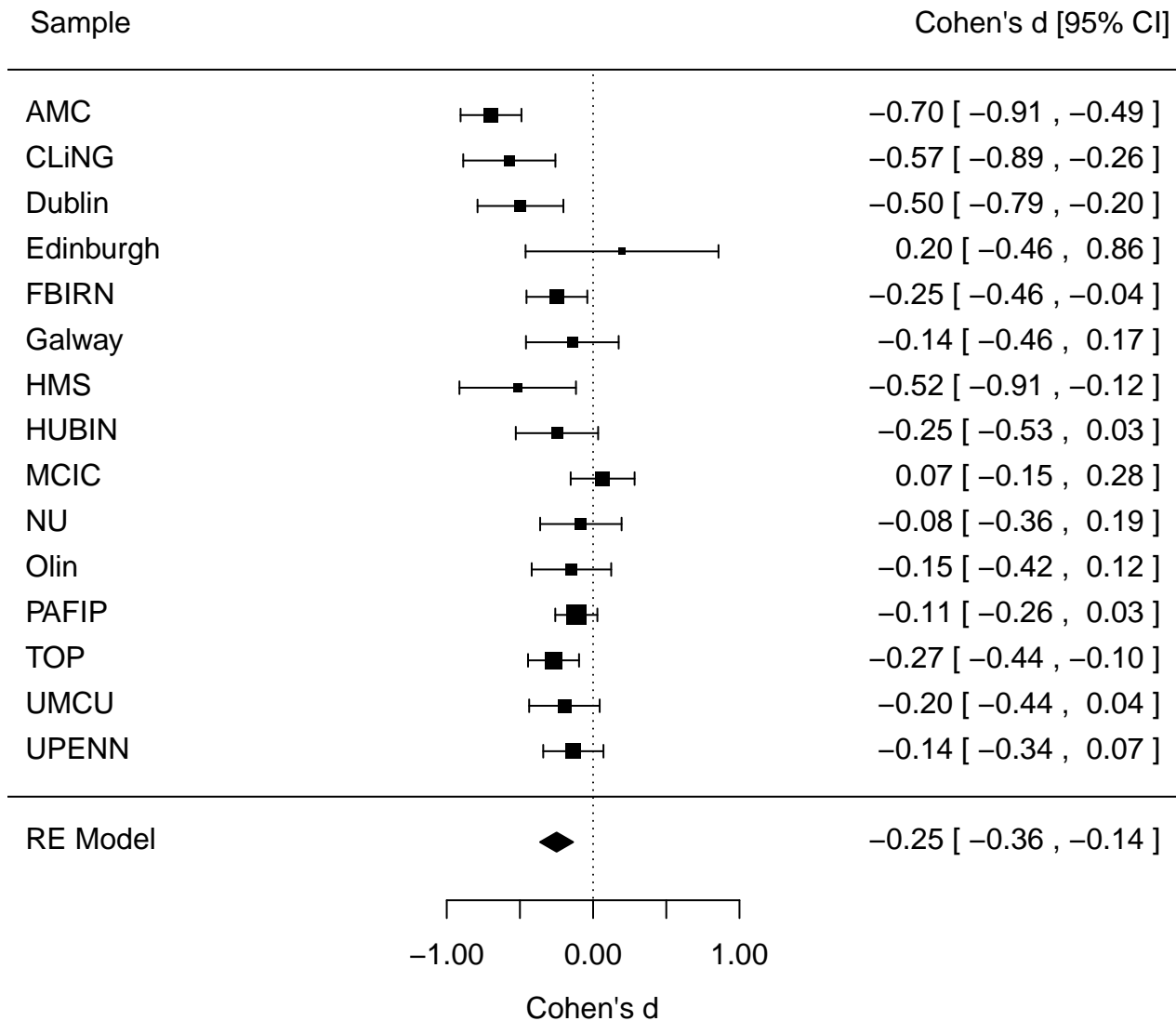

# Left Accumbens



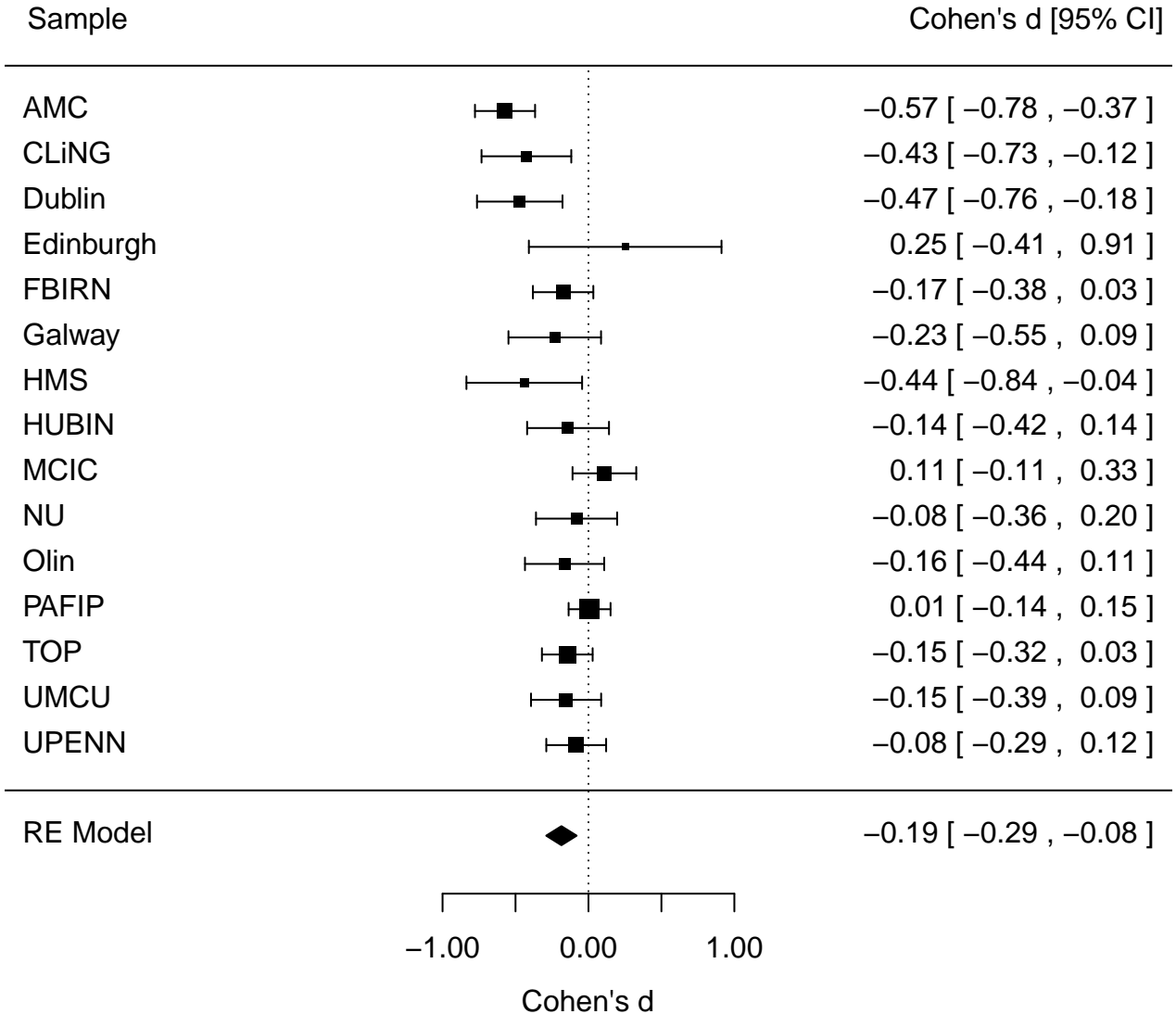

## Right Accumbens



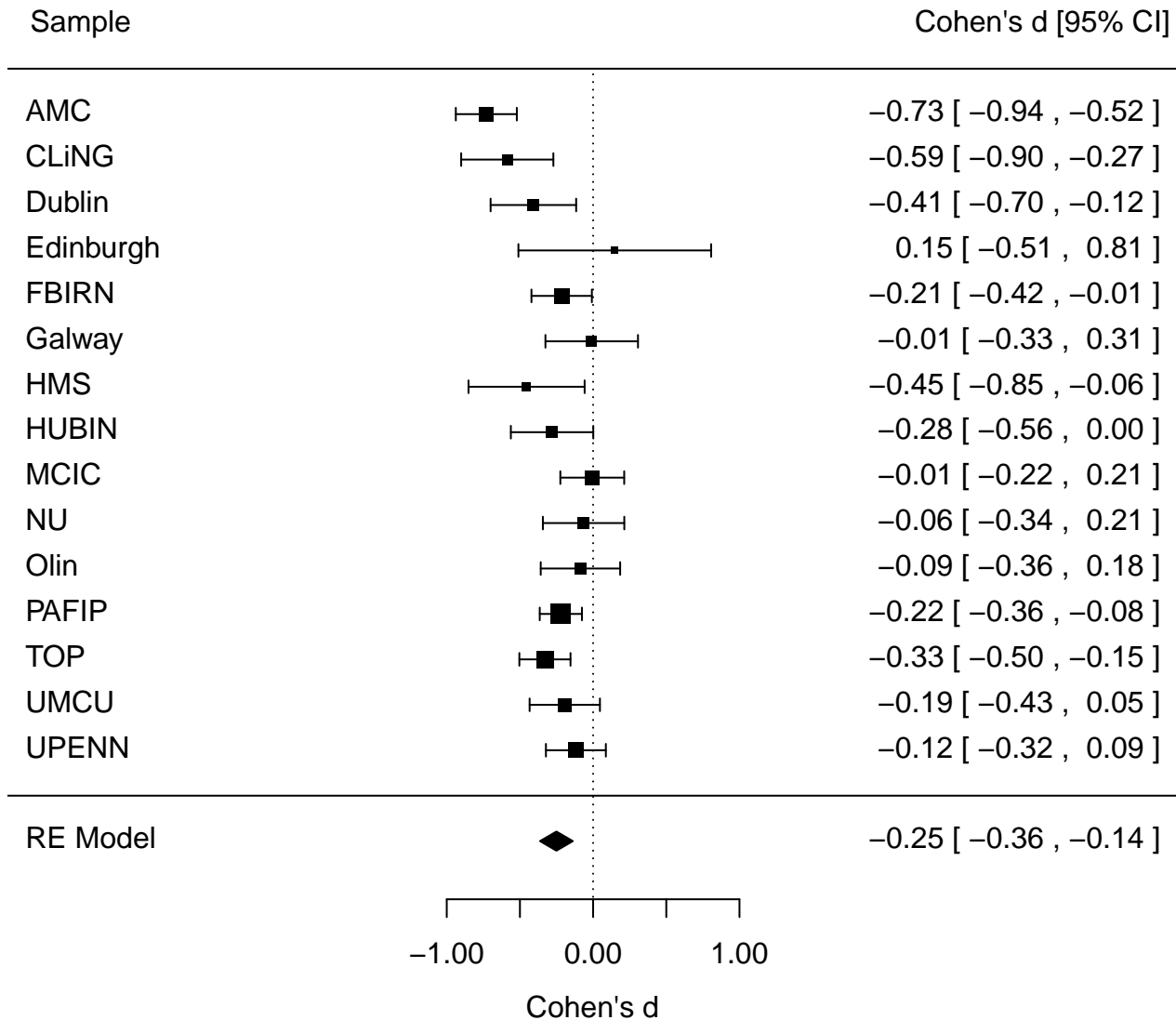

# Intracranial Volume



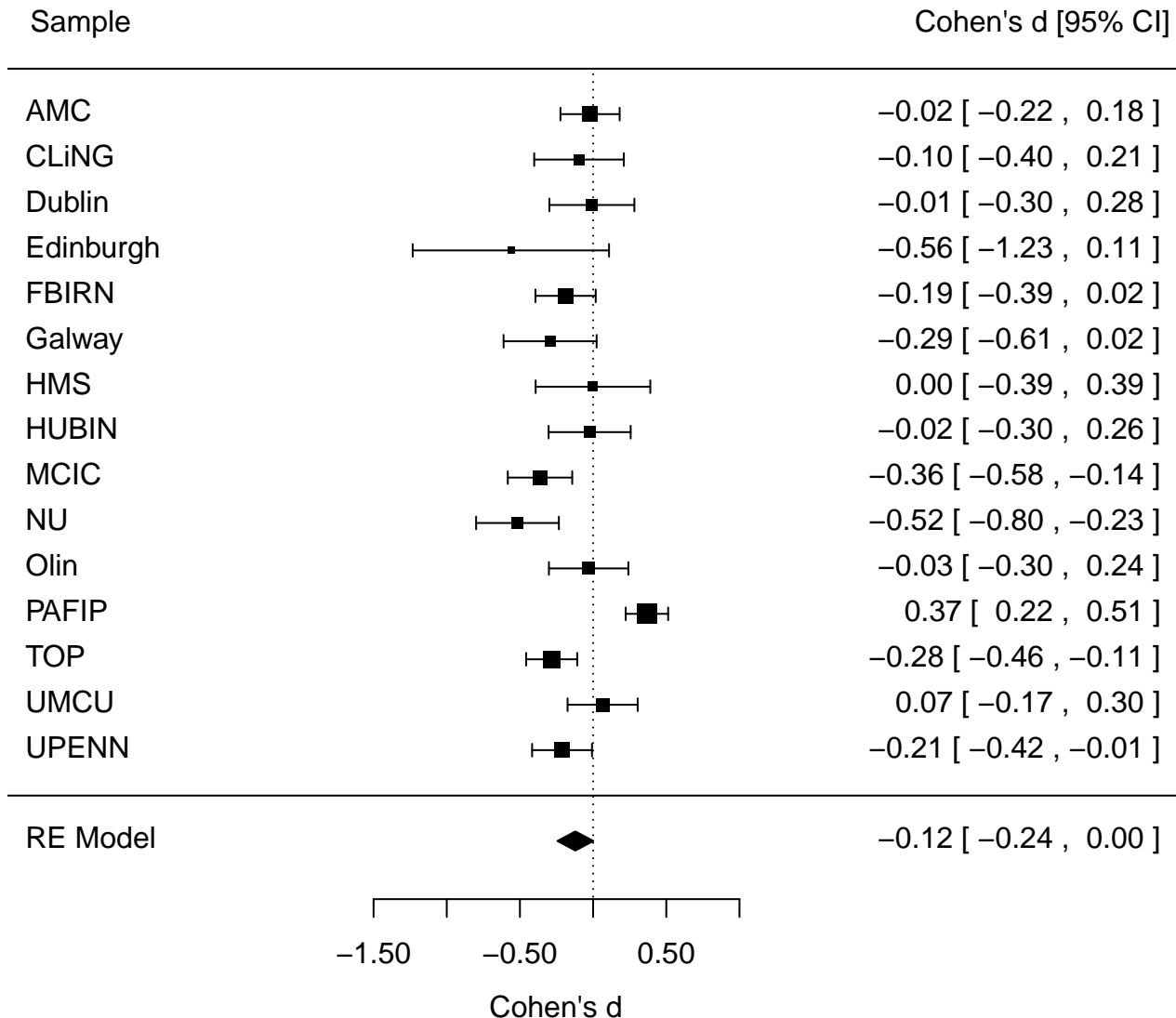

# Mean Caudate



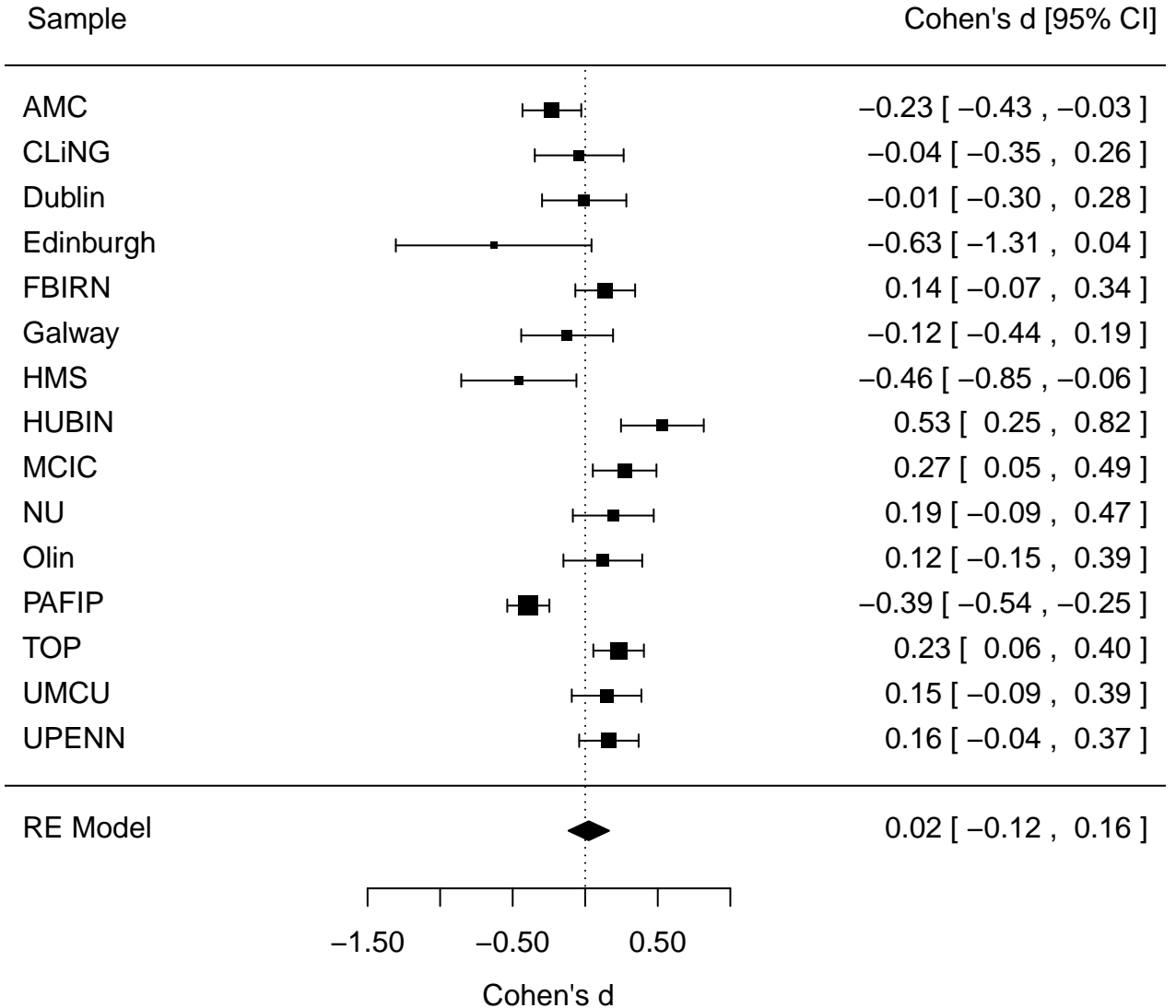

# Left Caudate

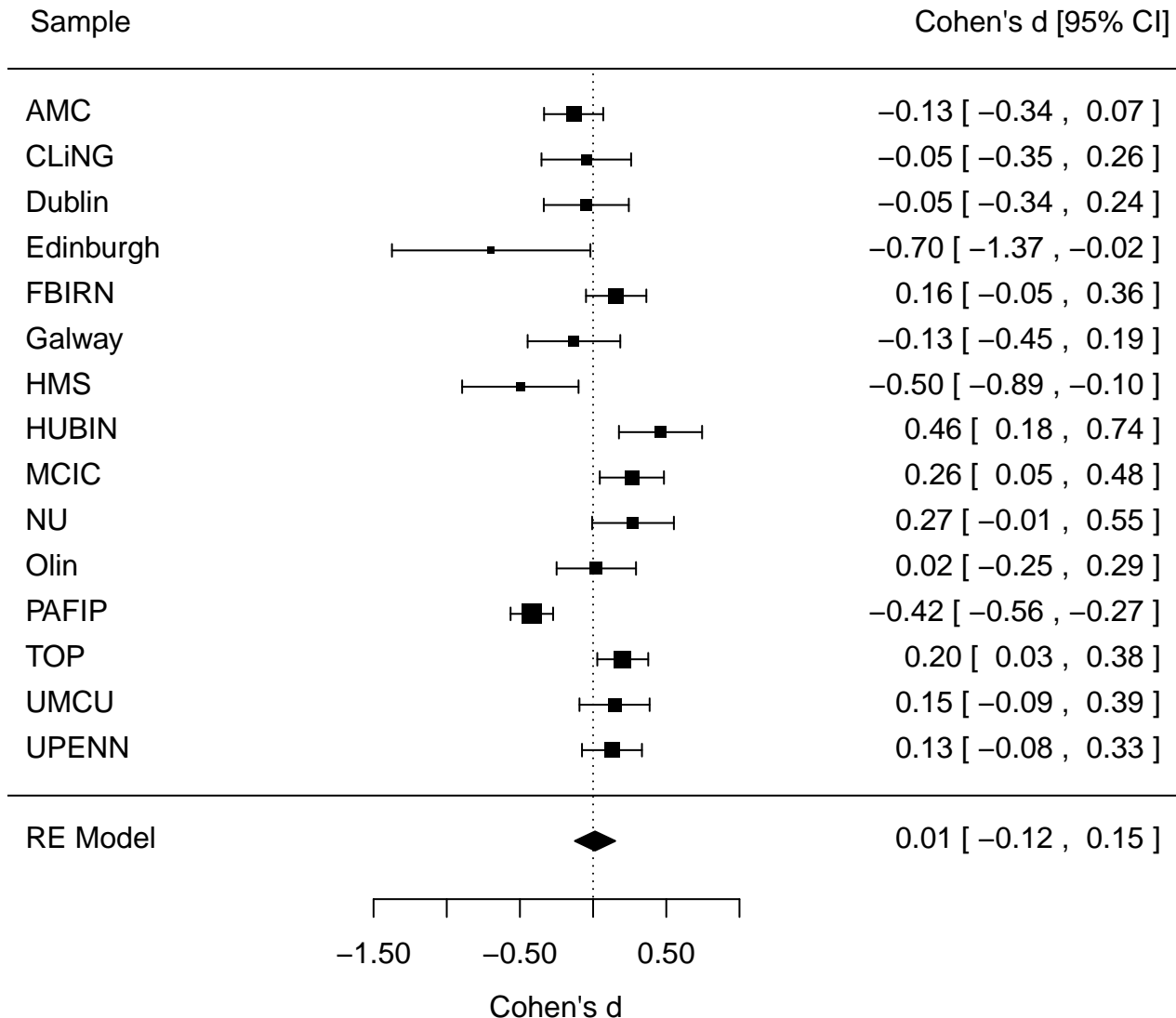

# Right Caudate

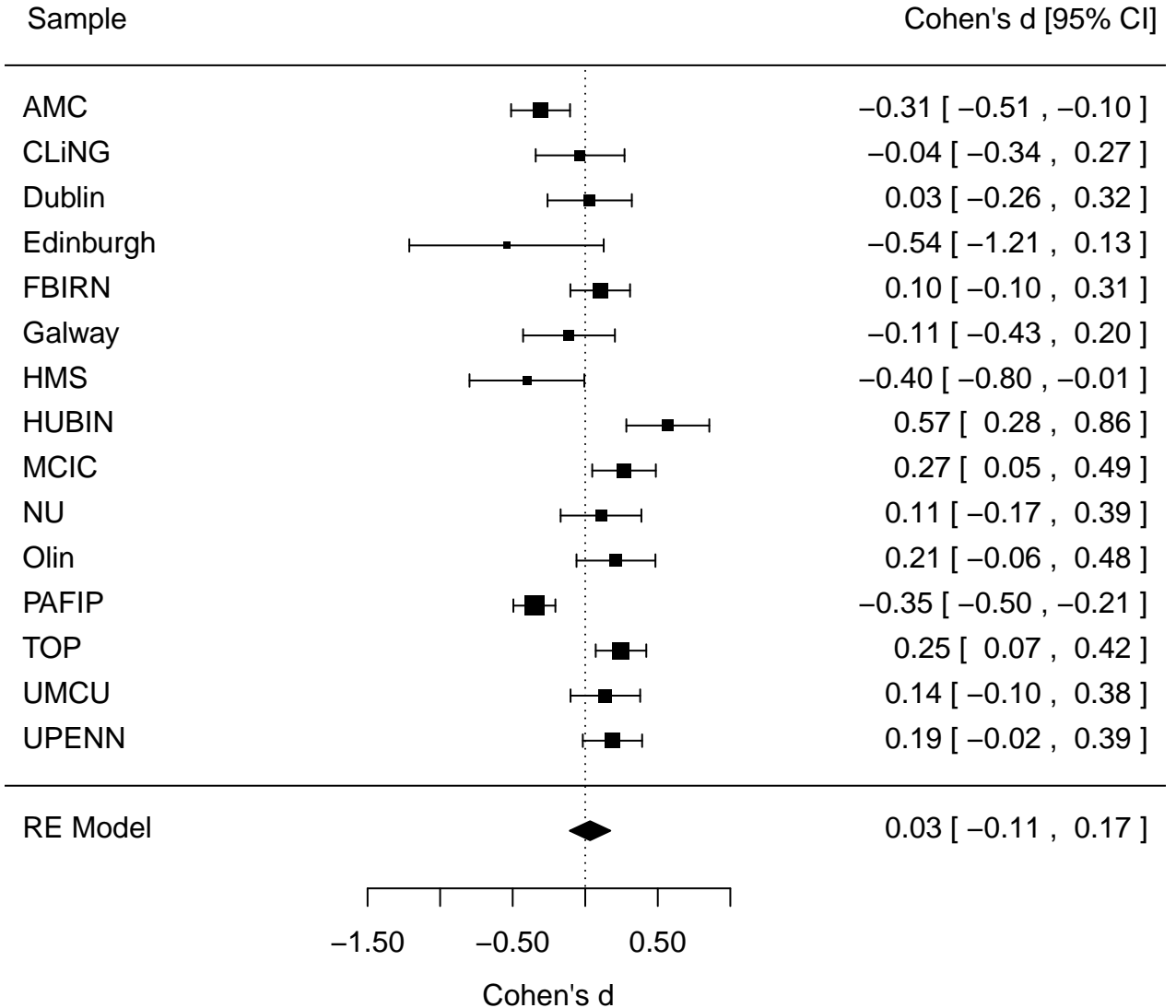

# Mean Putamen



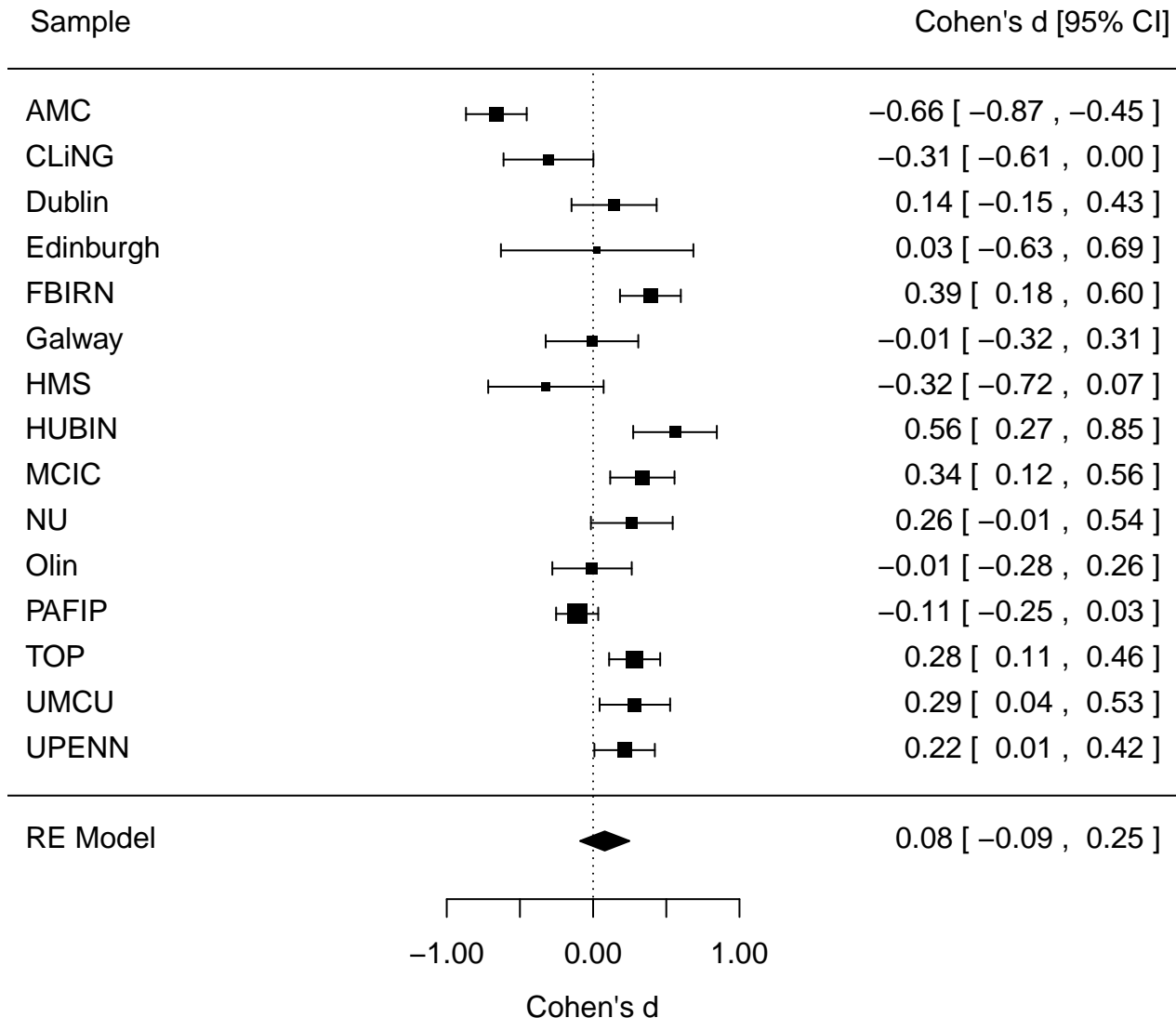

# Left Putamen



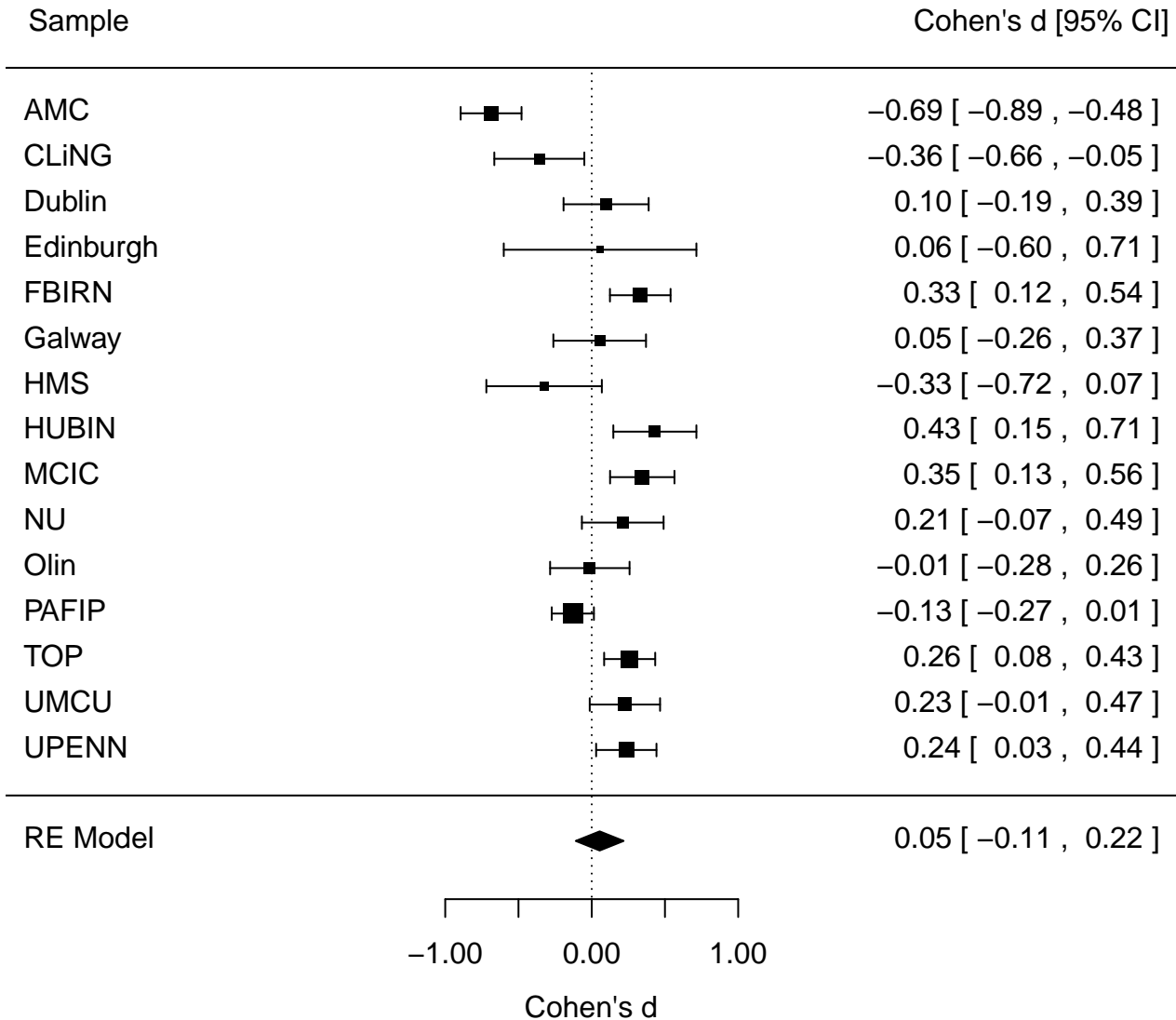

# Right Putamen



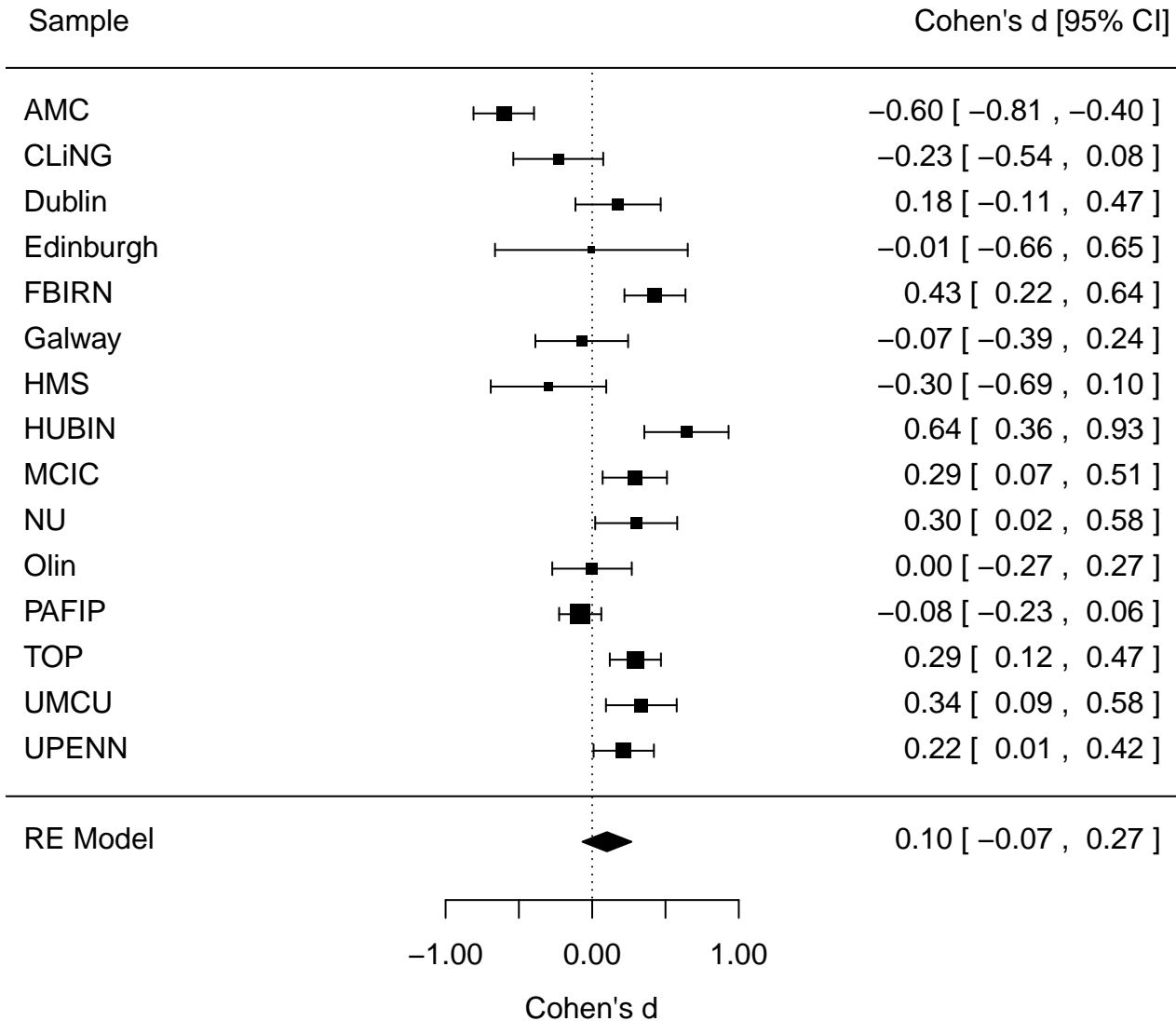

# Mean Palidum



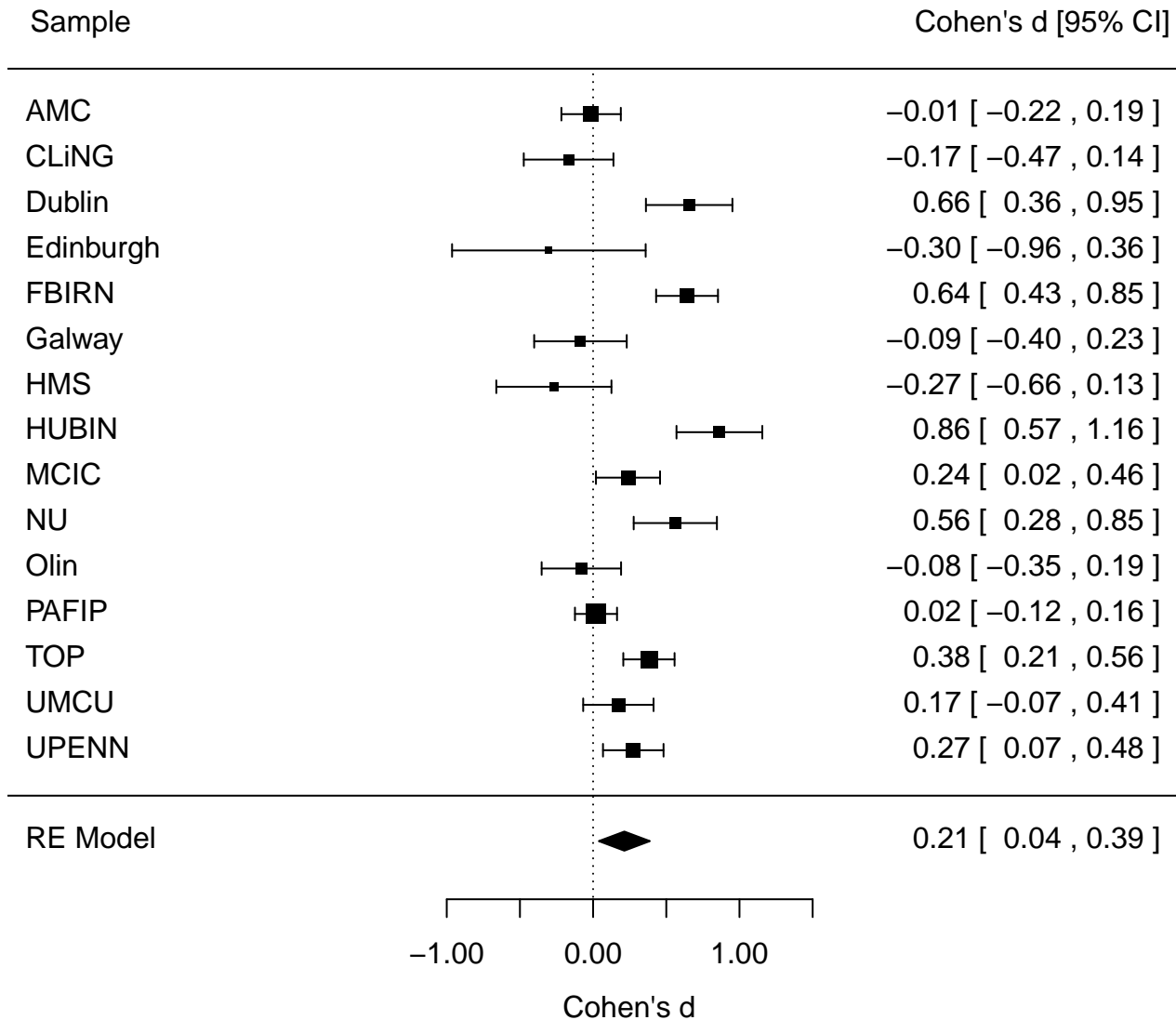

# Left Pallidum



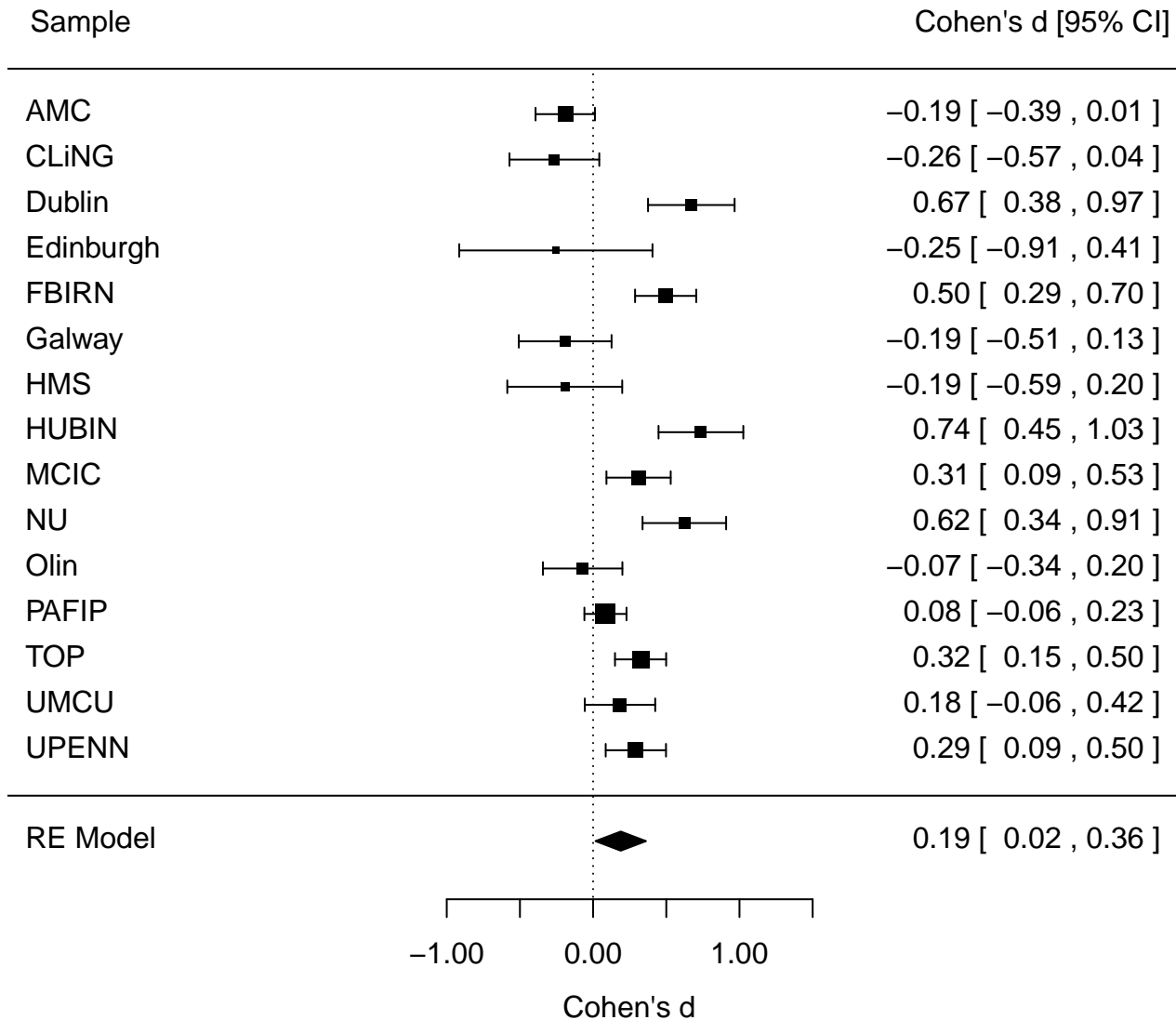

# Right Palidum



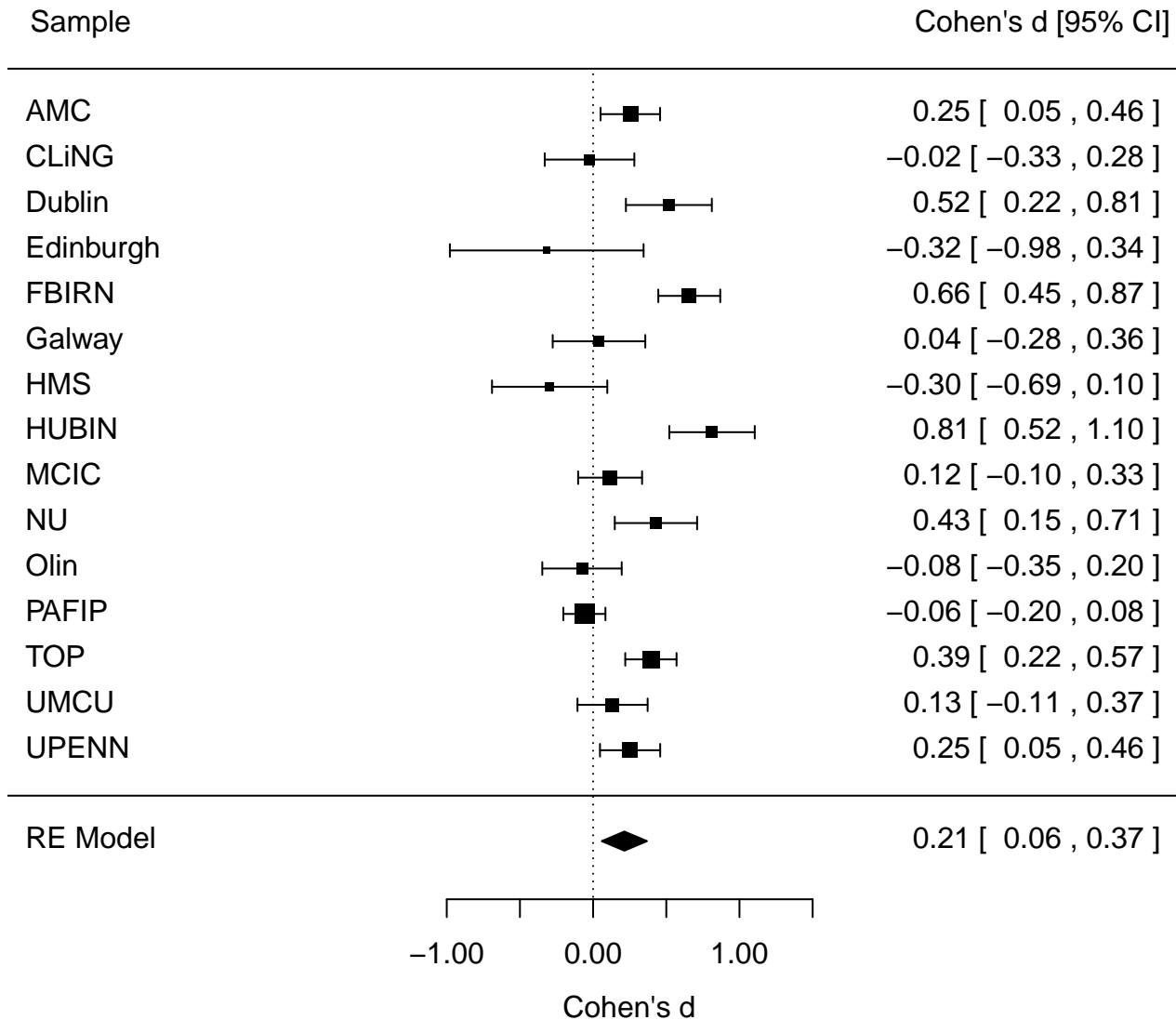

# Mean Lateral Ventricle



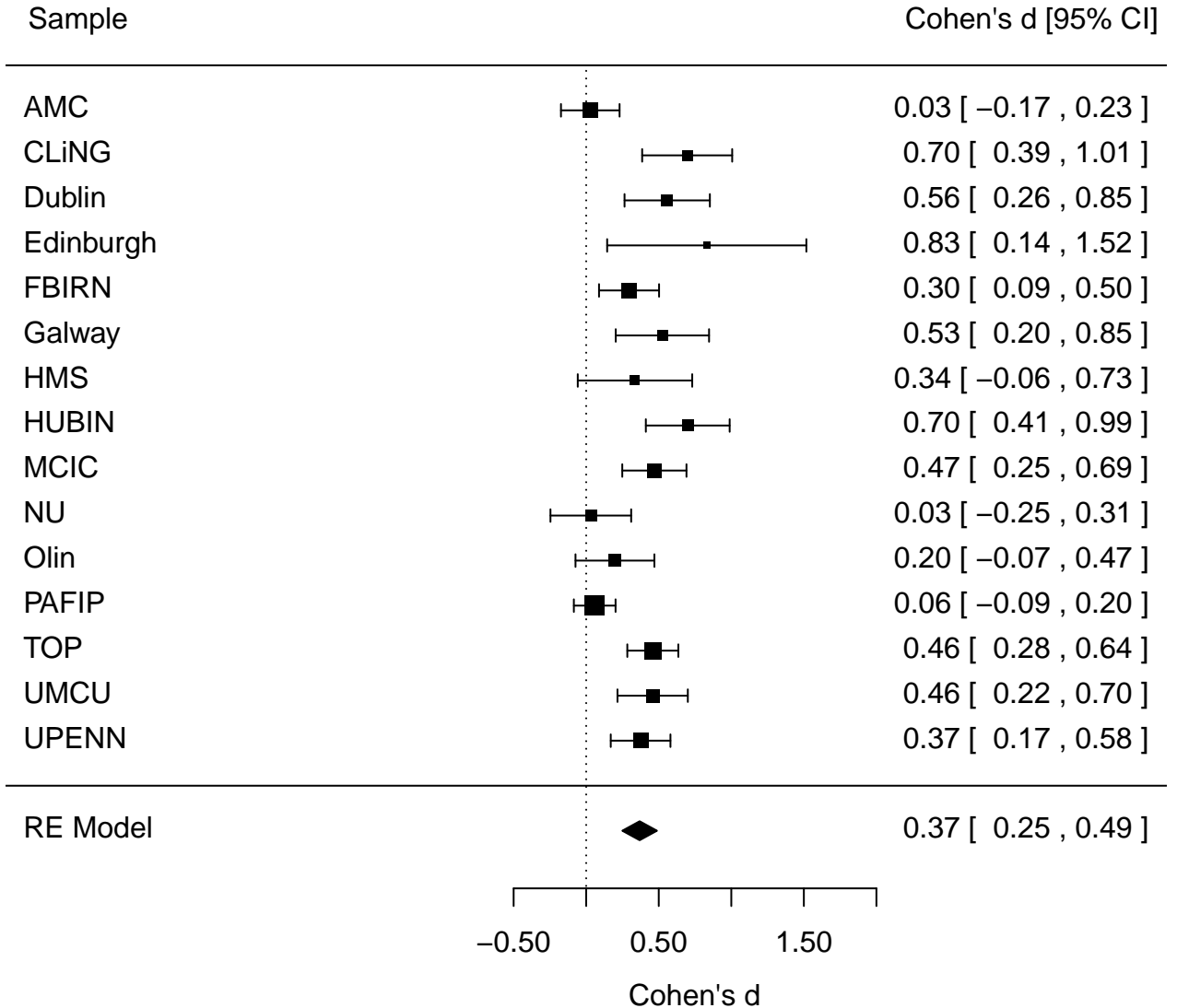

# Left Lateral Ventricle





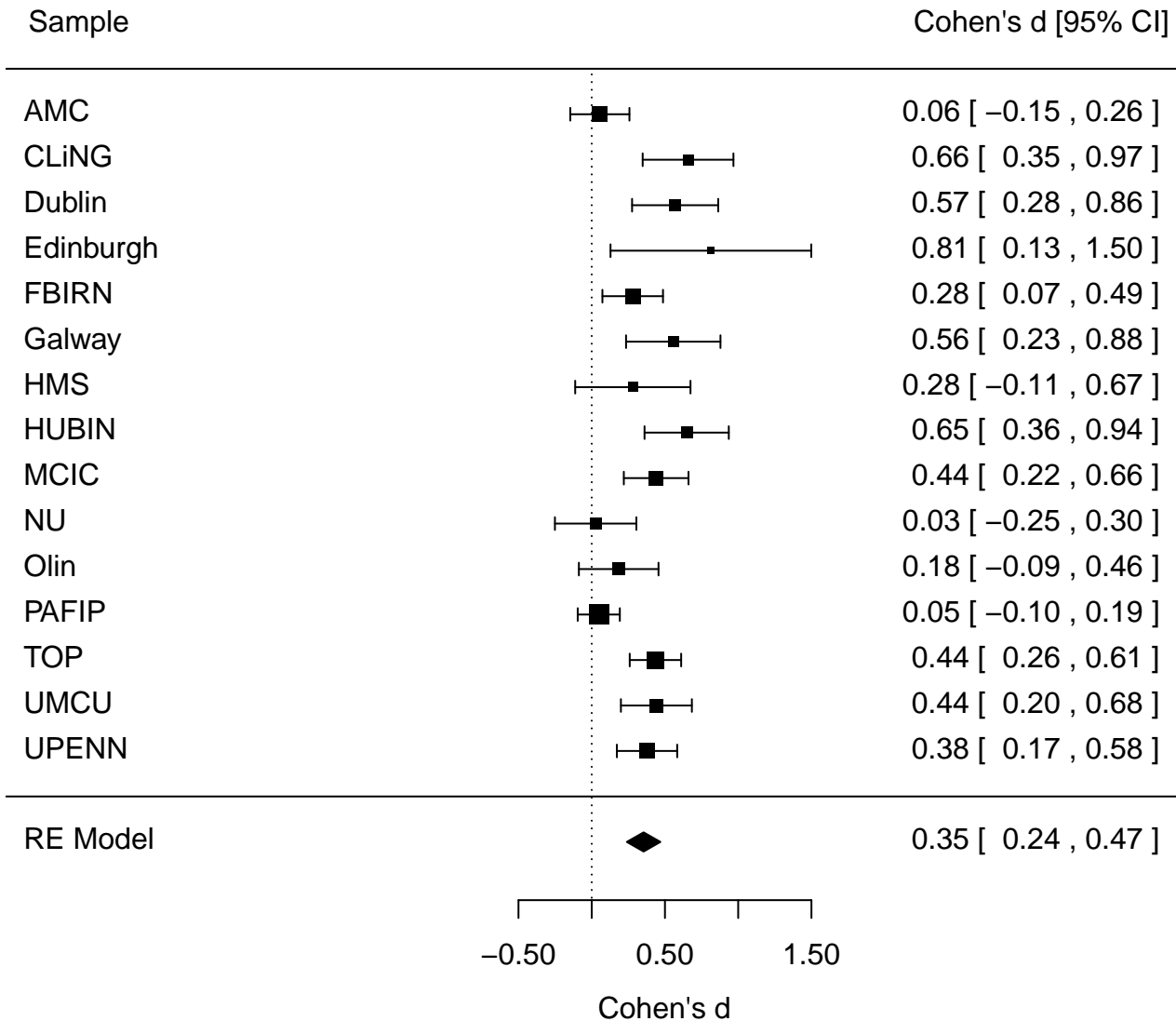

# Right Lateral Ventricle

