Supporting Information

S2: Figures.

Figure A: Carnivore damage on vertebrae from the OCS.

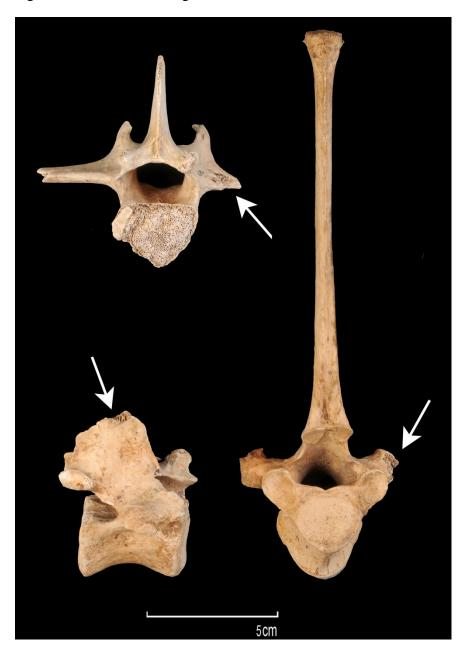

Figure B: Taphotypes for ulnae from the OCS.



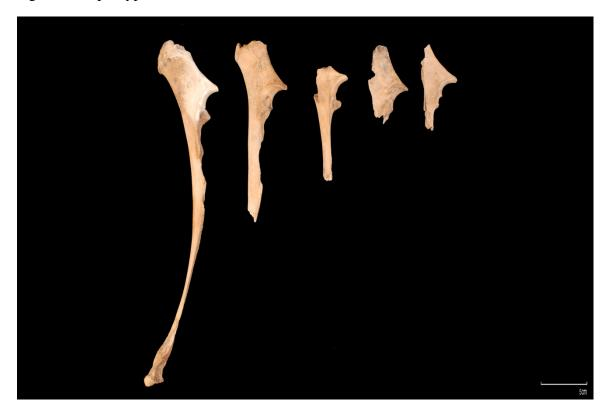

Figure C: Taphotypes for radius from the OCS.



Figure D: Taphotypes for tibiae from the OCS.



Figure E: Taphotypes for humerus from the OCS.



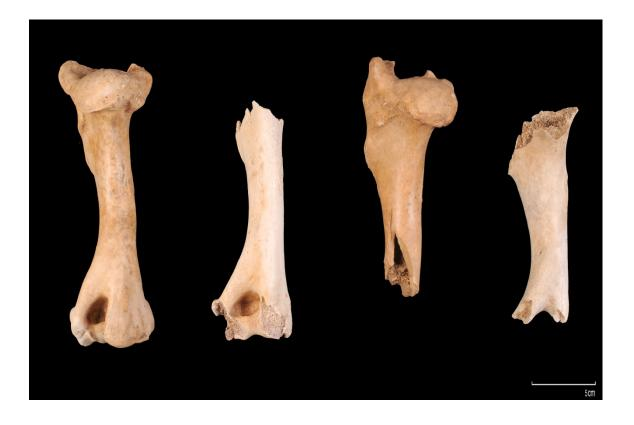

Figure F: Taphotypes for femur from the OCS.



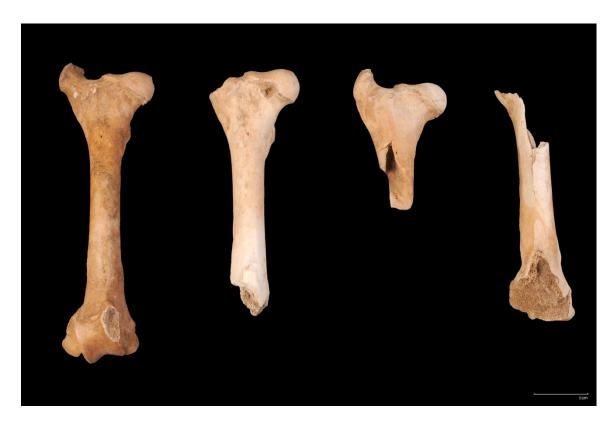

Figure G: Tooth mark on an atlas vertebra from the OCS.

