Group 3S: CLs / Lenke 5CN



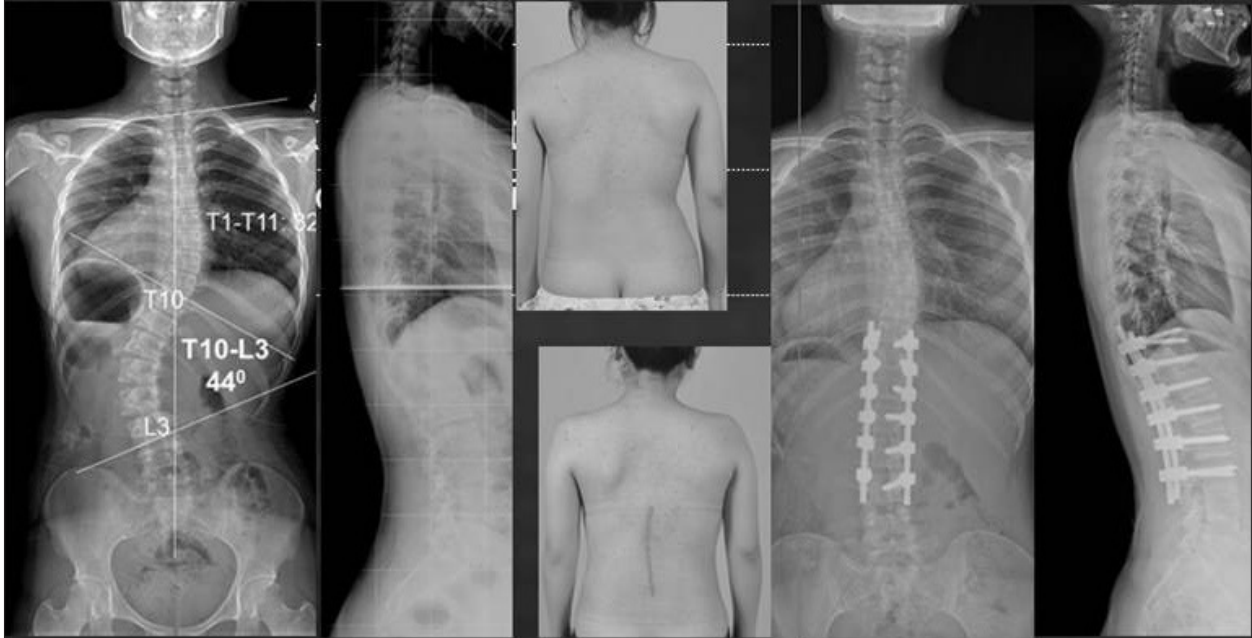

F/15, right shoulder slightly higher

PSSIF T10-L3

Case 4. 15 year-old-girl with Group 3S.