Supplementary Figure 1.



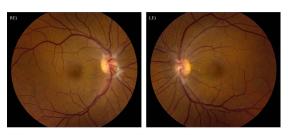

Ophthalmoscopy of patient No. 3 reveals bilateral optic disc fibrosis. This is a very characteristic finding that was present in all seven of our patients with the syndrome of polycythemia, paraganglioma/pheochromocytoma and somatostatinoma; abbreviations: RE-right eye; LE-left eye;