**Figure e-1.** Flow diagram for the diagnostic accuracy of the random-forest classifier in people with multiple sclerosis and neuromyelitis optica.

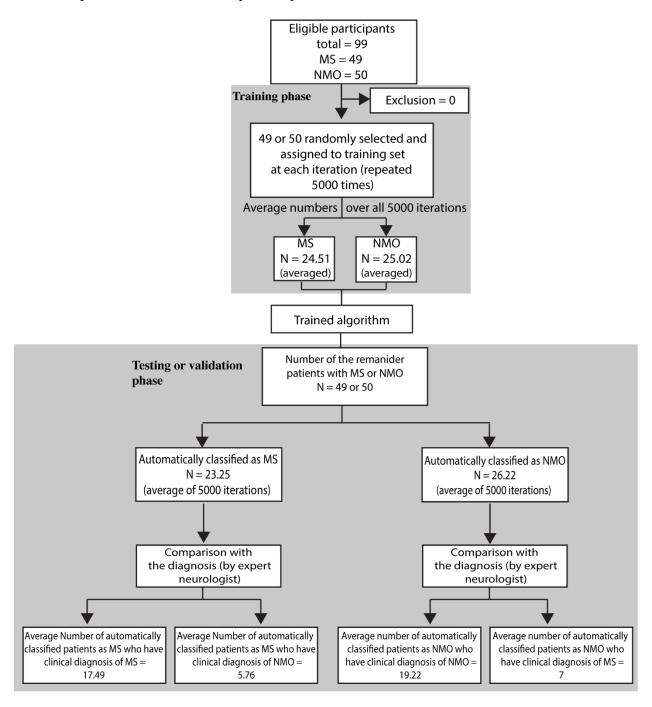

Figure e-2. Standardized lesion volume in people with multiple sclerosis and neuromyelitis optica.

