Correlation of neuroendocrine features with prognosis of nonsmall cell lung cancer

Supplementary Materials

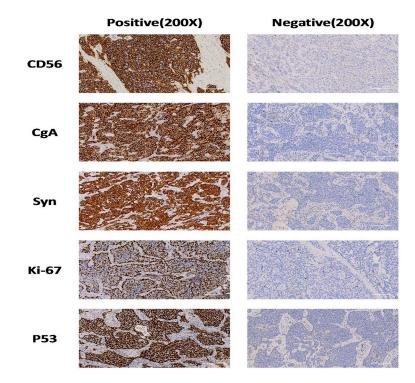

Supplemetary Figure S1: Samples were stained by immunohistochemical method, and representative images of positive and negative staining were shown as indicated. Images were taken under microscope and magnified by 200× fold.