PA1



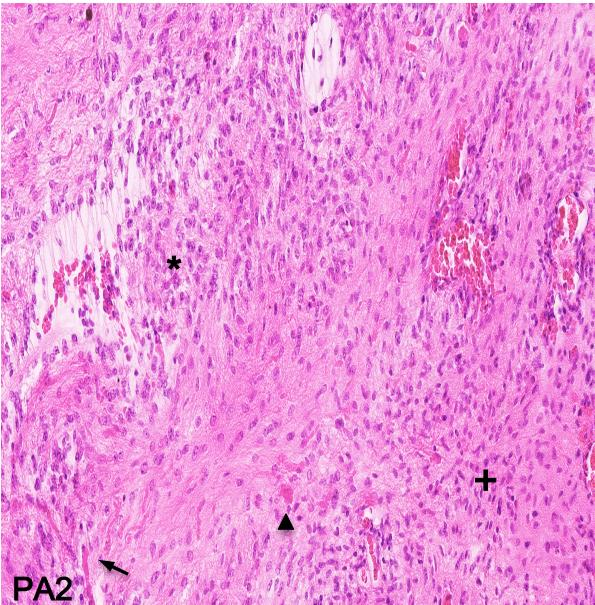

PA2



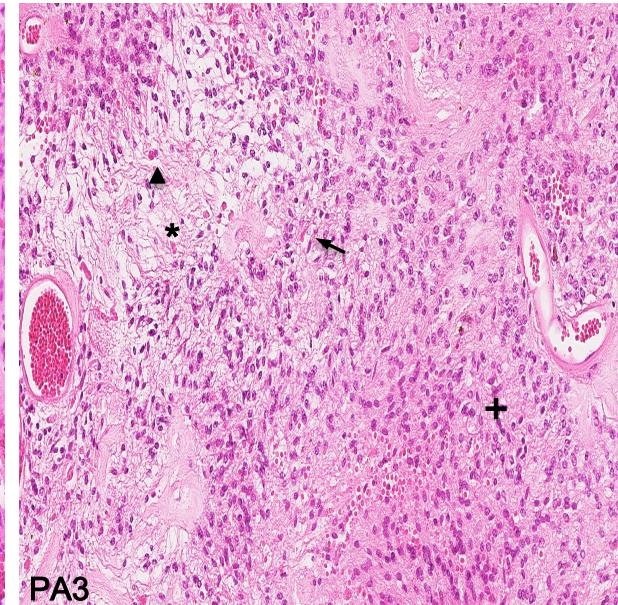

PA3



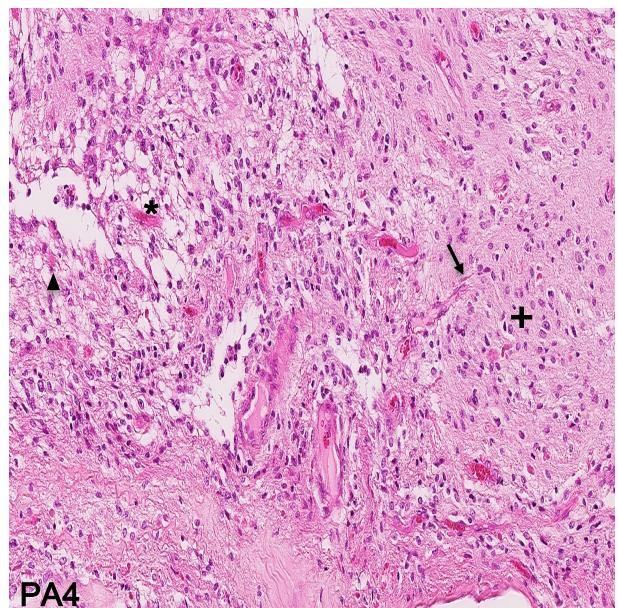

PA4



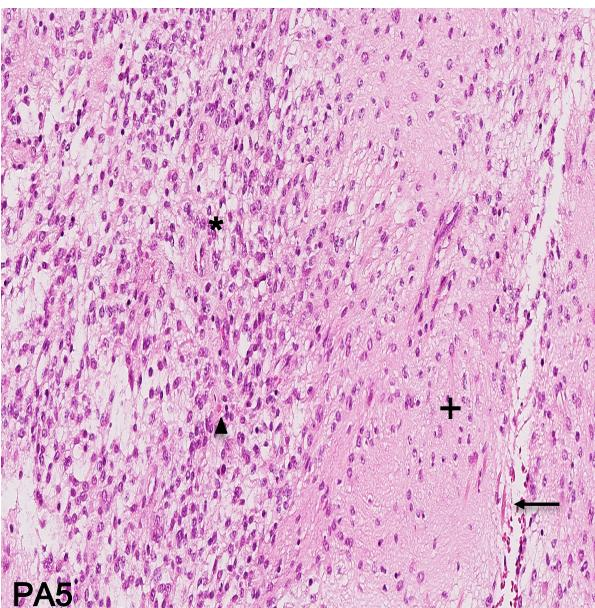

PA5



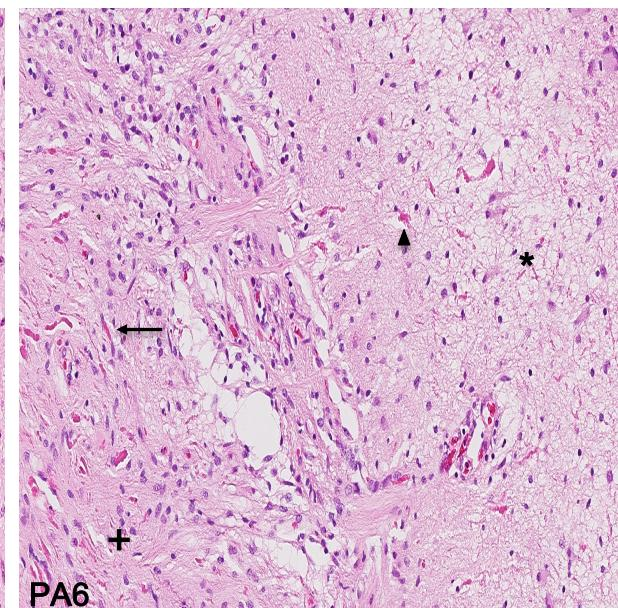

PA6

S1 Fig. Hematoxylin-Eosin staining of six PA cases. PA histopathological characteristics; compact (+) and loose (*) areas, Rosenthal fibers (arrow), eosinophilic granular bodies (arrow head). 200x magnification.