Supplementary Figure S2

Patient 2 Primary Tumour



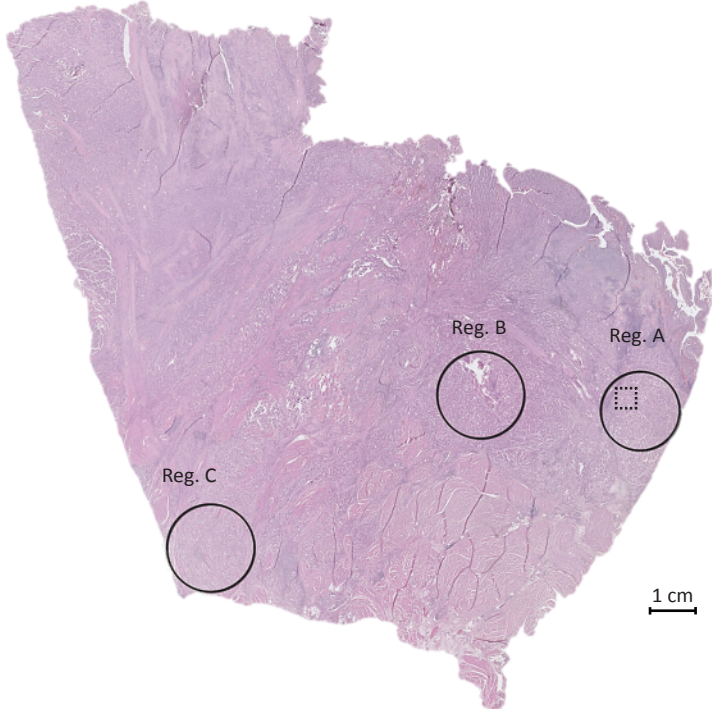

Patient 2 Lymph Node Metastasis



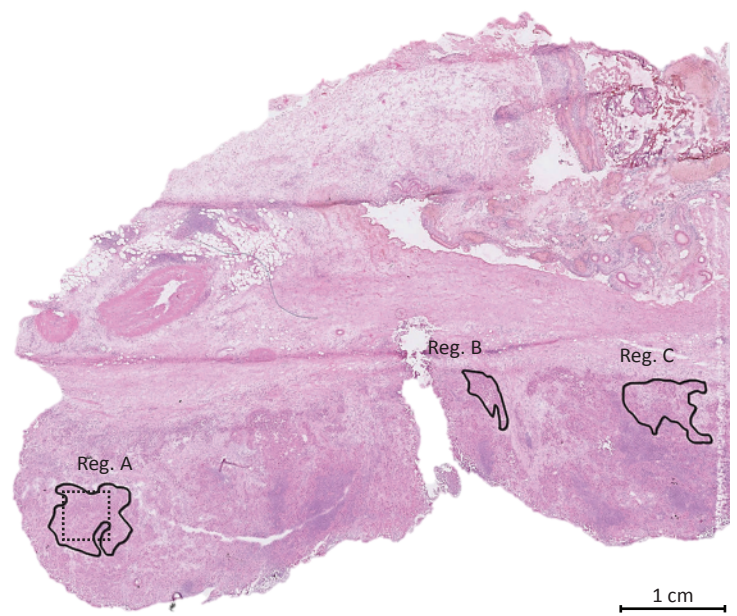

Patient 2 Distant Metastasis - Small Intestine



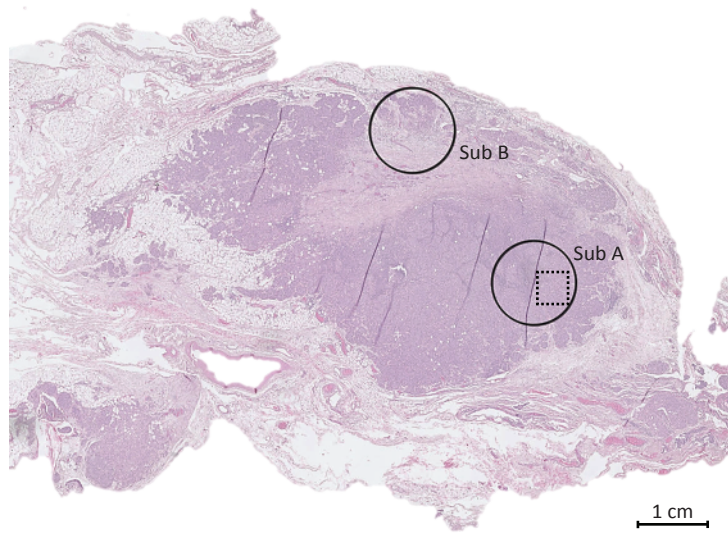

Primary Tumour



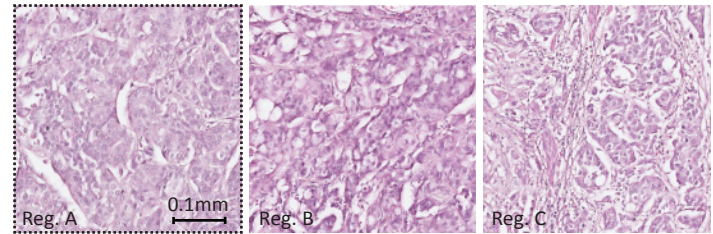

Lymph Node Metastasis



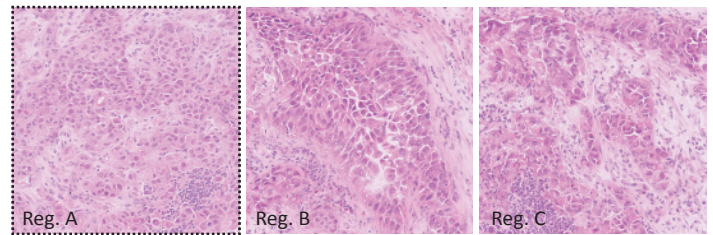

Distant Metastasis



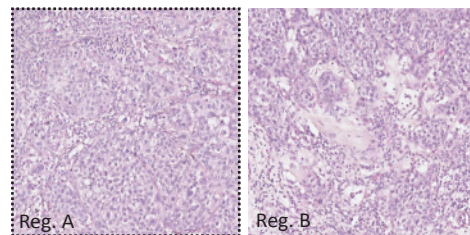

Supplementary Figure S2 - Laser micro dissection overview – Patient 2. Presented is the primary tumour (FFPE), the lymph node metastasis (FF), and distant metastasis (FFPE) in the small intestine from patient 2. For FFPE samples, small cellular regions were obtained by punctures indicated by circles whereas for FF samples, regions were procured by laser micro dissections. Images of each subpopulation at 40x magnification are presented and a box placed in region A in each sample for comparison. Scalebars are indicated in macro-figures.