CAPILLARY



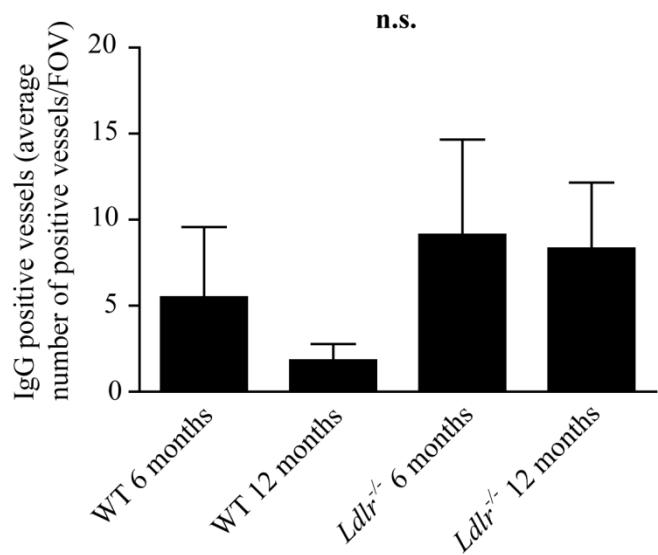

ARTERIOLES



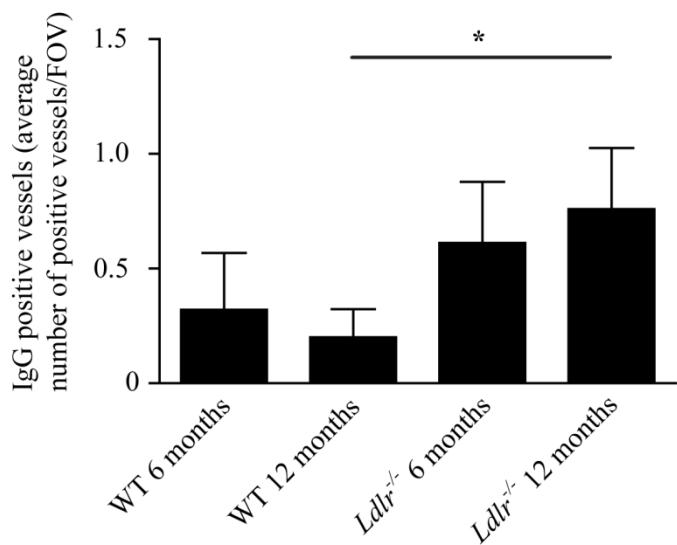

S6 Fig. IgG positive capillaries or arterioles of 6 and 12 months old WT and *Ldlr*^{-/-} mice. Analysis of variance with Bonferroni post-hoc test, * $P < 0.05$. WT, wild-type; *Ldlr*^{-/-}, low-density lipoprotein receptor deficient mice; n.s., not significant.