

## Supplementary Data



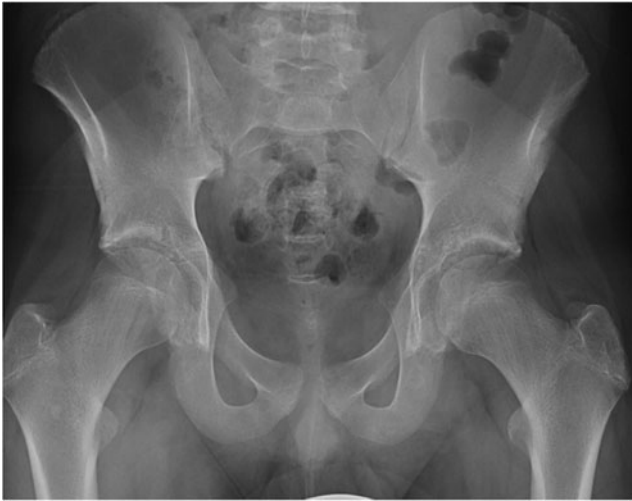

**SUPPLEMENTARY FIG. S1.** Pelvic radiograph in P1, age 17.1 years, showing normal femoral epiphyses.