

asymptomatic patient



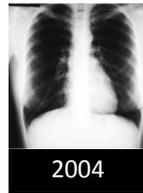

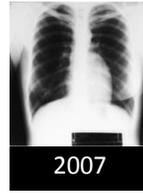

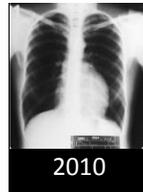

Regular screening chest X-rays reported as normal



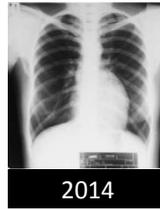

Screening chest X-ray
Enlarged cardiac silhouette

2013

2014

Surgery,
diagnosis
of SFT

Echocardiography,
MRI, coronary CTA



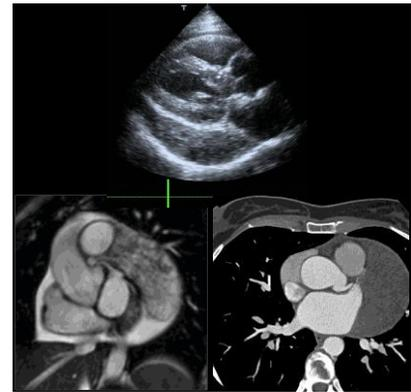

MRI

MRI

2015

MRI

2016

MRI

2017

MRI

Regular MRI
follow-up:
no recurrence

