

Esophageal passage seen with RT head rotation



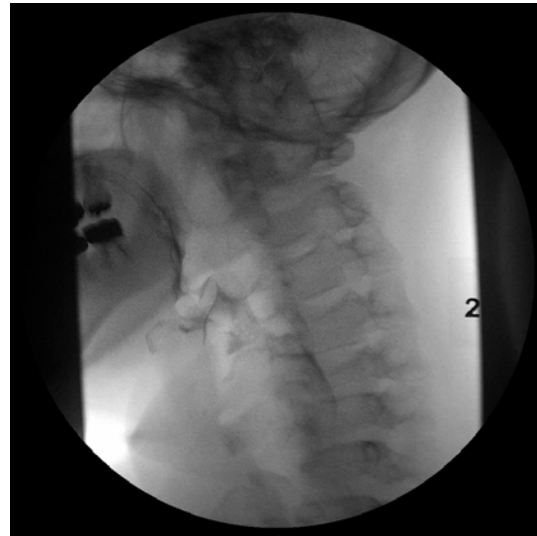

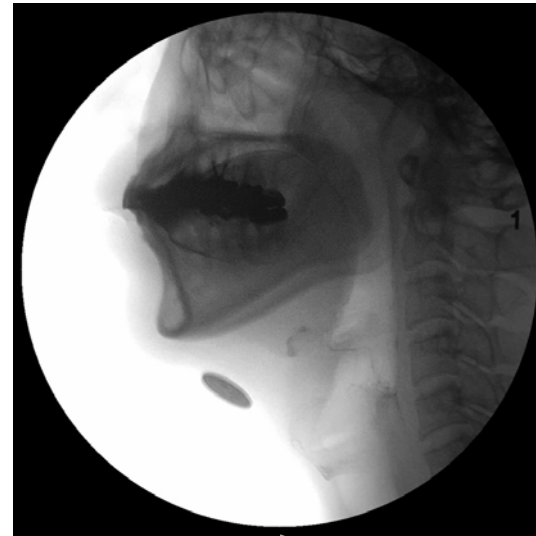

Recovery of normal swallowing function

No esophageal passage

