## Supplementary Data



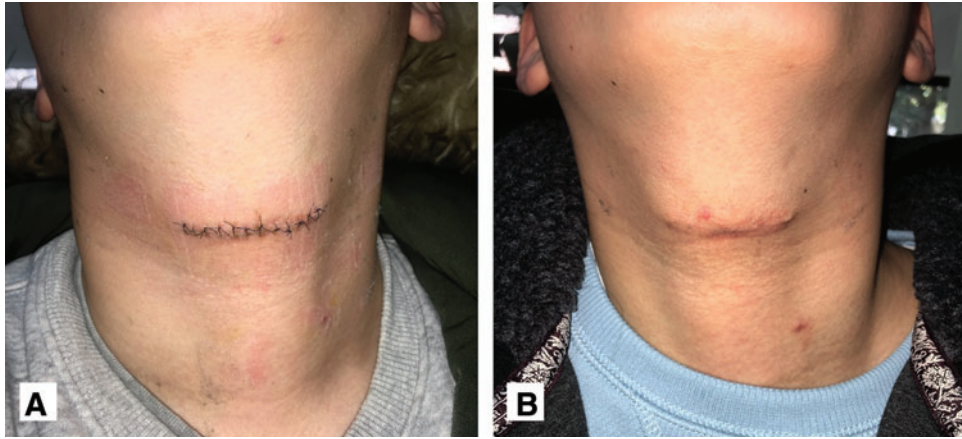

**SUPPLEMENTARY FIG. S1.** (A, B) Following the conventional operation, a persistent scar is present.