

## Supplementary Figure 1: Brain MRI for individual II-8 at infancy



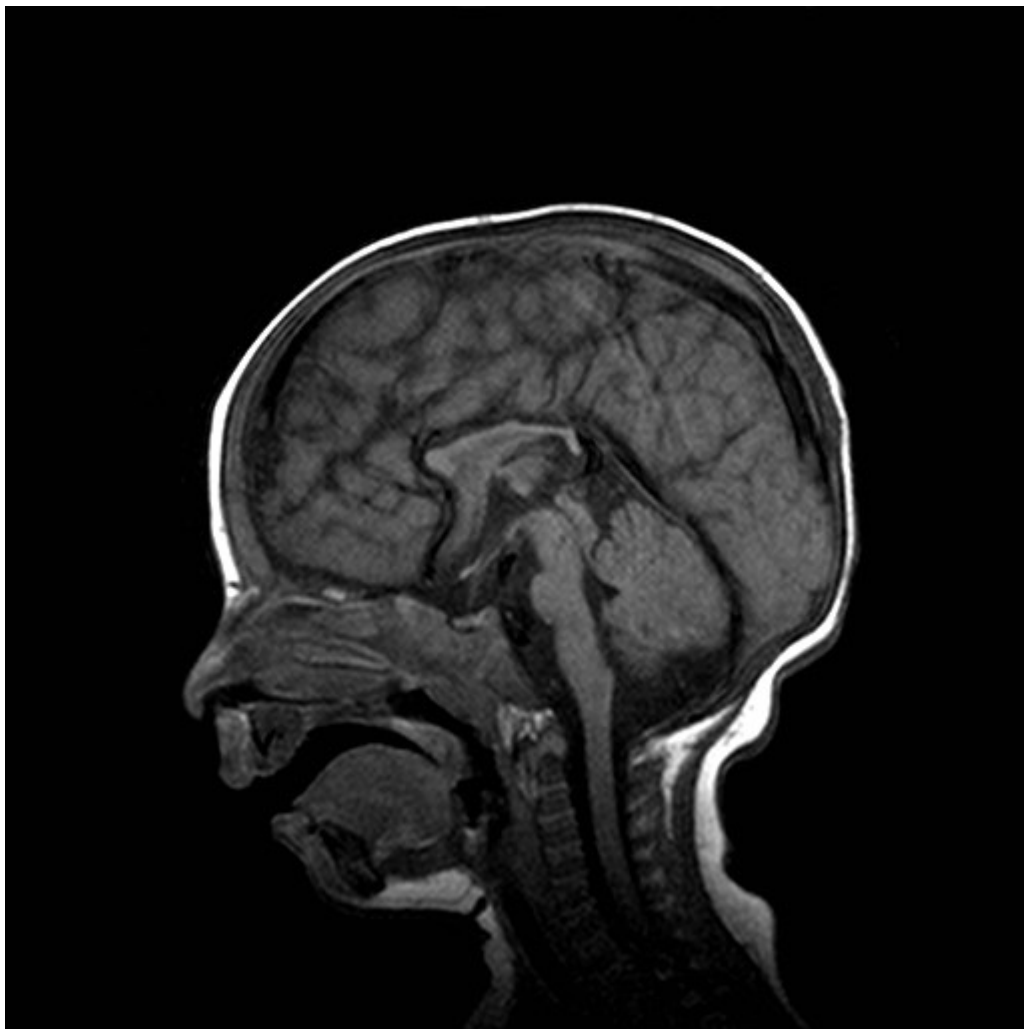

Sagittal image of the brain shows hypoplasia of the corpus callosum with loss of the gyral infolding of the cingulate gyri. There is an unusual thickened appearance to the lamina terminalis. Small pons and brainstem. Small mega cisterna magna.