er as more stringent criteria are employed. Specificity is quite high with the strictest criteria (0.96) but declines to 0.76 when criteria are made less stringent to gain improved sensitivity.

References

- Uusitupa M, Pyorala K, Raunio H, Rissanen V, Lampainen E: Sensitivity and specificity of the Minnesota Code Q-QS abnormalities in the diagnosis of myocardial infarction verified at autopsy. Am Heart J 1983;106:753–757
- Pahlm O, Haisty WK Jr, Wagner NB, Pope JE, Wagner GS: Specificity and sensitivity of QRS criteria for diagnosis of single and multiple myocardial infarcts. Am J Cardiol 1991;68:1300–1304
- Blackburn H, Keys A, Simonson E, Rautaharju P, Punsar S: The electrocardiogram in population studies: A classification system. Circulation 1960;21: 1160–1175
- Baumgartner H, Porenta G, Lau Y-K, Wutte M, Klaar U, Mehrabi M, Siegel RJ, Czernin J, Lauger G, Sochor H, Schelbert H, Fishbein MC, Maurer G:

- Assessment of myocardial viability by dobutamine echocardiography, positron emission tomography and thallium-201 SPECT—Comparison with histopathology in explanted hearts. *J Am Coll Cardiol* 1998;32:1701–1708
- Shirani J, Lee J, Quigg R, Pick R, Bacharach SL, Dilsizian V: Relation of thallium uptake to morphologic features of chronic ischemic heart disease: Evidence for myocardial remodeling in noninfarcted myocardium. *J Am Coll Cardiol* 2001;38:84–90
- Karnegis JN, Matts J,Tuna N, for the POSCH Group: Development and evolution of electrocardiographic Minnesota Q-QS codes in patients with acute myocardial infarction. Am Heart J 1985;110:452

 –459
- Perrone-Filardi P, Pace L, Prastaro M, Squame F, Betocchi S, Soricelli A, Piscione F, Indolfi C, Crisci T, Salvatore M, Chiariello M: Assessment of myocardial viability in patients with chronic coronary artery disease— Rest—4-hour—24-hour ²⁰¹Tl tomography versus dobutamine echocardiography. Circulation 1996;9:2712–2719
- Iskandrian A, Hakki A-H, Kane SA, Goel IP, Mundth ED, Hakki A-H, Segal BL: Rest and redistribution thallium-201 myocardial scintigraphy to predict improvement in left ventricular function after coronary arterial bypass grafting. Am J Cardiol 1983;51:1312–1316

Clin. Cardiol. 27, 100 (2004)

Images in Cardiology: Interventricular Septal Dissection

KYUNG-WOO PARK, M.D., JUN-HEE LEE, M.D., YONG-JIN KIM, M.D., DAE-WON SOHN, M.D., PH.D., CHUN-SOO PARK, M.D.,* HYUK AHN, M.D., PH.D.

Department of Internal Medicine and *Department of Thoracic Surgery, Seoul National University College of Medicine, Seoul, Korea

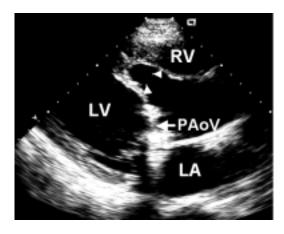

FIG. 1 Parasternal long-axis view during systole showing the dissected interventricular septum (arrowheads) and prosthetic aortic valve (PAoV, arrow). RV = right ventricle, LV = left ventricle, LA = left atrium.

RV T

FIG. 2 Parasternal short-axis view during systole showing LV cavity with a dissected interventricular septum (arrowheads).

Dissection of the interventricular septal wall is a very rare condition, usually associated with sinus of Valsalva aneurysm. A 45-year-old man, who had had aortic valve replacement surgery for severe aortic regurgitation two years prior to admission presented with increasing dyspnea (NYHA class II). Cardiac echocardiography showed an interventricular septal dissection from the prosthetic aortic valve to the papillary muscle level of the left ventricle. The patient had Behcet's disease, which only became apparent during the present admis-

sion. Homograft aortic valve replacement surgery was performed and an autopericardial patch was applied to the torn septum.

Reference

 Wu Q, Xu J, Shen X, Wang D, Wang S: Surgical treatment of dissecting aneurysm of the interventricular septum. Eur J Cardiothorac Surg 2002;22(4):517–520