

Supplementary Data



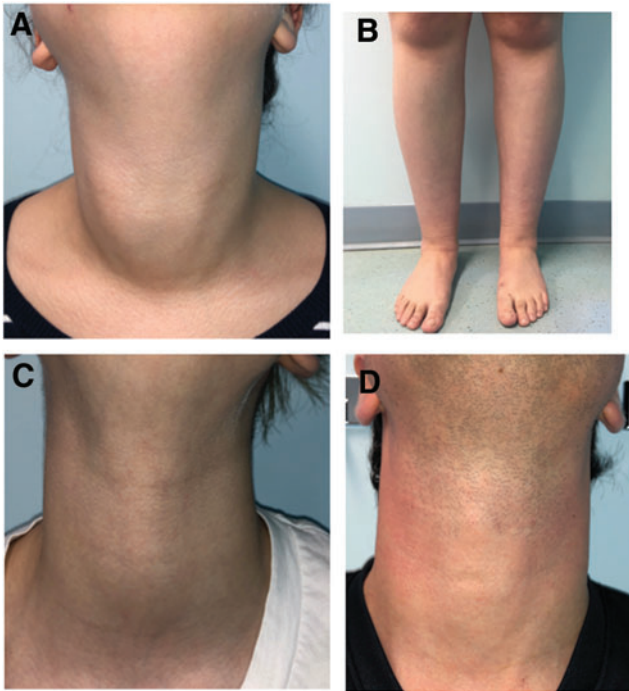

SUPPLEMENTARY FIG. S1. (A, C, D) Neck pictures of the proband brother and father, respectively (see also Supplementary Table S1). (B) Picture of the lower extremities of the proband showing the nonpitting edema.

SUPPLEMENTARY TABLE S1. THYROID ULTRANOGRAPHY AND VITAL SIGNS

Individual	Lobe	Ultranography of the thyroid gland				Heart rate, beats/min	BP, mmHg
		Length, mm	Width, mm	Depth, mm	Volume, mL		
Proband	Rt	82	32	26	103	120	133/21
	Lt	77	27	20			
Brother	Rt	48	14	15	11	88	119/71
	Lt	41	17	17			
Father		Not available ^a				60	129/69

^aEstimated weight from examination and scintigraphy 18–20 g.
BP, blood pressure.