Supplemental Figure 1

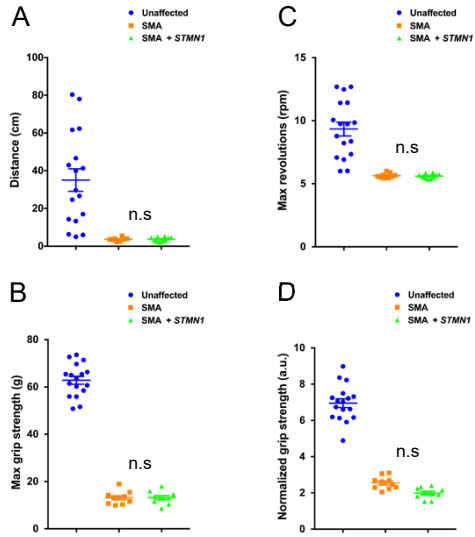

Supplemental Figure 2

A Brain



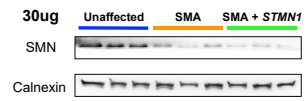

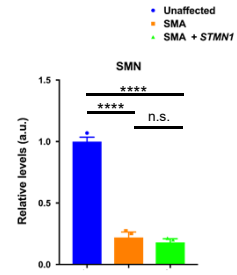

B Spinal Cord



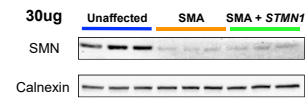

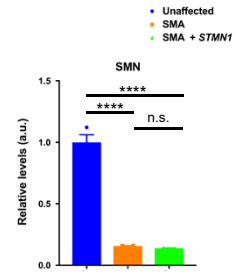

Supplemental Figure 3



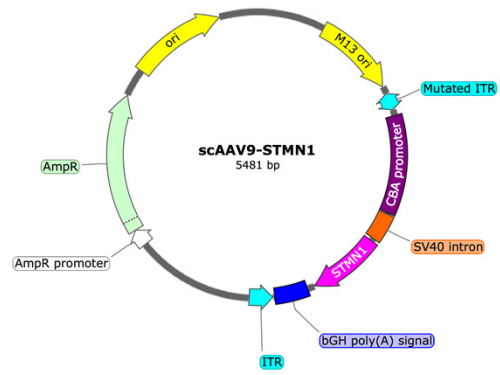

Supplemental Figure 4

