High Dose - Optic nerve head infiltration



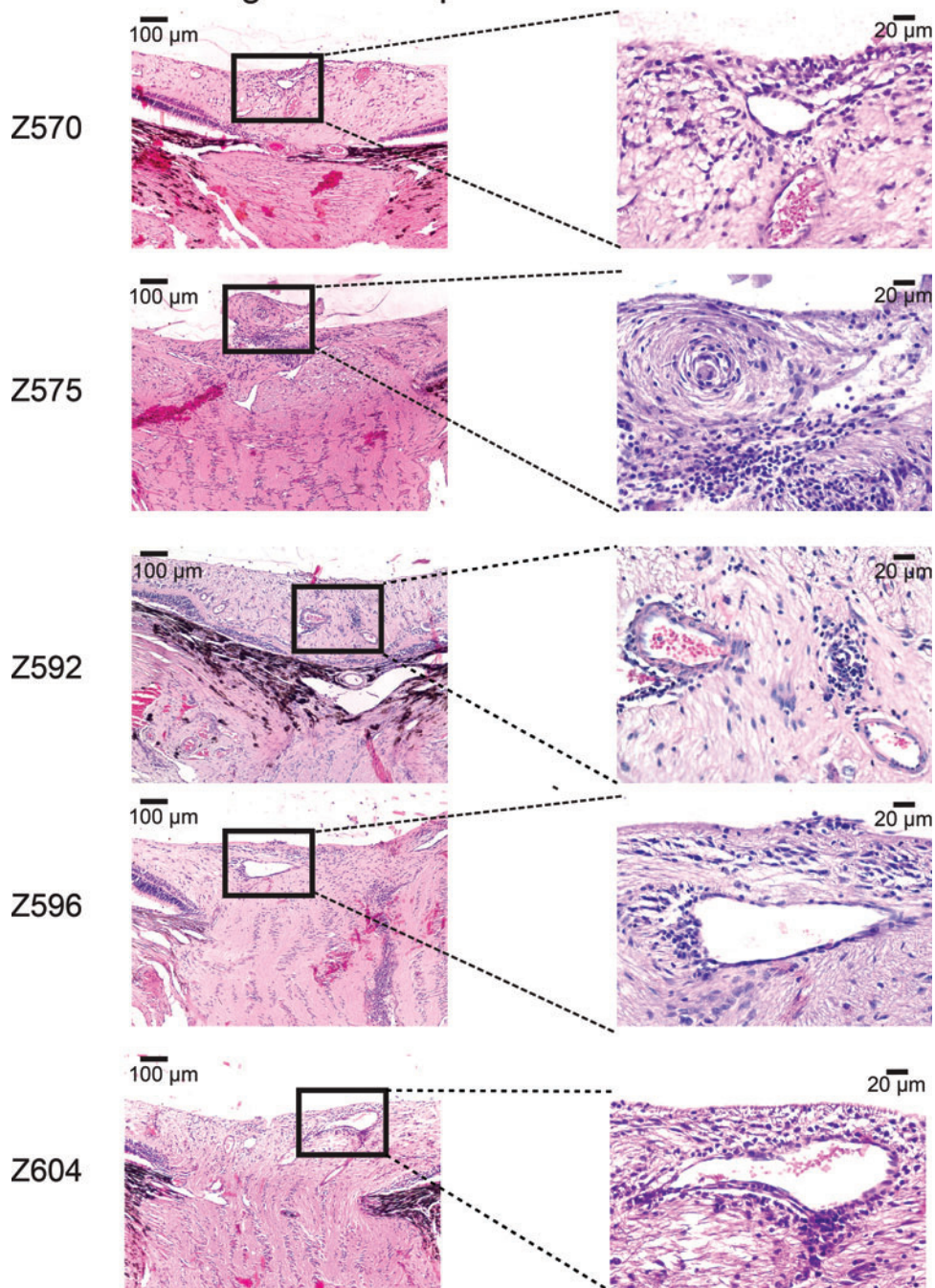

Supplementary Figure S7. Illustration of perivascular infiltration within the optic nerve head in the high-dose-treated group. Representative photomicrographs of hematoxylin and eosin-stained retinal sections showing lymphoplasmacytic infiltration around blood vessels within the optic nerve head of all five eyes treated in the high-dose group (3.0×10^{12} vg/mL).