Supplemental Figure 1:

Axial ADC maps (a+c) and PET (b+d) of 21 years-old patient with G3 NET of the pancreas and disease progression under chemotherapy. Interval between baseline (a+b) and follow-up (c+d) is 5 months.

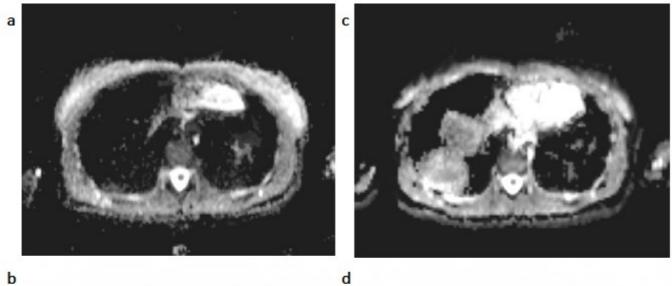

b