Supplemental Figure 1: Bronchoalveolar Lavage Fluid Cell Features in Patients with Chronic Immune Checkpoint Inhibitor Pneumonitis

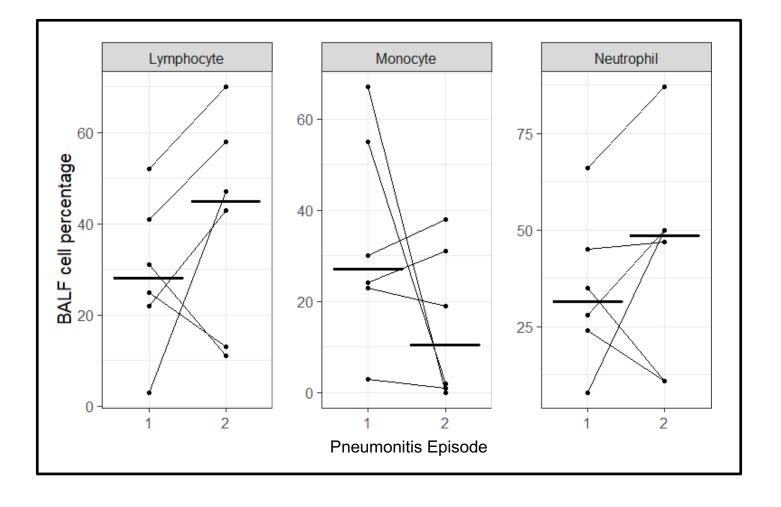

Supplementary material J Immunother Cancer

Supplemental Figure 2: Chronic pneumonitis is associated with brisk lymphocytic inflammation, including highly proliferative PD-1+ CD8+ T cells

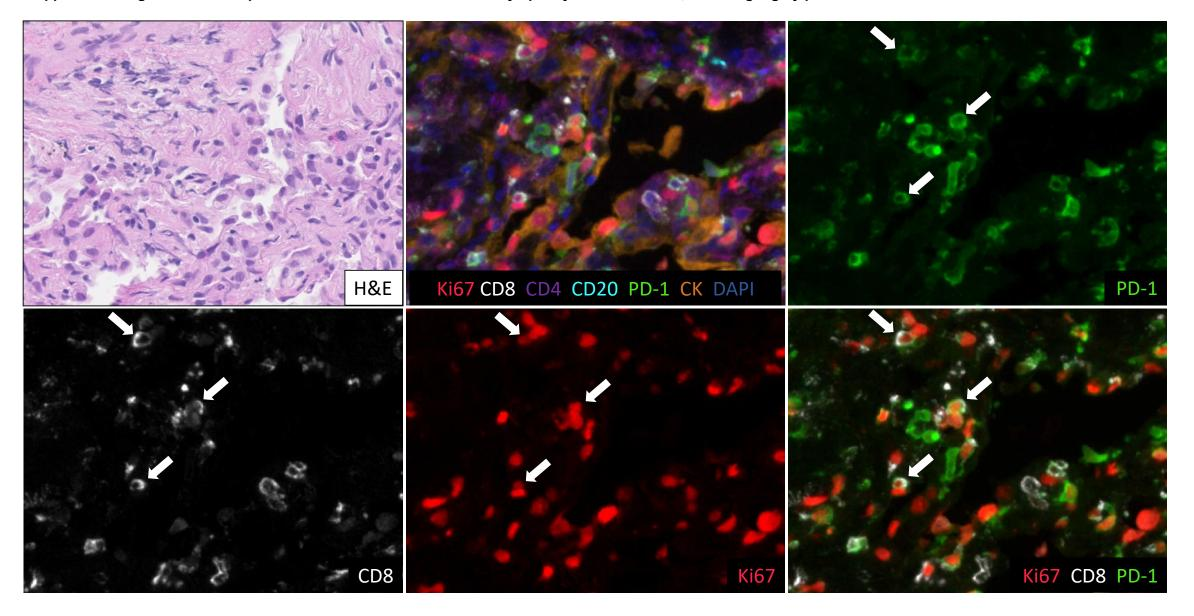

Supplementary material J Immunother Cancer

Supplemental Figure 3: Spaghetti Plots of Corticosteroid Use in Individual Patients with Chronic Immune Checkpoint Inhibitor Pneumonitis

