Supplemental Figure 1

Formation and Characterization of Lipid Droplets of the Bovine Corpus Luteum.

Talbot, H.A., Plewes, M.R., Krause, C., Hou, H., Zhang, P, Rizzo, W.R., Wood, J.R., Andrea S. Cupp, A.S., and Davis, J.S.,; Full Western blotting images of Figure 2



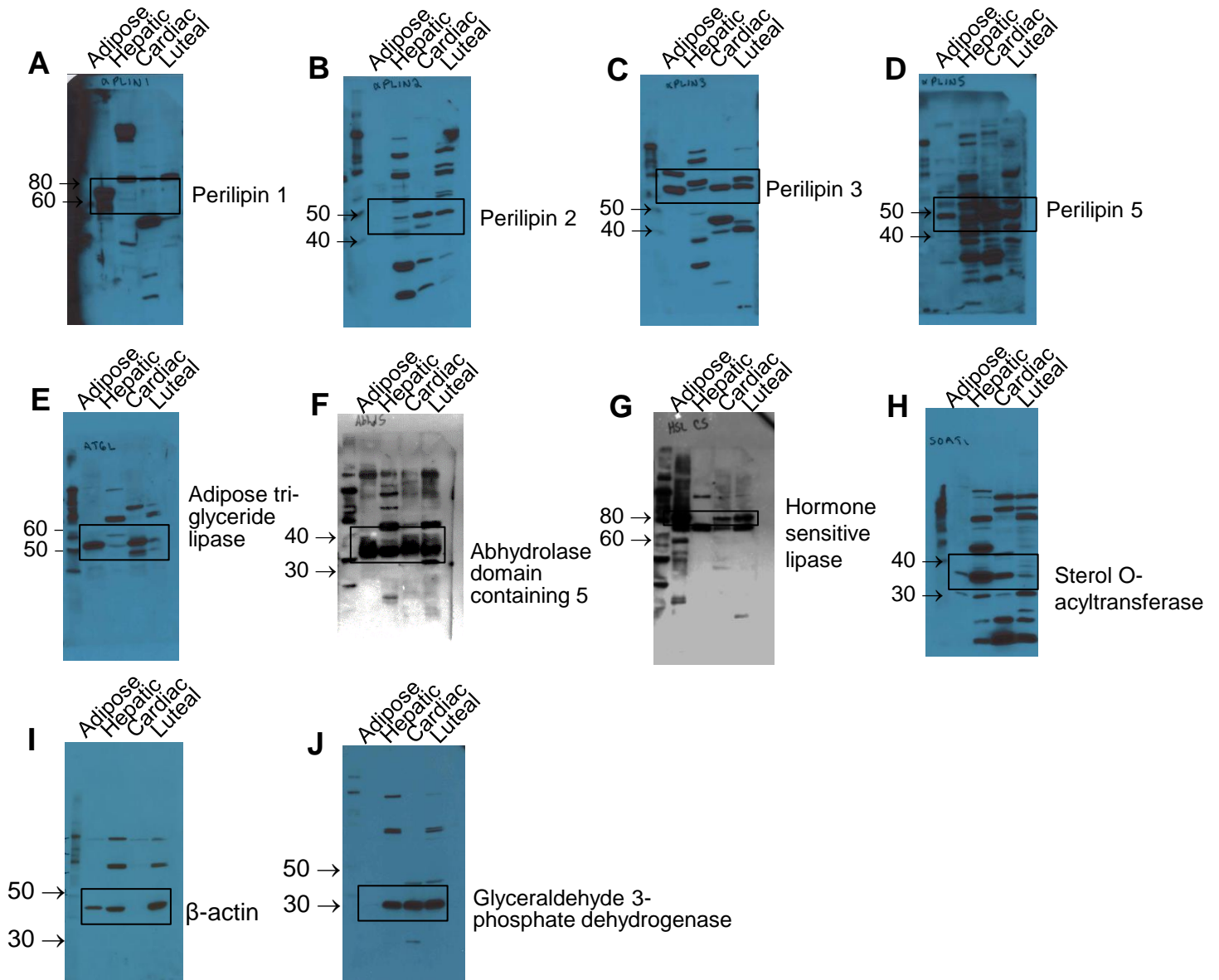

Supplemental Figure 2

Formation and Characterization of Lipid Droplets of the Bovine Corpus Luteum.

Talbott, H.A., Plewes, M.R., Krause, C., Hou, H., Zhang, P, Rizzo, W.R., Wood, J.R., Andrea S. Cupp, A.S., and Davis, J.S.,; Full Western blotting images of Figure 3



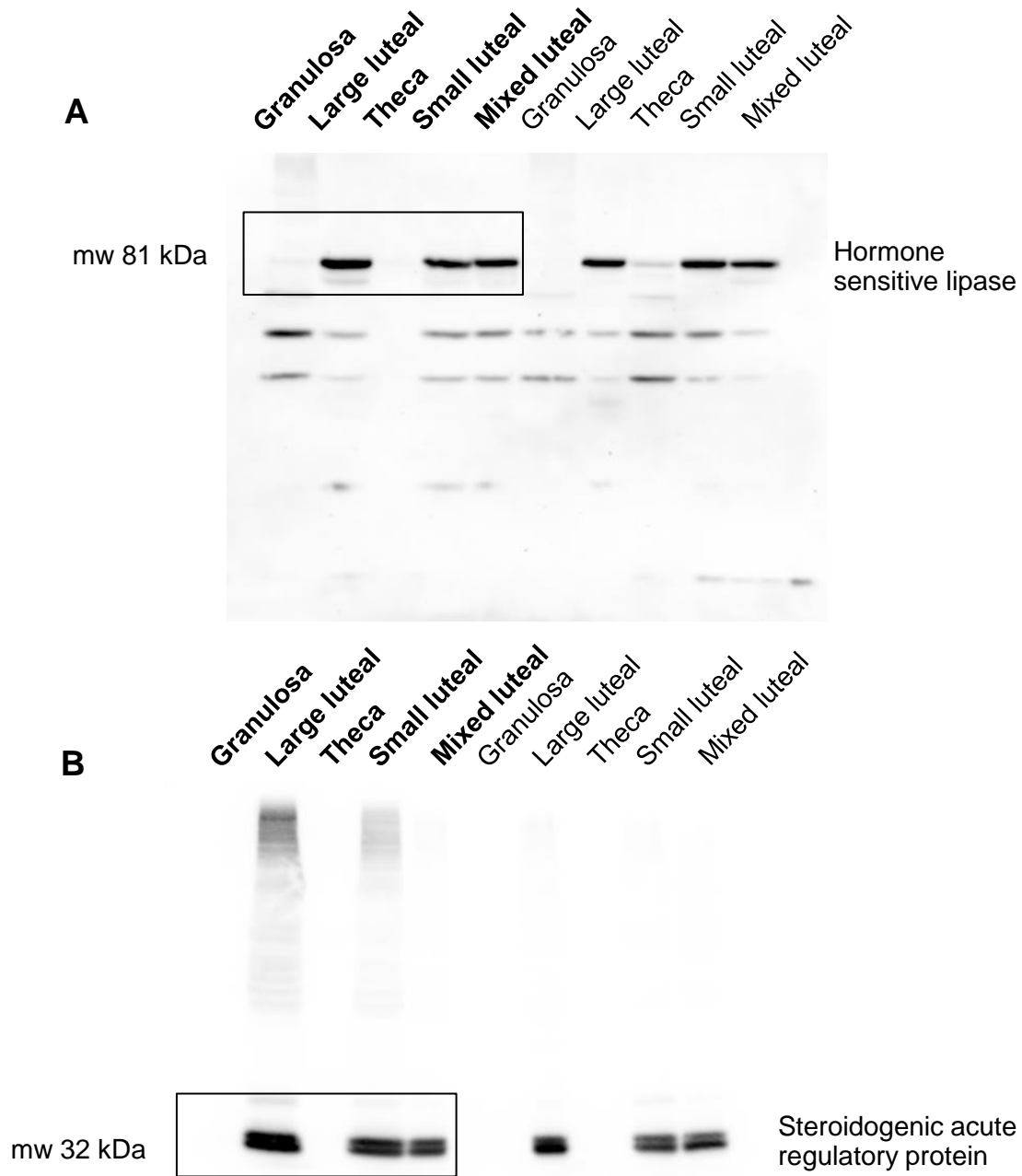

Supplemental Figure 2

Formation and Characterization of Lipid Droplets of the Bovine Corpus Luteum.

Talbott, H.A., Plewes, M.R., Krause, C., Hou, H., Zhang, P, Rizzo, W.R., Wood, J.R., Andrea S. Cupp, A.S., and Davis, J.S.,; Full Western blotting images of Figure 3



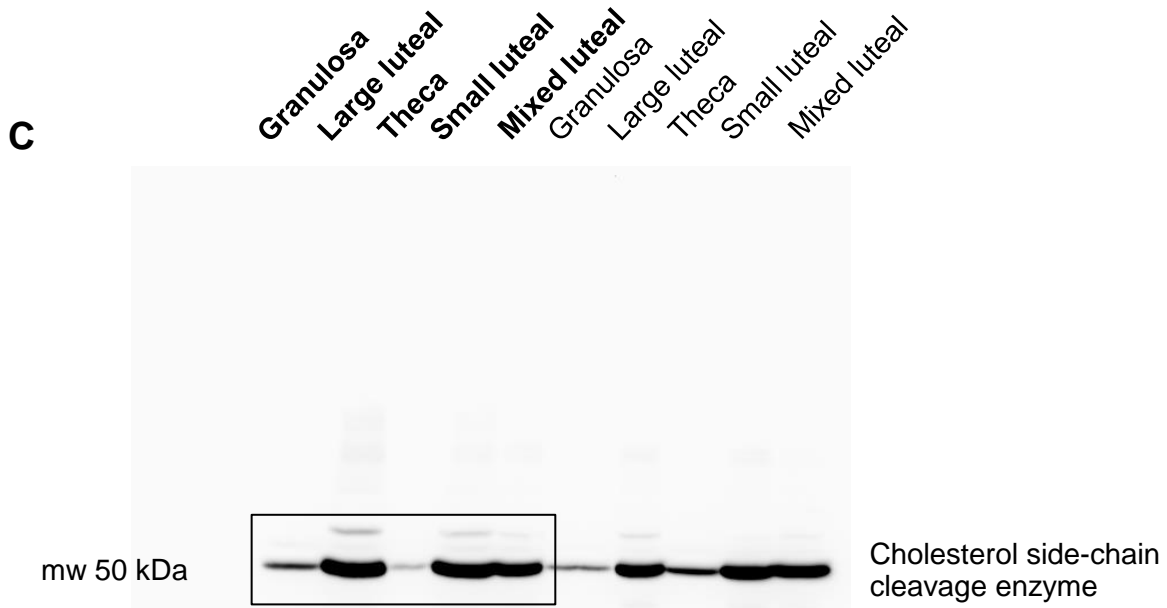

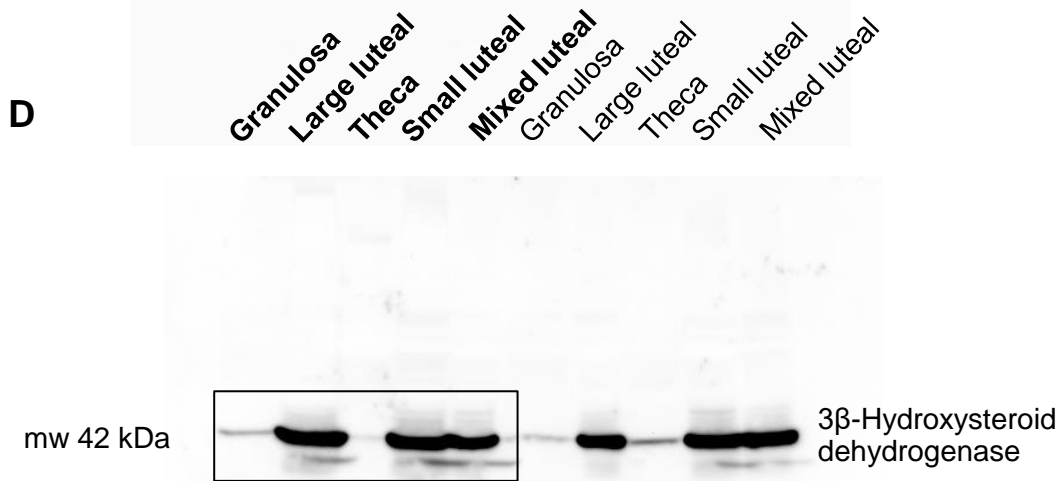

Supplemental Figure 2

Formation and Characterization of Lipid Droplets of the Bovine Corpus Luteum.

Talbott, H.A., Plewes, M.R., Krause, C., Hou, H., Zhang, P, Rizzo, W.R., Wood, J.R., Andrea S. Cupp, A.S., and Davis, J.S.,; Full Western blotting images of Figure 3

