



Day 0



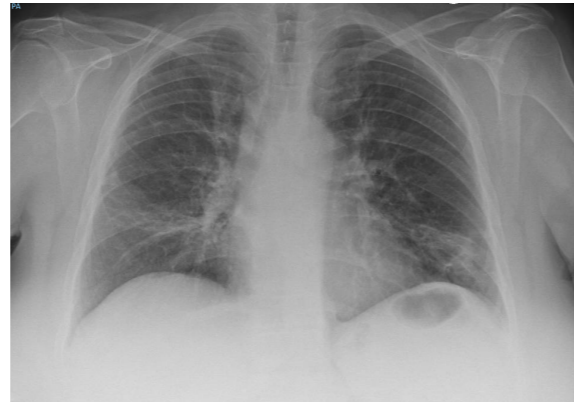

Day 6



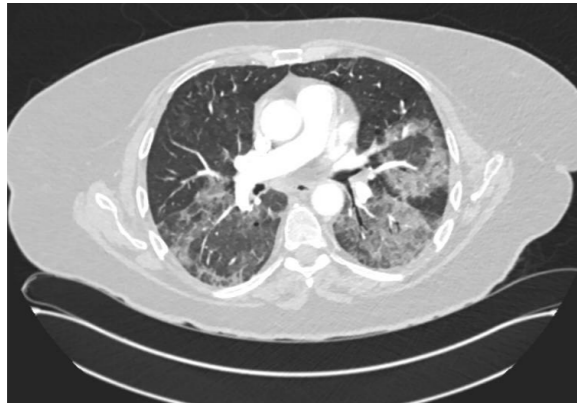

Day 52



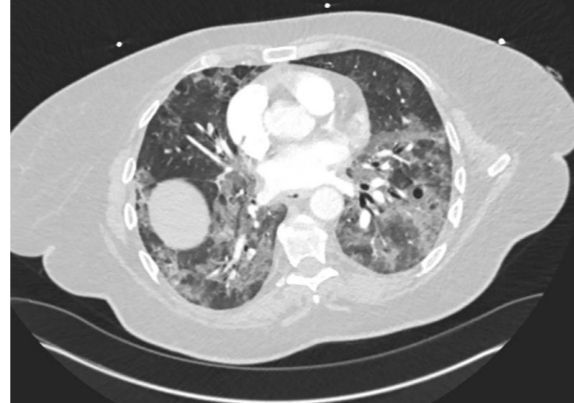

Day 80



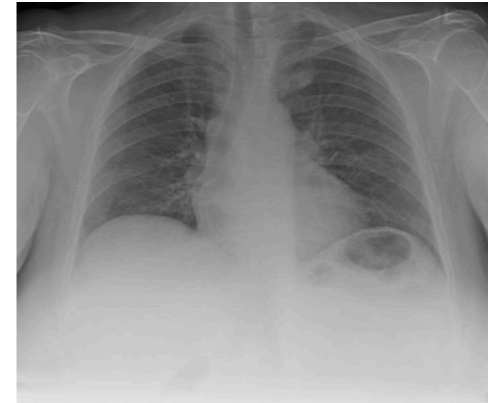

Day 154

**Supplementary Figure 1:** Serial chest radiographs demonstrating progressive bilateral lower lobe changes (upper panels), further characterised as progressive ground glass and cystic changes using serial cross-sectional imaging (lower panels). Resolution of radiological changes seen on plain films was observed by day 154.