THE LANCET Child & Adolescent Health

Supplementary appendix

This appendix formed part of the original submission and has been peer reviewed. We post it as supplied by the authors.

Supplement to: Kappanayil M, Balan S, Alawani S, et al. Multisystem inflammatory syndrome in a neonate, temporally associated with prenatal exposure to SARS-CoV-2: a case report. *Lancet Child Adolesc Health* 2021; published online March 3. http://dx.doi.org/10.1016/S2352-4642(21)00055-9.

APPENDIX

Supplementary File 1

Supplementary File 1 shows the trends of hematological markers (total leucocyte count, % neutrophils, % lymphocytes, total platelet count) and C-Reactive Protein during the course of illness.

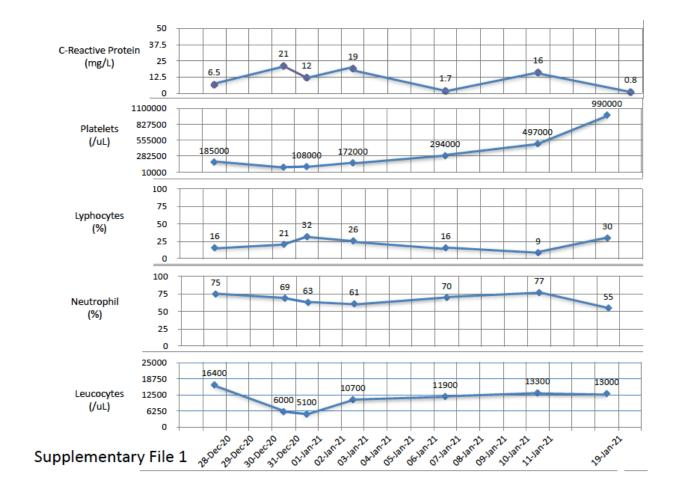

Supplementary File 2

Supplementary File 2 shows echocardiographic image of the right coronary artery (RCA) with prominent, hyper-echogenic, thick-walled appearance. The image was obtained in the left parasternal short-axis view using a high-frequency (12Megahertz) neonatal echocardiography probe.

