Supplementary Figure 1

Picture of positioning of pleural catheters during surgery and corresponding postoperative CT-scan in one patient.

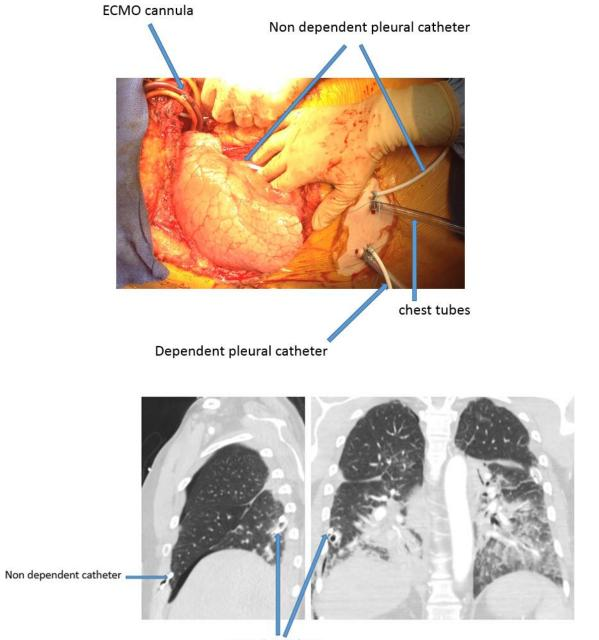

Dependent catheter