Improves Symptoms and **Urinary Biomarkers in** Refractory Interstitial Cystitis/Bladder Pain Syndrome **P**atients **Randomized to** Extracorporeal shock wave therapy **versus Placebo** 

Yuan-Chi Shen<sup>1, 2</sup>, Pradeep Tyagi<sup>3</sup>, Wei-Chia Lee<sup>1, 2</sup>, Michael Chancellor<sup>4</sup>, Yao-Chi Chuang<sup>1, 2</sup>

Department of Urology <sup>1</sup>, The Center of Excellence in Shockwave Medicine and Tissue Regeneration<sup>2</sup>, Kaohsiung Chang Gung Memorial Hospital, Chang Gung University College of Medicine, Kaohsiung, Taiwan; Department of Urology<sup>3</sup>, University of Pittsburgh, School of Medicine,

Pittsburgh, Pennsylvania

Department of Urology<sup>4</sup>, Beaumont Health System, Oakland University William Beaumont School of Medicine, Royal Oak, MI

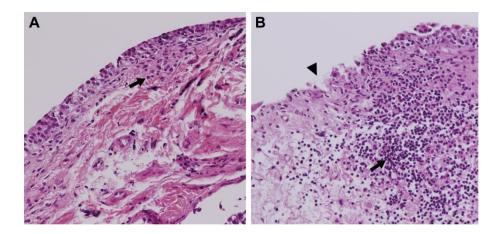

A. mild lymphocytic infiltration (arrow)

B. moderate lymphocytic infiltration (arrow) associated with mucosal denuding (arrowhead)