

**Sham**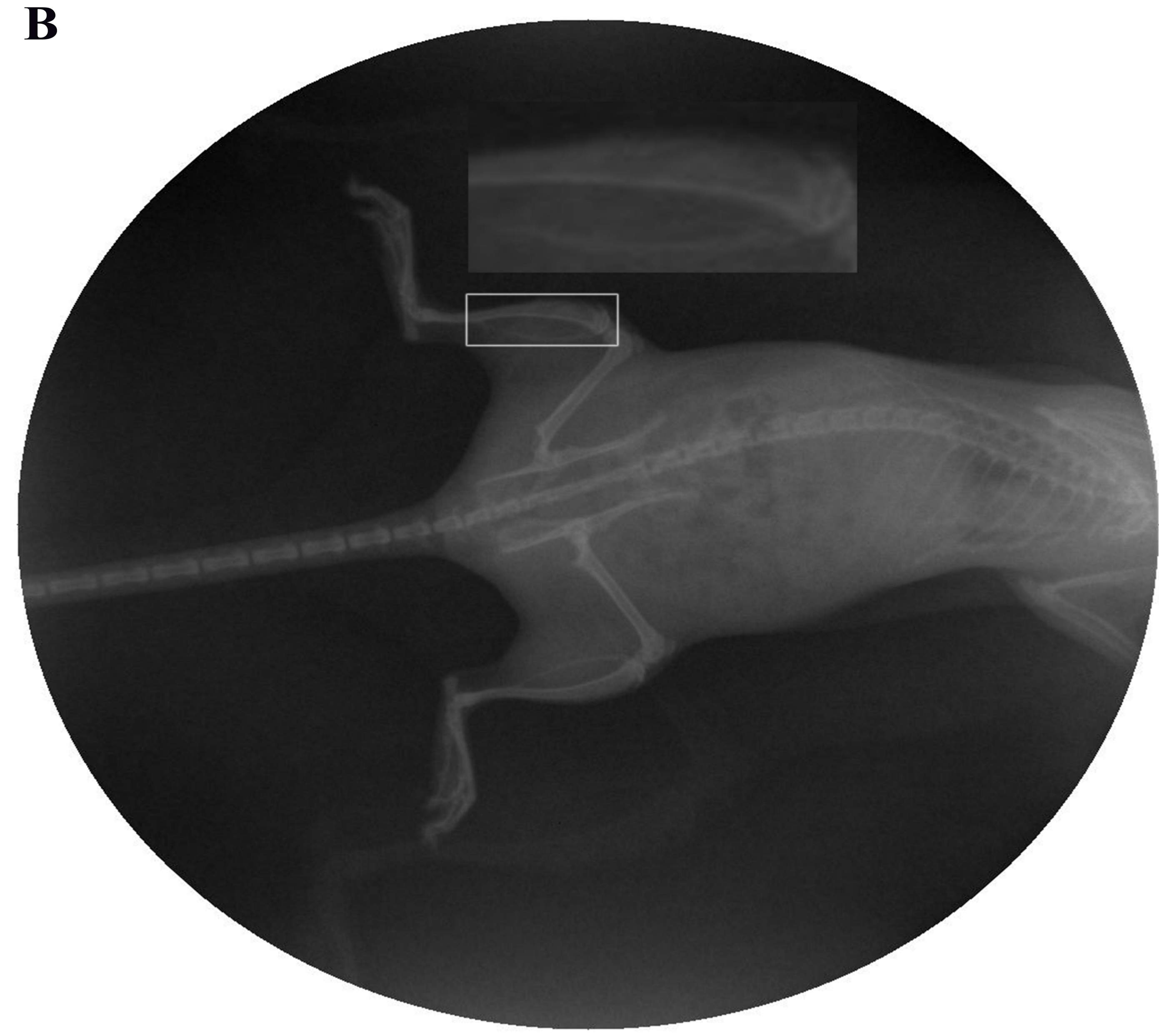 **BCP**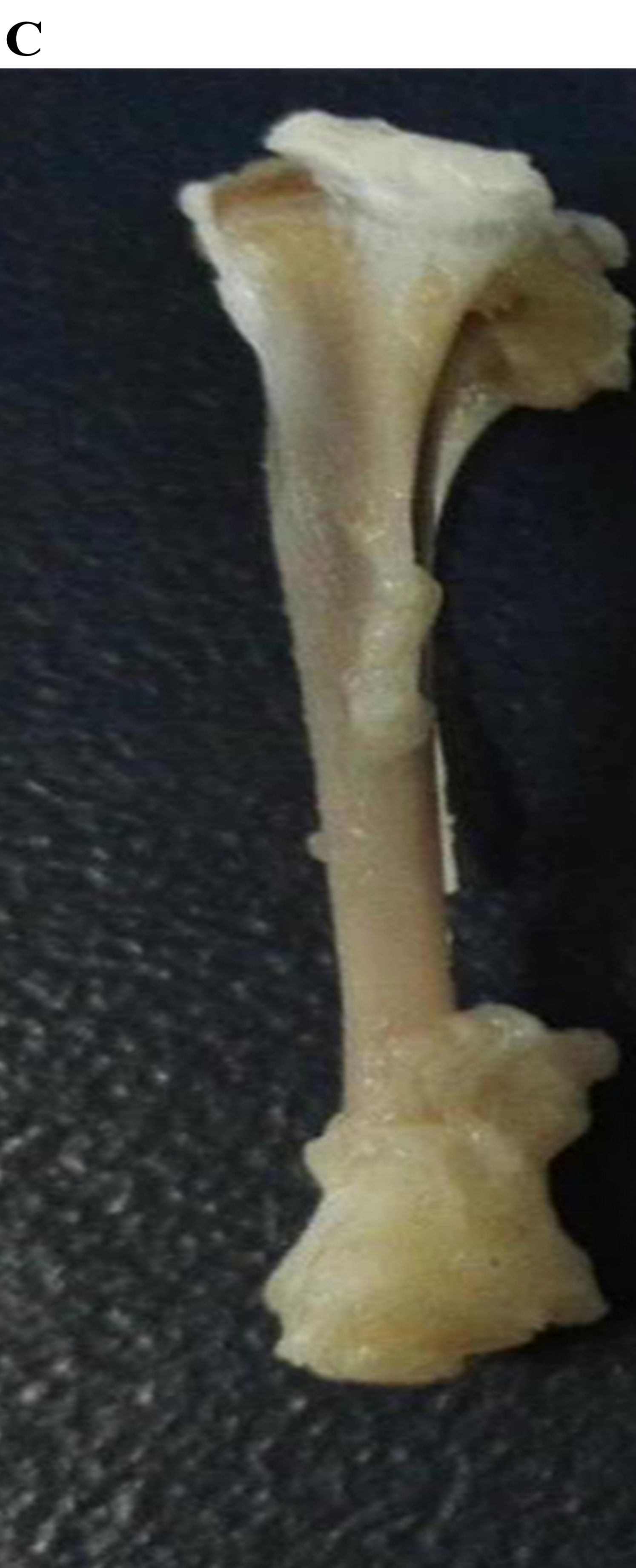 **Sham**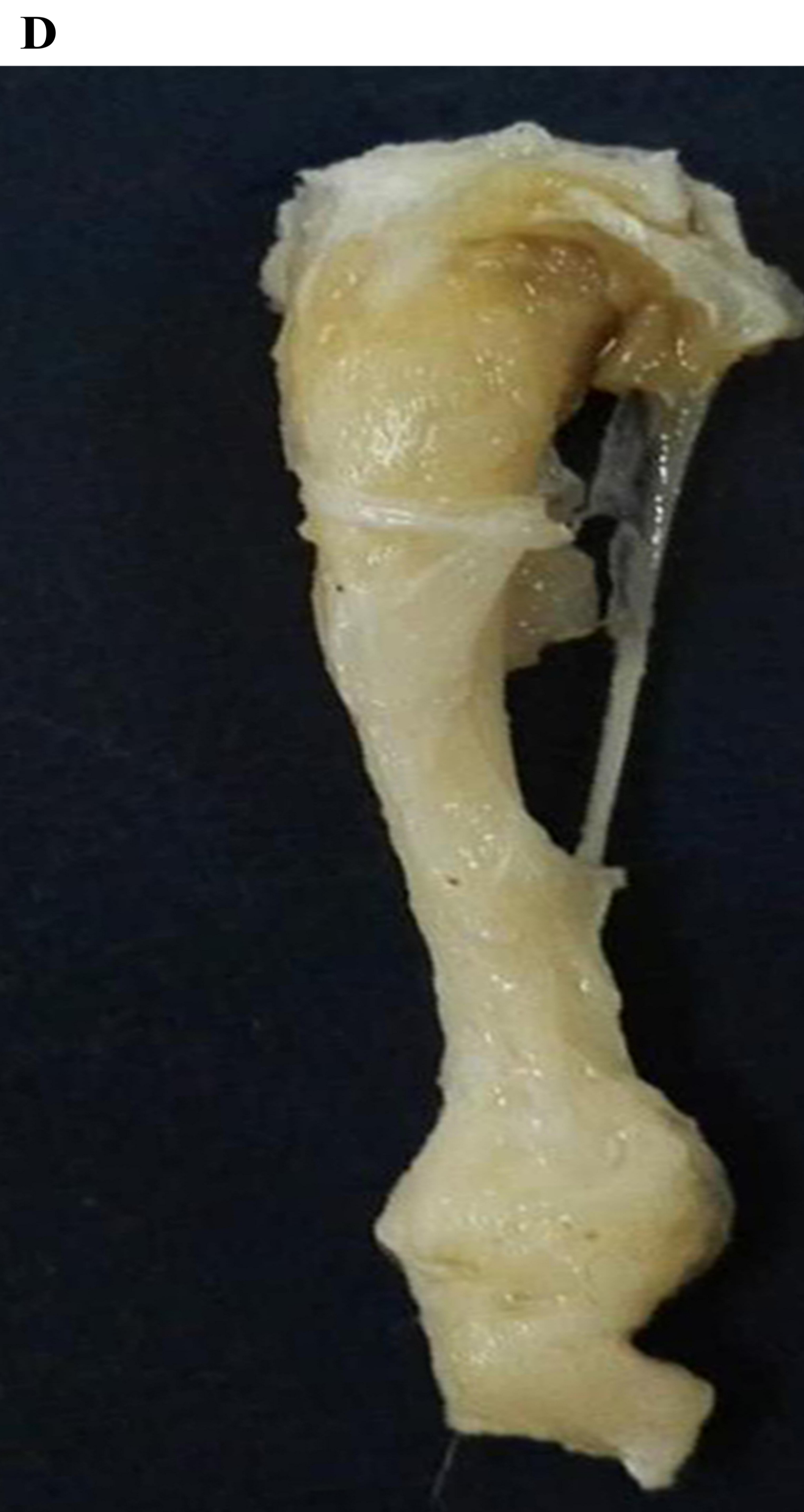 **BCP**

Supplementary Fig.1 X-ray and morphological observation of left tibia in rats.

Note: X-ray showed bone destruction in the upper 1/3 segment of the left proximal tibia in rats with bone cancer pain (supplementary Fig.1B). After dissection, the upper third of the left tibia of the rats with bone cancer pain was obviously swollen. (supplementary Fig.1D).