Wegener Granulomatosis: CT and MR Findings

James M. Provenzale and Nancy B. Allen

PURPOSE: To demonstrate the spectrum of CT and MR imaging findings in patients with Wegener granulomatosis and to determine how often these findings could be attributed to either direct extension from paranasal or orbital disease sites, remote granulomas, or central nervous system (CNS) vasculitis. **METHODS:** We retrospectively reviewed the CT or MR studies of 15 patients with Wegener granulomatosis. **RESULTS:** Abnormal findings were seen in 7 patients (5 examined with MR imaging, 2 with CT). Findings included dural thickening and contrast enhancement (3 patients), infarcts (2 patients), regions of hyperintense signal on T2-weighted MR images (2 patients), and abnormal MR signal in the brain stem (2 patients). Three patients with imaging findings of dural enhancement and thickening were thought to have remote granulomatous lesions involving the dura. No patients had extension from sites external to the CNS or clinical findings suggestive of CNS vasculitis. **CONCLUSION:** The spectrum of CT and MR findings in Wegener granulomatosis includes dural thickening and enhancement, cerebral infarction, and MR signal abnormalities in the brain stem and white matter. Presumed remote granulomatous lesions were the most common causes of CNS findings in this study. Complications related to non-CNS disease (eg, hypertension, endocarditis) also appear to have played a role in some patients.

Index terms: Granuloma; Vasculitis

AJNR Am J Neuroradiol 17:785-792, April 1996

Wegener granulomatosis is a rare systemic granulomatous vasculitis that commonly (22% to 54% of cases) involves the nervous system, usually in the form of peripheral or cranial neuropathy (1-4). Involvement of the brain and meninges is reported in only 2% to 8% of patients (1, 4, 5). The most frequent clinical manifestations of brain involvement are cerebral infarction (approximately 4% of patients) and seizures (3, 4). Three major mechanisms have been proposed for nervous system involvement: granulomatous invasion by contiguous extension from sites external to the central nervous system (CNS) (eg, extension of nasal, paranasal, or orbital granulomata into the meninges or brain); CNS granulomatous vasculitis; and remote granulomatous lesions (eg, granulomata within brain parenchyma or dura) (3). Because Wegener granulomatosis is rare and brain involvement is present in only a small percentage of patients, series reporting neuroradiologic findings in this disease are few (6). We reviewed the computed tomography (CT) and magnetic resonance (MR) findings in a series of patients with Wegener granulomatosis to document the spectrum of imaging findings and to determine how often these findings could be caused by local extension from sites external to the CNS or by CNS vasculitis or remote granulomatous lesions.

Materials and Methods

Review of a database of 100 patients with Wegener granulomatosis seen at our institution revealed 15 patients who had had neuroradiologic examinations. Of these, we identified 7 patients whose neuroradiologic examinations produced abnormal findings. In addition, we reviewed the CT and MR examinations of 12 patients with orbital, paranasal, or nasal Wegener granulomatosis involvement for possible intracranial extension. No intracranial disease was found in any of these patients. All patients with intracranial disease met clinical and American College of

AJNR 17:785–792, Apr 1996 0195-6108/96/1704–0785 © American Society of Neuroradiology

Received May 13, 1995; accepted after revision October 24.

Presented at the 33rd Annual Meeting of the American Society of Neuroradiology, Chicago, April 1995.

From the Departments of Radiology (J.M.P.) and Medicine (N.B.A.), Duke University Medical Center, Durham, NC.

Address reprint requests to James M. Provenzale, MD, Department of Radiology, Box 3808, Duke University Medical Center, Durham, NC 27710.

Rheumatology criteria for diagnosis of Wegener granulomatosis (7), which includes the presence of vasculitis on skin, lung, or orbital tissue on biopsy specimens (5 patients); necrotizing granulomata in the nasal cavity, paranasal sinuses, orbits, kidneys, or lungs (6 patients); glomerulonephritis or renal failure (5 patients); airway or pulmonary disease (6 patients); and the presence of circulating antineutrophil cytoplasmic autoantibodies (c-ANCA) (3 patients). The systemic and neurologic features are summarized in Table 1. Neurologic features included stroke or transient ischemic attacks (4 patients), headaches (2 patients), optic neuropathy (2 patients), tinnitus or hearing loss (2 patients), diplopia (1 patient), seizures (1 patient), and encephalopathy (1 patient). Two patients died of causes related to Wegener granulomatosis (patients 5 and 7).

In five patients, MR imaging was performed with a 1.5-T system. T1-weighted images were obtained before and after administration of contrast material in all five patients with imaging parameters of 500/10–14/1 (repetition time/echo time/excitations). T2-weighted images were obtained by using parameters of 2000–2500/40, 80/0.75–2. Two patients were examined with CT only (1 after administration of contrast material).

Results

In six patients, the diagnosis of Wegener granulomatosis was established or thought probable before their imaging examinations. In one case (patient 4), who had a history of chronic renal failure and hypertension, a pontine stroke occurred 1 year before onset of typical non-CNS manifestations of Wegener granulomatosis.

The neuroradiologic findings are reported in Table 1. Three patients were found to have diffuse dural thickening and abnormal contrast enhancement (Figs 1-3). Following the definition used by other authors (8, 9), we defined dural contrast enhancement as curvilinear sheetlike or plaquelike enhancement over the cerebral convexities, along the falx cerebri or the tentorium cerebelli and not following the convolutions of the gyri, as in leptomeningeal enhancement. Abnormal hyperintense signal of the brain stem on T2-weighted MR images was seen in two patients. One patient with abnormal MR signal of the brain stem (patient 6) had a history of third and sixth nerve pareses, which were most likely due to multiple cranial neuropathies. The region of abnormal signal seen at MR imaging involved most of the pons and was more widespread than would be expected from the clinical symptoms alone (Fig 4).

One patient had sudden onset of unrespon-

siveness due to bilateral acute middle cerebral artery infarctions as seen on CT scans. Because of the severe neurologic disability resulting from the infarcts, cerebral angiography was not performed. This patient died 3 days later and at autopsy was found to have marantic endocarditis. Histologic examination of the brain demonstrated the bilateral infarctions and patent cerebral arteries. The infarctions were presumed to be caused by a cardiogenic embolism with subsequent fragmentation of emboli accounting for the patency of the arteries.

In one patient with seizures (patient 5), multiple bilateral regions of hyperintense signal consistent with infarctions were seen within the cerebral cortex and subjacent white matter. This patient did not have clinical evidence of active Wegener granulomatosis at other sites. Therefore, CNS vasculitis was thought to be unlikely as the cause of the MR imaging abnormalities, and cerebral angiography was not performed. Immunosuppressive therapy, previously used in this patient, was not restarted and the seizures responded to anticonvulsants alone.

One patient (patient 4) had multiple confluent regions of hyperintense white matter signal on T2-weighted images and a small pontine infarct, which were consistent with the patient's long-standing history of poorly controlled hypertension. Two other patients (patients 5 and 6) also suffered from hypertension, which was well controlled.

Discussion

The triad of necrotizing granulomatous lesions of the upper or lower respiratory tracts, a generalized necrotizing vasculitis of both arteries and veins, and glomerulonephritis, now referred to as Wegener granulomatosis, was recognized as a distinct clinical entity in 1936 (10). In addition to the paranasal sinuses, lungs, and kidneys, the disease commonly affects the eyes, skin, joints, muscles, nervous system, and cardiac system (Table 2). A definitive diagnosis is obtained by establishing the presence of a necrotizing granulomatous vasculitis (usually by lung, upper airway, or skin biopsy), often in association with glomerulonephritis on renal biopsy specimens. Autoantibodies directed against intracytoplasmic antigens (specifically, proteinases) of neutrophils and monocytes (ANCA) are a recent advance in the diagnosis of Wegener granulomatosis (11). c-ANCA have

TABLE 1: Clinical, pathologic, and radiologic findings in patients with Wegener granulomatosis who had brain imaging

Neuroradiologic Findings	Infarct	:	:	:	:	+	:	+
	Brain Stem	÷	:	:	+	:	(f)+	÷
	White Matter	:	:	:	+	+	:	÷
	Dural Enhance- ment	+	+	+	:	:	:	:
	C-ANCA Dural Enhanco ment	1:60	:	:	1:320	:	1:320	÷
Clinical Involvement (Age, y, at Onset)	Area of Involvement on Biopsy Specimens	Kidney (a), Nasopharynx (b)	Skin (c), Nasal (d)	Lung (d), Nasal (e)	Skin (c), Lung (c)	Breast (d), Lung (d)	Orbit (e), Kidney (a)	Kidney (a), Lung (d)
	Neurologic	Headache (40), Diplopia (36), Optic neuritis (40)	Headache (37), Transient ischemic attacks (43)	Headache (35), Third nerve paresis (25)	Right hemiparesis (55)	Seizures (44)	Horner syndrome (45), Sixth nerve paresis (47)	Bilateral strokes (63)
	Renal	Glomerulo nephritis Headache (40), (25) Diplopia (36) neuritis (40)	:	:	End-stage renal disease (57)	End-stage renal disease (40)	Renal failure (45)	Renal failure (62)
	Airway/ Lung	Pulmonary infiltrates (26)	Subglottic tracheal stenosis (35)	Pulmonary nodules (35)	Pulmonary infiltrates (56)	Pulmonary nodules (41)	:	Pulmonary nodules (62)
	Orbital/Nasal/ Sinus	Epistaxis (25), Sinusitis (27)	Nasal ulcers (35)	Sinusitis (24), Epistaxis (27)	Sinusitis (56)	Sinusitis (41)	Orbital granuloma (49)	Sinusitis (63)
	Age, y/ Sex	41/M	43/F	35/M	55/F	44/F	26/M	63/M
Patient		1	2	8	4	Ŋ	9	7

Note.—a indicates necrotizing glomerulonephritis; b, fibrinous necrosis; c, vasculitis; d, granulomatous changes; e, granulomatous vasculitis; f, infarct; and c-ANCA = circulating antineutrophil cytoplasmic autoantibodies (normal <1:40).

Fig 1. Patient 3: 35-year-old man with recent onset of headaches.

A, Contrast-enhanced axial CT scan at the level of the tentorium shows dural thickening and contrast enhancement (*arrows*).

B, Axial CT scan at a more cephalad level shows dural thickening and contrast enhancement in the posterior portion of the falx cerebri (*arrow*).

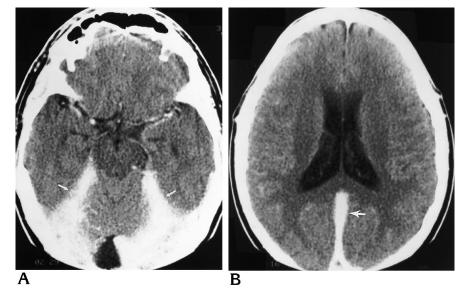

Fig 2. Patient 1: 41-year-old man with severe daily headaches for 1 year. Contrast-enhanced T1-weighted coronal MR image (500/11/1) shows dural enhancement. The headaches significantly improved within 1 day of starting high-dose oral corticosteroid therapy.

Fig 3. Patient 2: 43-year-old woman with several years of headaches, sometimes migrainous. Contrast-enhanced T1-weighted axial MR image (510/11/1) shows widespread dural enhancement (*arrows*).

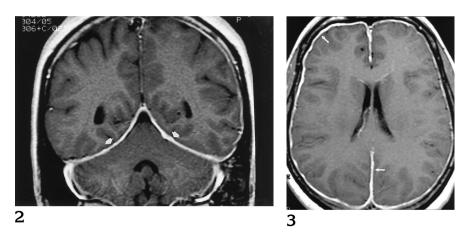

been shown to have a high sensitivity and specificity for Wegener granulomatosis (12). The c-ANCA titers can also be useful as markers of disease activity in some patients with Wegener granulomatosis because titers have been reported to decrease during disease remission (12). CNS disease associated with Wegener granulomatosis, however, has been reported in the presence of a negative c-ANCA titer (13). Furthermore, moderately elevated c-ANCA titers have also been shown in association with polyarteritis nodosa, Takayasu disease, Churg-Strauss syndrome, and, on occasion, systemic lupus erythematosus (14). These entities can usually be distinguished from Wegener granulomatosis on the basis of clinical and serologic findinas.

Like patients with Wegener granulomatosis, patients with polyarteritis nodosa also have a

high prevalence of renal, joint, and skin involvement but are more likely than patients with Wegener granulomatosis to have cardiac involvement and elevated IgG levels and cryoimmunoglobulins. Takayasu disease is a panarteritis that typically involves the origin of large arteries and generally affects patients at a younger age (adolescence and early adulthood) than does Wegener granulomatosis. Paranasal sinus, nasal, and pulmonary diseases, which are common in patients with Wegener granulomatosis, are typically absent in patients with Takayasu disease. Patients with Churg-Strauss syndrome have a high prevalence of severe asthma and peripheral eosinophilia. Patients with systemic lupus erythematosus frequently have characteristic clinical features of a raised erythematous rash, alopecia, photosensitivity, and serositis and, unlike patients with Wegener

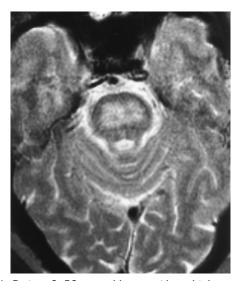

Fig 4. Patient 6: 56-year-old man with multiple cranial neuropathies of 11 years' duration. T2-weighted axial MR image (2500/80/2) shows hyperintense signal throughout much of the pons, although no signs or symptoms specifically localized to the pons were found on neurologic examination. On contrastenhanced T1-weighted images (not shown), no abnormal cranial nerve enhancement was seen.

granulomatosis, have depressed complement levels, elevated fluorescent antinuclear antibody titers, and antibodies to double-stranded DNA.

Neurologic involvement in Wegener granulomatosis primarily involves the peripheral nervous system, usually in the form of multiple peripheral neuropathies (mononeuritis multiplex) (1, 4). Cranial neuropathy is the most common CNS manifestation (1). Both the peripheral and cranial neuropathies are thought to be the result of a small-vessel vasculitis (1). Although one early article on the neurologic complications of any type in patients with Wegener granulomatosis reported a prevalence of 50%, subsequent articles have reported rates between 22% and 33% (1, 2, 4). The lower figures in more recent series are thought to reflect earlier treatment with immunosuppressive therapy. Involvement of the brain and meninges is uncommon. In one series of 85 patients with Wegener granulomatosis who were followed up prospectively for 21 years, CNS manifestations developed in 10, but symptoms and signs were related to cranial neuropathy in most of these cases. None of these patients had ischemic symptoms, infarcts, or symptoms clearly related to intracranial masses or dural granulomatous disease (1). In another series of 324 patients, clinical findings directly related to brain

involvement were seen in 12, all of whom had cerebrovascular events (4). CNS involvement is rarely the initial disease manifestation (5, 14, 15). Our patients had neurologic findings that were of sufficient severity to warrant evaluation by cross-sectional imaging studies. None of our patients had peripheral nervous system disease alone, cranial neuropathy that was not thought to be related to a brain abnormality, or CNS symptoms or signs that were not of sufficient severity to warrant an imaging study. Therefore, our series may well underestimate the frequency of CNS involvement in patients with Wegener granulomatosis. However, our prevalence rate of 7%, based on imaging studies alone, is not very different (and is slightly higher) than the 4% prevalence reported in one large series of patients with this disease (4).

The CT and MR findings in three of our patients, all with dural involvement, could be explained by one of the three major mechanisms that were proposed by Drachman (3) to account for CNS disease in patients with Wegener granulomatosis. Although histologic proof is lacking, it is most likely that the dural thicken-

TABLE 2: Spectrum of reported manifestations of Wegener granulomatosis affecting the CNS, head, and orbits (reference no.)

```
Head and orbits
  Nasal fossa and paranasal sinuses
    Nasal "saddle" deformity (1, 3, 5)
    Nasal septal erosion (2, 5)
    Granulomas (2)
  Mastoid air cells (mastoiditis) (5)
  Orbit
    Granulomas (1, 5)
    Conjunctivitis (1, 5)
    Scleritis/episcleritis (1, 5)
    Uveitis (1, 5)
    Nasolacrimal duct obstruction (1)
CNS
  Dura
    Granulomatous thickening (13, 15, 16)
    Vasculitis (4, 24-27)
    Arterial occlusion (3, 28)
  Brain parenchyma and cranial nerves
    Granulomas (arising intracranially or by extension from
      extracranial sites) (3, 13, 16, 30, 31)
    Infarctions (1, 4)
    Cerebritis (4)
    Intracranial hemorrhage (3, 26)
    Cranial neuropathy (1, 4)
    Myelopathy caused by dural thickening (15)
  Infections (including opportunistic infections related to
      immunosuppressive therapy) (5)
```

ing and contrast enhancement in our patients 1 through 3 are due to granulomatous involvement of the dura. None of our patients had active paranasal sinus or orbital disease at the time of CNS signs and symptoms, and contiguous extension is unlikely to be the cause of their imaging findings. Unfortunately, causes of the MR imaging abnormalities in patients 4 through 6 are not known with certainty. All three patients had end-stage renal disease and hypertension. It is possible that some or all of their MR findings may be related to hypertension, although this is less likely in patients 5 and 6, in whom hypertension was well controlled at the time of CNS signs and symptoms. The CNS findings in patient 7, who had marantic endocarditis and probable cardiogenic embolism, are also most likely the result of a complication from non-CNS disease. In addition to the three major means of production of CNS disease outlined by Drachman, therefore, CNS complications of non-CNS disease would appear to form a fourth category of CNS disease production (3). As survival is prolonged by more effective therapy, this fourth category may assume increasing importance.

Diffuse dural thickening and contrast enhancement has previously been reported in connection with Wegener granulomatosis (13, 15, 16). Results of dural biopsy in previous cases have shown necrotizing granulomata, multinucleated giant cells, and lymphocytic infiltration (13, 15, 16). Our cases of dural thickening differed from previously reported cases in two ways. First, abnormal imaging findings in our patients were confined to the dura, whereas in two previously reported cases, large focal regions of brain parenchyma adjacent to sites of dural thickening exhibited abnormal MR signal (13, 16). Second, in our patients, diffuse, symmetric thickening of the entire dura was seen, whereas in previous reports focal, nodular, and plaquelike thickening was seen (13, 15, 16), which had mass effect on brain in one instance (16). As in our cases, previous reports noted that dural thickening and enhancement were present with little or no radiologic evidence of pial involvement (even though thickening and fibrosis of the pia-arachnoid were seen on biopsy specimens in one report) (16). Dural granulomatous disease related to Wegener granulomatosis can respond in a dramatic fashion to immunosuppressive therapy, manifested by rapid symptomatic improvement, as seen in

one of our patients, and a decrease in dural contrast enhancement, seen in a previously reported case (13).

Dural thickening caused by Wegener granulomatosis needs to be distinguished from other diseases that cause this finding. The differential diagnosis of dural thickening includes neurosarcoidosis, primary or secondary dural tumors, infectious meningitis, hypertrophic cranial pachymeningitis, neurosyphilis, and, in rare instances, intracranial fibromas. The dural disease pattern in Wegener granulomatosis differs from that typically seen in neurosarcoidosis, in which a pial abnormality (with contrast enhancement typically extending along the contour of the brain and within brain sulci) predominates (8). However, extraaxial granulomatous masses can be seen in neurosarcoidosis that may be similar in appearance to the regions of dural involvement in Wegener granulomatosis (17). Plaquelike or diffuse type dural enhancement and thickening can also be produced by primary tumors (eq. en plaque meningioma and, rarely, dural lymphoma) and metastatic tumor (9, 18, 19). In most cases, the distinction between Wegener granulomatosis and these tumors can be made on the basis of associated clinical or radiologic findings, for example, typical non-CNS manifestations (present with Wegener granulomatosis but not with meningioma) and the presence of a primary neoplasm and elevated CSF protein, decreased CSF glucose levels, and tumor cells (in the case of metastatic disease). In cases in which the non-CNS features of Wegener granulomatosis are absent or subtle, however, the distinction between tumor and Wegener granulomatosis can be made only by doing a biopsy.

The MR appearance of dural Wegener granulomatosis can also be simulated by infectious meningitis (including tuberculosis), in which only dural enhancement is present (20), although in our two cases of dural Wegener granulomatosis the thickness of the dural enhancement exceeded that which would be expected in most infections. The appearance of Wegener granulomatosis can also be mimicked by hypertrophic cranial pachymeningitis, a rare disorder characterized by thickening and fibrosis of the dura mater associated with infiltrates of chronic inflammatory cells (21). The dural thickening seen in hypertrophic cranial pachymeningitis, like that of Wegener granulomatosis, can be smooth or nodular, show dense contrast enhancement, and appear hypointense on T2-weighted images. The distinction between the two entities can be made on clinical grounds, as well as on the basis of associated findings (eg, paranasal sinus opacification or other non-CNS disease manifestations, brain infarction, or other parenchymal lesions) in Wegener granulomatosis. Diffuse or focal dural thickening can also be seen in some cases of neurosyphilis. Late syphilis can produce diffuse dural thickening similar to that seen in some of our patients with Wegener granulomatosis (22) and, rarely, intracranial gummas can produce focal masses that may appear to arise from the dura (23). The diagnosis can often (but not always) be reached by positive serologic VDRL or fluorescent treponema antibody test results and by positive CSF findings, response to penicillin, and, on occasion, dural biopsy findings (22).

Stroke directly attributable to Wegener granulomatosis is uncommon (1, 4). When stroke does occur in patients with Wegener granulomatosis it may be related to primary manifestations of the disease (eg, vasculitis or arterial occlusion due to granulomatous masses), secondary effects (eg, the marantic endocarditis seen in patient 7), or causes unrelated to Wegener granulomatosis. In one series of 12 patients with Wegener granulomatosis who had cerebrovascular accidents, 5 had clinical features (seizures or encephalopathy) suggestive of vasculitis (4). However, despite the widespread necrotizing vasculitis involving the peripheral and cranial nerves (4), cerebral vasculitis in Wegener granulomatosis is uncommon (1, 3–5). In addition to infarction, cerebral vasculitis related to Wegener granulomatosis has been reported to result in intraparenchymal or subarachnoid hemorrhage (3, 4, 24–27). As in other vasculitides, findings at cerebral angiography can be negative in suspected cases of cerebral vasculitis related to Wegener granulomatosis, possibly because of preferential involvement of small vessels (28). Clinical features strongly suggestive of cerebral vasculitis, however, were not seen in any of our patients. Although 3 patients had either cerebral or brain stem infarcts, angiography was not performed because the infarct could be explained on the basis of poorly controlled hypertension (patient 4), cardiogenic embolism (patient 7), or because the Wegener granulomatosis was relatively inactive and a vasculitis was thought unlikely. This suggests that other causes of infarction might be operative. In rare instances, cerebral infarction in Wegener granulomatosis can result from arterial occlusion caused by granulomatous masses extending from nasal or paranasal disease sites into the base of the skull (25, 29). Brain stem infarction, seen in one of our patients, has rarely been reported in connection with Wegener granulomatosis (28).

791

We did not encounter any CT or MR findings that were clearly caused by remote granulomatous lesions within brain parenchyma (as opposed to remote lesions within dura). Remote granulomatous lesions arising within brain parenchyma are reported to be the least common form of CNS involvement in Wegener granulomatosis (3). There are few actual reports of such lesions (3, 16, 30). These lesions can arise adjacent to sites of meningeal involvement or deep within brain tissue. On MR imaging, they can appear as homogeneously enhancing or ring-enhancing masses on T1-weighted images and as regions of hyperintense signal typically within white matter on T2-weighted images (16, 31).

Almost all of our patients had documented Wegener granulomatosis at the time of CT or MR imaging, and in many cases the neurologic symptoms could reasonably be attributed to the known disease. Because CNS symptoms and signs are rarely initial features of Wegener granulomatosis, it seems likely that neuroradiologic findings, when present, will generally be seen only after clinical features of a systemic disease process are already evident. However, as this series demonstrates, the specific mechanism of CNS disease (ie, remote granuloma formation, vasculitis, or causes not related to the CNS) will not always be apparent from cross-sectional imaging studies.

References

- Fauci AS, Haynes BF, Katz P, Wolff SM. Wegener's granulomatosis: prospective clinical and therapeutic experience with 85 patients for 21 years. Ann Intern Med 1983;98:76–85
- Anderson JM, Jamieson DG, Jefferson JM. Non-healing granuloma and the nervous system. Q J Med 1975;44:309–323
- Drachman DD. Neurological complications of Wegener's granulomatosis. Arch Neurol 1963;8:145–155
- Nishino H, Rubino FA, DeRemee RA, Swanson JW, Parisi JE. Neurological involvement in Wegener's granulomatosis: an analysis of 324 consecutive patients at the Mayo Clinic. *Ann Neurol* 1993;33:4–9
- Hoffman GS, Kerr GS, Leavitt RY, et al. Wegener granulomatosis: an analysis of 158 patients. Ann Intern Med 1992;116:488–498

 Asmus VR, Muhle C, Koltze H, et al. MRI features of Wegener's granuloma in the head. Fortschr Rontgenstr 1992;157:11–14

- Leavitt RY, Fauci AS, Bloch DA, et al. The American College of Rheumatology 1990 criteria for the classification of Wegener's granulomatosis. Arthritis Rheum 1990;33:1101–1107
- Sherman JL, Stern BJ. Sarcoidosis of the CNS: comparison of unenhanced and enhanced MR images. AJNR Am J Neuroradiol 1990;11:915–923
- Paakko E, Patronas NJ, Schellinger D. Meningeal Gd-DTPA enhancement in patients with malignancies. J Comput Assist Tomogr 1990;14:542–546
- 10. Wegener F. Über generalisierte, septische Gefaesserkrankungen. Verh Dtsch Ges Pathol 1936;29:202–210
- 11. Davies DJ, Moran JE, Niall JF, et al. Segmental necrotizing glomerulonephritis with antineutrophil antibody: possible arbovirus aetiology. *Br Med J* 1982;285:606
- Nolle B, Specks U, Ludemann J, Rohrbach MS, DeRemee RA, Gross WL. Anticytoplasmic autoantibodies: their immunodiagnostic value in Wegener's granulomatosis. *Ann Intern Med* 1989; 111:28–40
- Weinberger LM, Cohen ML, Remler BF, Naheedy MH, Leigh RJ. Intracranial Wegener's granulomatosis. *Neurology* 1993;43: 1831–1834
- Stumvoll M, Schnauder G, Overkamp D, Buettner UW, Grodd W, Eggstein M. Systemic vasculitis positive for circulating anti-neutrophil cytoplasmic antibodies and with predominantly neurologic presentation. Clin Invest 1993;71:613–615
- Nishino H, Rubino FA, Parisi JE. The spectrum of neurologic involvement in Wegener's granulomatosis. *Neurology* 1993;43: 1334–1337
- Tishler S, Williamson T, Mirra SS, Lichtman JB, Gismondi P, Kibble MB. Wegener's granulomatosis with meningeal involvement. AJNR Am J Neuroradiol 1993;14:1248–1252
- Hayes WS, Sherman JL, Stern BJ, Citrin CM, Pulaski PD. MR and CT evaluation of intracranial sarcoidosis. AJNR Am J Neuroradiol 1987;8:841–847
- Tyrrell RL II, Bundschuh CV, Modic MT. Dural carcinomatosis: MR demonstration. J Comput Assist Tomogr 1987;11:329–332

- Jazy FK, Shehata WM, Tew JM, Meyer RL, Boss HH. Primary intracranial lymphoma of the dura. Arch Neurol 1980;37:528– 529
- Phillips ME, Ryals TJ, Kambhu SA, Yuh WTC. Neoplastic vs inflammatory meningeal enhancement with Gd-DTPA. *J Comput Assist Tomogr* 1990;14:536–541
- Martin N, Masson C, Henin D, Mompoint D, Marsault C, Nahum H. Hypertrophic cranial pachymeningitis: assessment with CT and MR imaging. AJNR Am J Neuroradiol 1988;10:477–484
- 22. Moore AP, Rolfe EB, Jones EL. Pachymeningitis cranialis hypertrophica. *J Neurol Neurosurg Psychiatry* 1985;48:942–944
- Currie JN, Coppeto JR, Lessell S. Chronic syphilitic meningitis resulting in superior orbital fissure syndrome and posterior fossa gumma: a report of two cases followed for 20 years. *J Clin Neu*roophthalmol 1988;8:145–159
- Yamashita Y, Takahashi M, Bussaka H, Miyawaki M, Tosaka K. Cerebral vasculitis secondary to Wegener's granulomatosis: computed tomography and angiographic findings. *J Comput Tomogr* 1986;10:115–120
- Satoh J, Miyasaka N, Yamada T, et al. Extensive cerebral infarction due to involvement of both anterior cerebral arteries by Wegener's granulomatosis. Ann Rheum Dis 1988;47:606–611
- Lucas FV, Benjamin SP, Steinberg MC. Cerebral vasculitis in Wegener's granulomatosis. Cleve Clin J Med 1976;43:275–281
- 27. Payton CD, Jones JMB. Cortical blindness complicating Wegener's granulomatosis. *Br Med J* 1985;290:676
- Savitz JM, Young MA, Ratan RR. Basilar artery occlusion in a young patient with Wegener's granulomatosis. Stroke 1994;25: 214–216
- Goldberg AL, Tievsky AL, Jamshidi S. Wegener's granulomatosis invading the cavernous sinus: a CT demonstration. J Comput Assist Tomogr 1983;7:701–703
- Oimomi M, Suehiro I, Mizuno N, Baba S, Okada S, Kanazawa Y.
 Wegener's granulomatosis with intracerebral granuloma and mammary manifestation. Arch Intern Med 1980;140:853–854
- 31. Miller KS, Miller JM. Wegener's granulomatosis presenting as a primary seizure disorder with brain lesions demonstrated by magnetic resonance imaging. *Chest* 1993;103:316–318