(A)

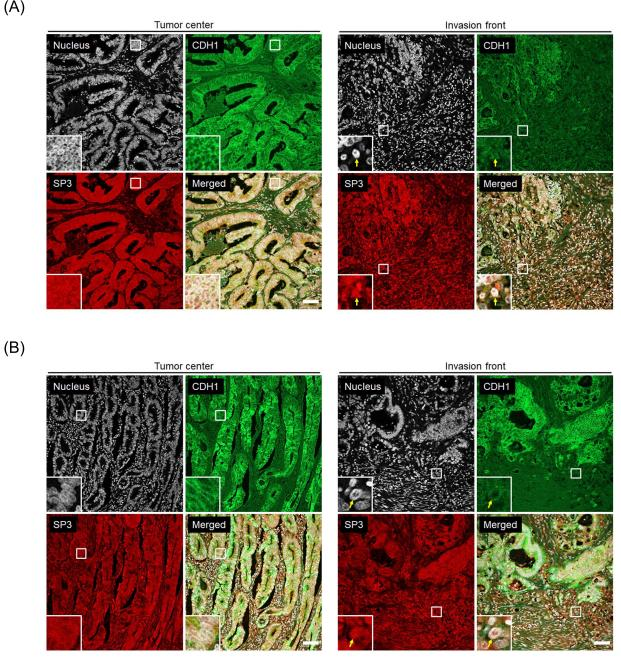

Figure S6

Immunohistochemical analysis of SP3 in clinical CRC samples. A and B, Immunostaining of SP3 (green) and CDH1 (red) in paraffin-embedded sections of primary colon cancer from the same cases as shown in Figure S5. Bars, 20 µm.