**Cr****Olfactory bulb**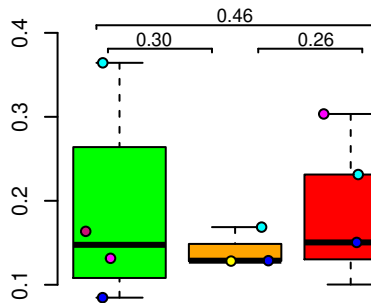 **Anterior frontal cortex**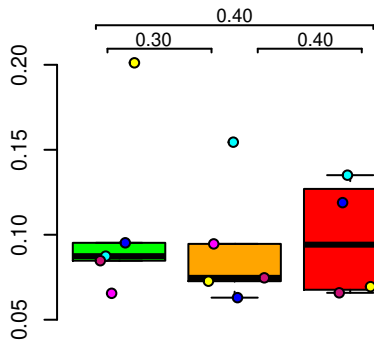 **Motor-somatosensory cortex**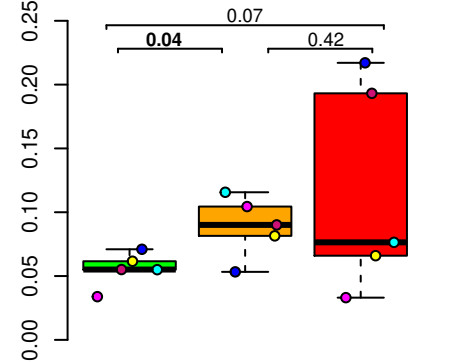 **Striatum**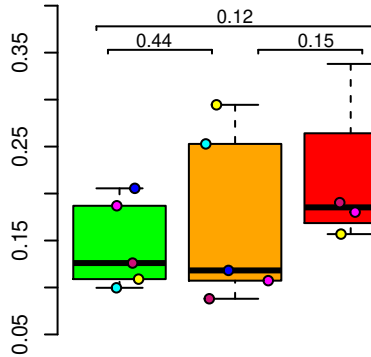 **Ventral midbrain**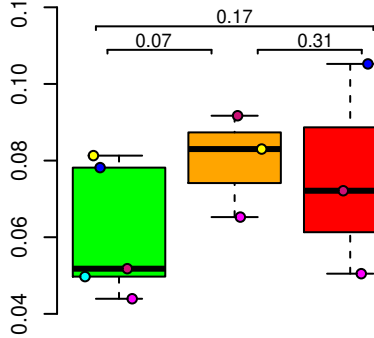 **Cerebellum**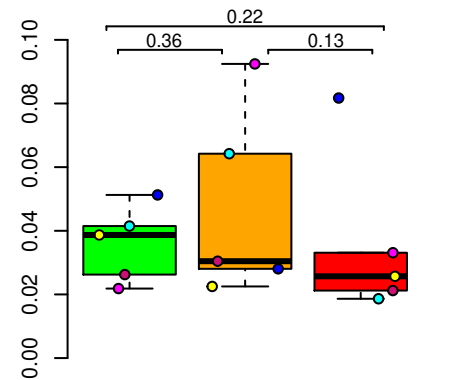 **Brainstem**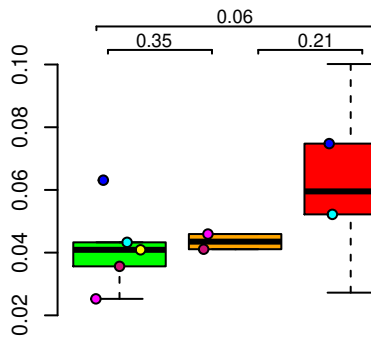 **Spinal cord**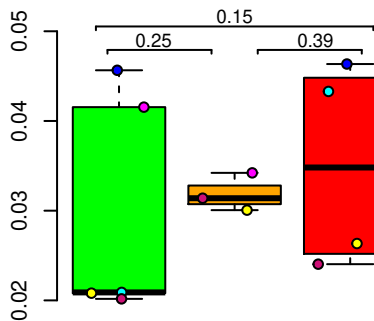 **Remaining brain tissue**