

Figure S1. Donor chest radiograph.

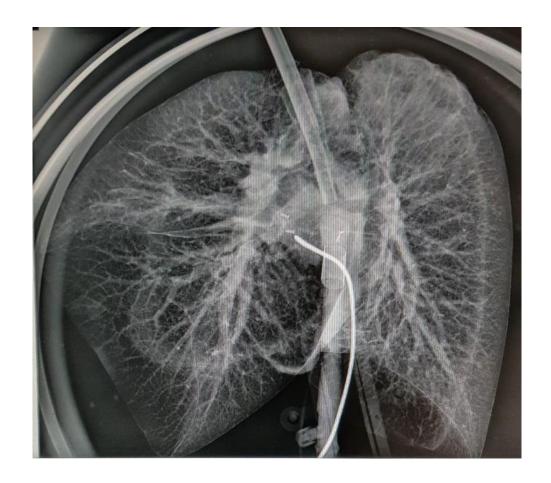

Figure S2. Lungs radiograph at the end of EVLP.

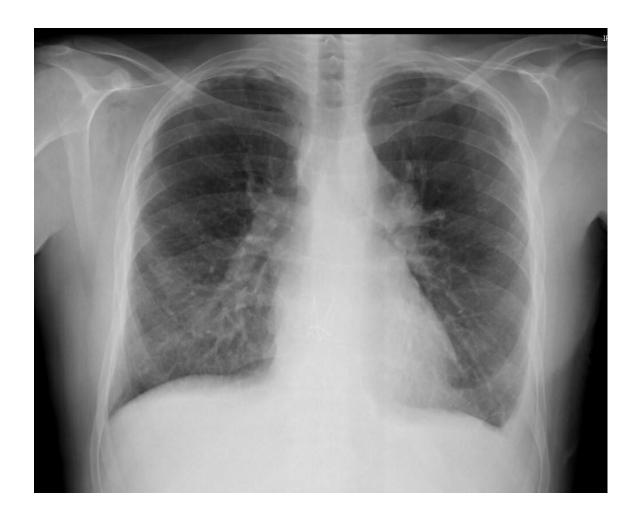

Figure S3. Recipient chest radiograph at one year after transplantation