

Case Report: Massive Cerebral Microbleeds in Cerebral Autosomal Recessive Arteriopathy With Subcortical Infarcts and Leukoencephalopathy

Lan Wen^{1,2†}, Jichao Yuan^{2†}, Shuang Li³, Jieyi Zhao¹, Congjun Li¹, Jiafei Li¹, Yuanyuan Han¹, Chaohua Wang^{1*}, and Guangjian Li^{2*}

¹Department of Neurosurgery, West China Hospital, Sichuan University, Chengdu, China.

²Department of Neurology, Southwest Hospital, Third Military Medical University (Army Medical University), Chongqing, China.

³Department of Neurology, The Affiliated Hospital of Southwest Medical University, Luzhou, China.

† These authors have contributed equally to this work and share first authorship

*** Correspondence:**

Guangjian Li

lgjian991139@163.com

Chaohua Wang

neuro_chaohua_wang@163.com

Figure 1S: Gene sequencing. Targeted panel-sequencing revealed a novel homozygous missense mutation (c.508A > C, p.N170H) in HTRA1 of the patient, and her father had a heterozygous mutation at this site.

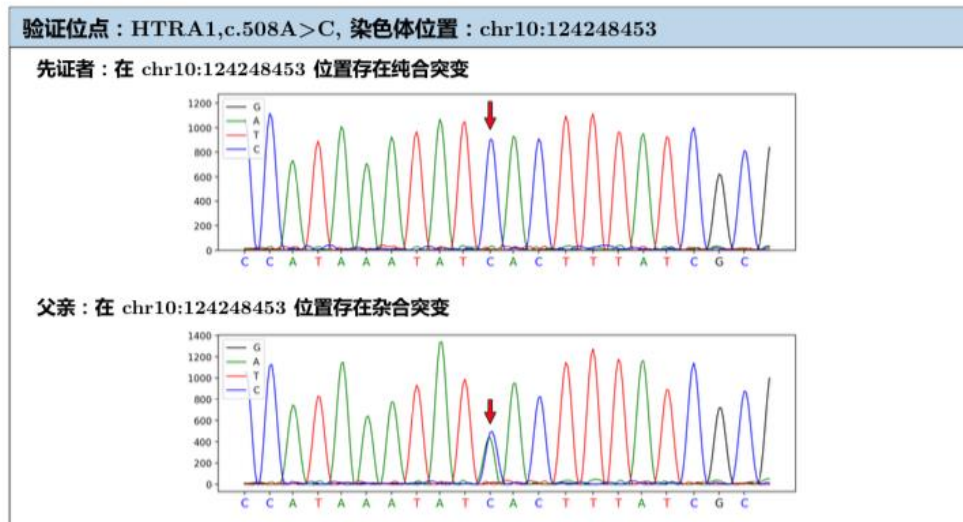

Figure 2S: This figure showed female pattern hair loss of the patient.

