









Ε

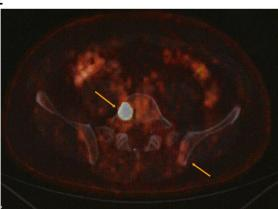

SUPPLEMENTARY FIGURE 3 The results of 18F-FDG PET/CT for metastatic localizations of paragangliomas. (A–C) Multiple high uptake liver (A, B) and lung nodule (C). (D, E) High uptake localizations with osteolytic bone destruction of right parietal skull bone (D), vertebral body and ilium (E).